a



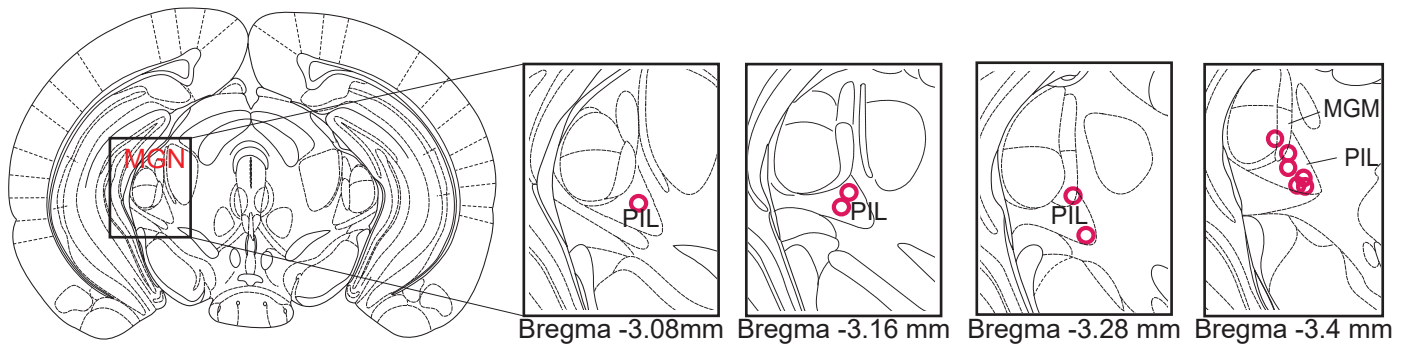

b



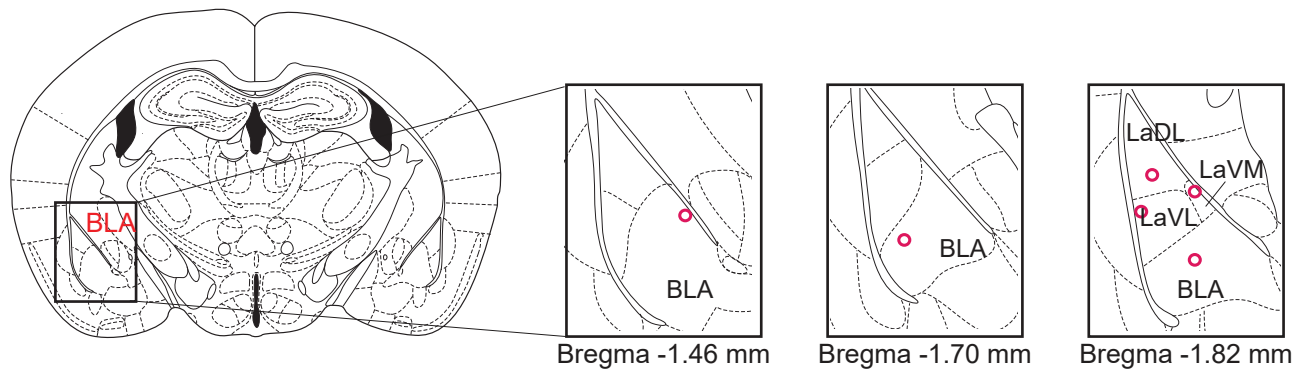

MGM	medial division of the medial geniculate nucleus
PIL	posterior interlaminar nucleus
BLA	basolateral amygdala
LaDL	lateral amygdala medial subdivision
LaVM	lateral amygdala, ventromedial subdivision
LaVL	lateral amygdala ventrolateral subdivision

