

Clinical potential of [¹⁸F]FET PET in patients with circumscribed astrocytic glioma

European Journal of Nuclear Medicine and Molecular Imaging

Jan-Michael Werner^{1,2,3}, Maximilian J. Mair^{1,2,4}, Michael M. Wollring³,
Enio Barci⁴, Isabelle Stetter³, Hannah C. Puhr^{1,2}, Caroline Tscherpel^{5,6},
Gabriele Stoffels⁶, Johannes A. Hainfellner⁷, Anna S. Berghoff^{1,2},
Vincent Sunder-Plassmann^{1,2}, Georg Widhalm⁸, Franziska Eckert⁹,
Gregor Kasprian^{10,11}, Thomas S. Nakuz^{10,12}, Alexander Beck¹³,
Patrick N. Harter^{13,14,15}, Louisa von Baumgarten^{14,15,16,17}, Niklas Thon^{17,18},
Stephan Schönecker¹⁹, Robert Forbrig²⁰, Felix M. Mottaghy^{21,22,23},
Philipp Lohmann^{6,21}, Gereon R. Fink^{3,6}, Karl-Josef Langen^{6,21,23},
Norbert Galldiks^{3,6,23}, Nathalie L. Albert^{4,15}, and Matthias Preusser^{1,2}

¹Division of Oncology, ²Christian Doppler Laboratory for Personalized Immunotherapy, Department of Medicine I, Medical University of Vienna, Vienna, Austria; ³Dept. of Neurology, Faculty of Medicine and University Hospital Cologne, University of Cologne, Cologne, Germany; ⁴Dept. of Nuclear Medicine, LMU University Hospital, LMU Munich, Munich, Germany; ⁵Dept. of Neurology, University Hospital Frankfurt, Goethe University, Frankfurt am Main, Germany; ⁶Inst. of Neuroscience and Medicine (INM-3, INM-4), Research Center Juelich, Juelich, Germany; ⁷Division of Neuropathology and Neurochemistry, Department of Neurology, Medical University of Vienna, Vienna, Austria; ⁸Dept. of Neurosurgery, Medical University of Vienna, Vienna, Austria; ⁹Dept. of Radiation Oncology, Comprehensive Cancer Center Vienna, Medical University of Vienna, Vienna, Austria; ¹⁰Dept. of Biomedical Imaging and Image-guided Therapy, Medical University of Vienna, Vienna, Austria; Divisions of ¹¹Neuroradiology and Musculoskeletal Radiology, ¹²Nuclear Medicine, Medical University of Vienna, Vienna, Austria; ¹³Center for Neuropathology and Prion Research, LMU University Hospital, LMU Munich, Munich, Germany; ¹⁴German Cancer Consortium (DKTK), University Hospital, Partnersite LMU Munich, Munich, Germany; ¹⁵Bavarian Cancer Research Center (BZKF), Munich, Germany; Depts. of ¹⁶Neurology, ¹⁷Neurosurgery, LMU University Hospital, LMU Munich, Munich, Germany; ¹⁸Department of Neurosurgery, Knappschaft University Hospital Bochum, Bochum, Germany; ¹⁹Dept. Radiation Oncology, LMU University Hospital, LMU Munich, Munich, Germany; ²⁰Institute of Neuroradiology, LMU University Hospital, LMU Munich, Munich, Germany; ²¹Dept. of Nuclear Medicine, University Hospital RWTH Aachen, Aachen, Germany; ²²Department of Radiology and Nuclear Medicine, Maastricht University Medical Center (MUMC+), Maastricht, The Netherlands; ²³Center for Integrated Oncology Aachen Bonn Cologne Duesseldorf (CIO ABCD), Germany

Correspondence

Prof Matthias Preusser
Division of Oncology
Department of Medicine I
Medical University of Vienna
Vienna 1090, Austria
Phone: +43-(0)1-40400-44450
Email: matthias.preusser@meduniwien.ac.at



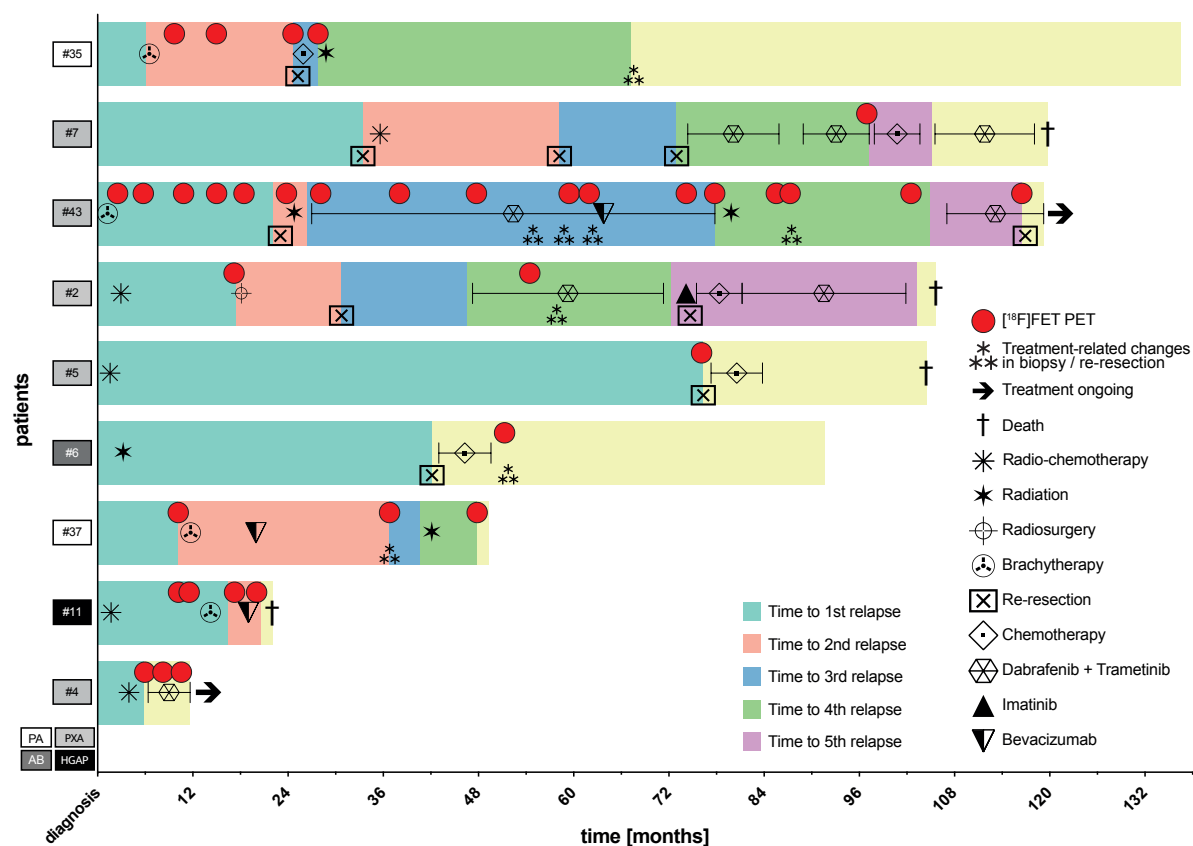

Supplemental Figure 1: Swimmer plot of eight selected patients after diagnosis of circumscribed astrocytic gliomas, including $[^{18}\text{F}]\text{FET}$ PET scans at various time points throughout the disease course, highlighting the complexity and diversity of treatments. Patient bars are sorted by follow-up duration and color-coded based on times to relapses. Of note, MRI, PET, and tissue samples of patient #6 with astroblastoma and treatment-related changes are presented in Figure 4. **Abbreviations:** **AB** = astroblastoma; **HGAP** = high-grade astrocytoma with piloid features; **PA** = pilocytic astrocytoma; **PXA** = pleomorphic xanthoastrocytoma