

Supplementary material 1 - Doi plots with LFK index of patient-based evaluation and feet-based evaluation.

The Prevalence and Anatomy of Accessory Navicular Bone: A Meta-Analysis

Surgical and Radiologic Anatomy

Kacper Stolarz, Aleksander Osiowski, Maciej Preinl, Maksymilian Osiowski, Barbara Jasiewicz, Dominik Tattera

Corresponding author:

Dominik Tattera, MD, dominik.tattera@gmail.com, Department of Orthopedics and Rehabilitation, Jagiellonian University

Medical College, Zakopane, Poland



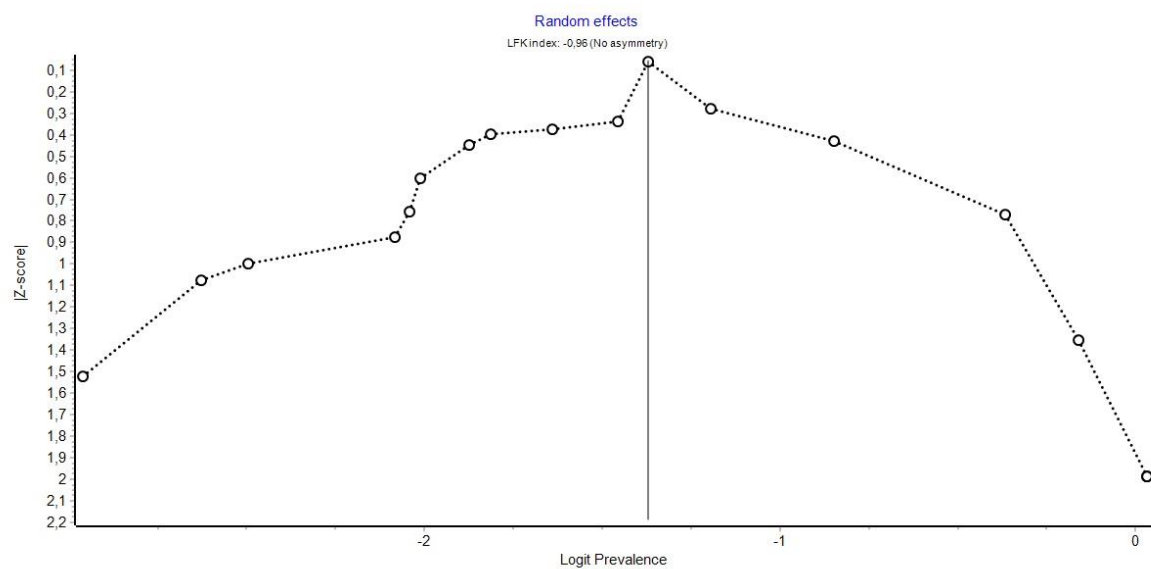

Supplementary figure 1 Doi plot with LFK index of patient-based evaluation



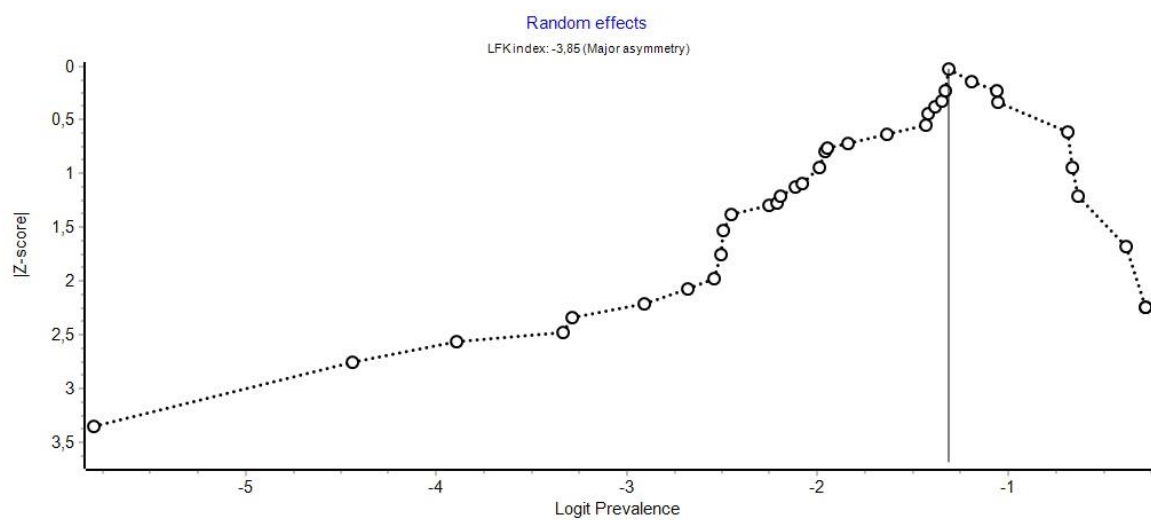

Supplementary figure 2 Doi plot with LFK index of feet-based evaluation