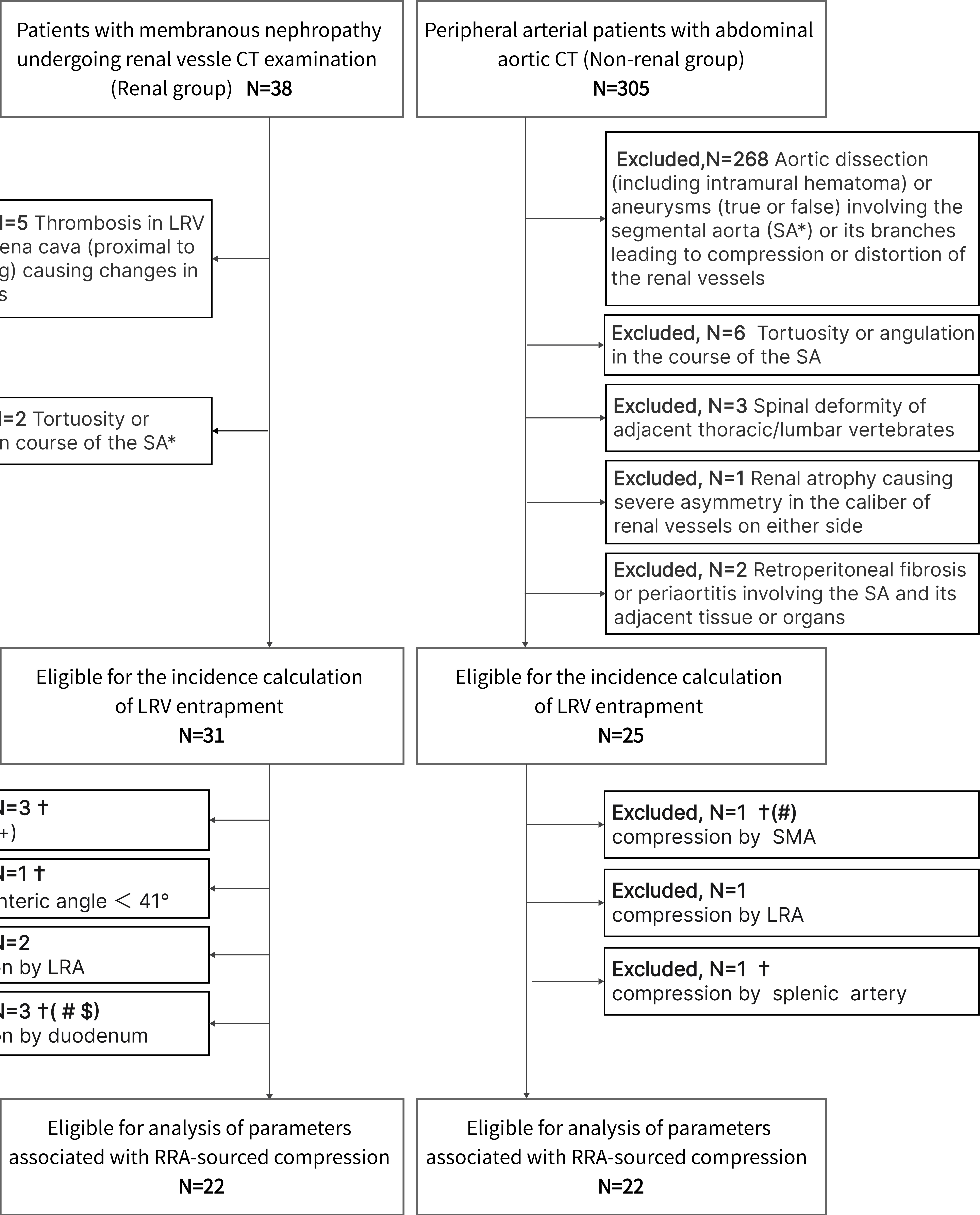




Supplement Material 1 Flowchart of the two patient cohorts with membranous nephropathy and peripheral arterial diseases between November 2018 and March 2023. CT, computed tomography; LRV, left renal vein; LRA, left renal artery; RRA, right renal artery; SMA, superior mesenteric artery; *SA, the segmental aorta between the distal edge of the celiac artery opening and the horizontal line corresponding to the lower pole of the lower kidney;†, with one case with RRA-sourced compression; †(#), the case was complex compression by RRA, LRA besides SMA; †(# \$), with one complex compression by RRA, LRA and SMA, besides duodenum.