Supplementary Fig. 6

a Chronic Active MS lesion

MS lesion specimen



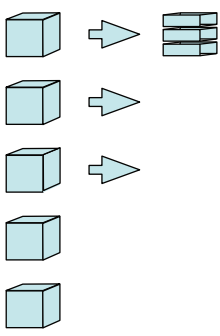

Characterization of the lesion - Immunohistochemistry
Morphological analysis - Electron microscopy
Protein detection - LC-MS/MS



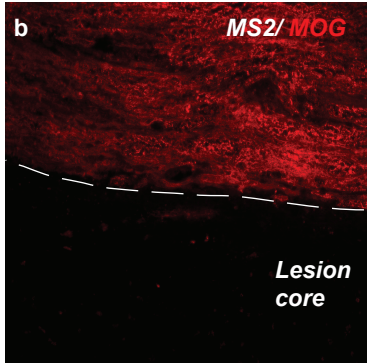

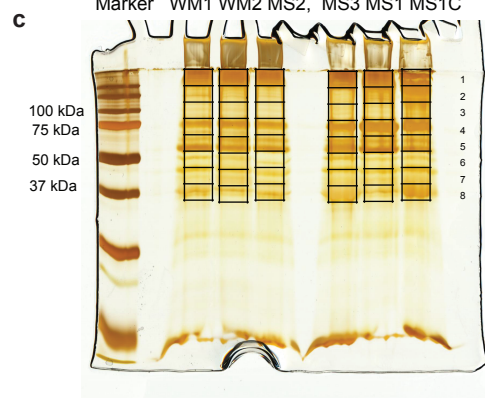

d TUNEL Assay - Active MS lesion



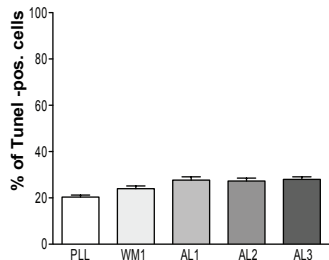

e TUNEL Assay - Chronic active MS lesion

