Patient chart for Mrs Amber Harriet Rudd
Chart # 27/11/2020
SSN:
Birthdate: 13/04/1932 (89 years)

Entries thru 29-10-2021
Printed 29-10-21 at 9:46a

Patient Right

Patient Left



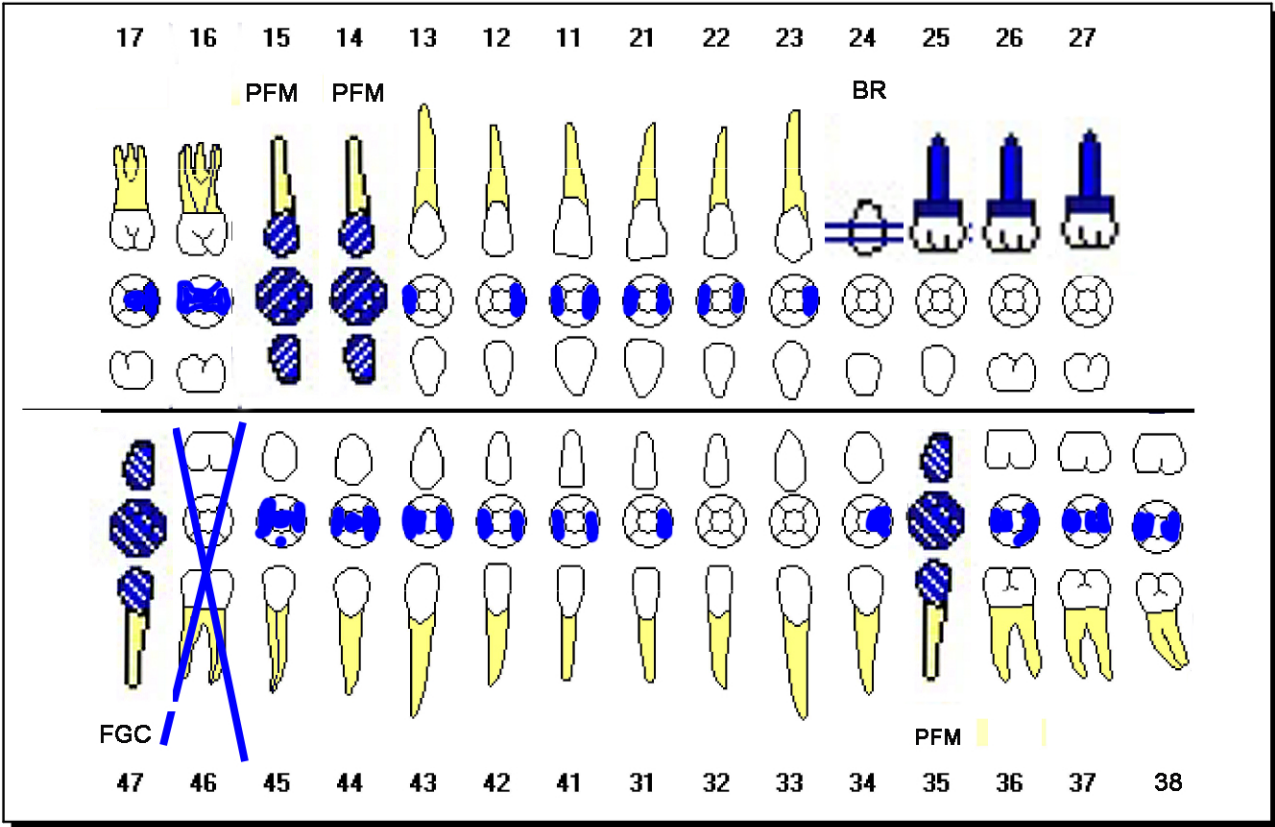

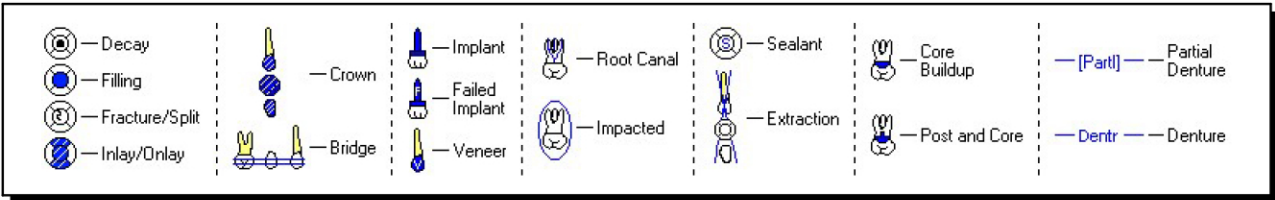

18-01-21	CG	Tooth #41	Concerned about chip in incisal edge, reassured. Display character(s): cn
18-01-21	CG	Tooth #47	Tooth coloured filling on MOD (from ledger)
18-01-21	CG	Tooth #47	Results: Restoratives Used EXCEPTIONS: Tetric Evo Ceram Bulk Fill Composite, Composite shades: IVB, Active prime and bond, Enamel Etch, Hypochlorite Clean
18-01-21	CG	Tooth #47	Results: LA Used EXCEPTIONS: Local Anaesthetic Used: Scandonest 3% by IDB, Number of Cartridges: 1
18-01-21	CG	Entire mouth	Results: Covid Questions EXCEPTIONS: Covid Questions Asked? PBWs, PA 14, 35
18-01-21	SC	Unattached	NOTE: (cn) Hyg Notes Tray 6150 24/11/20 110478 RFV: 3 mths MH: Mild dementia. Meds: Atorvastatin, Aspirin, Methotrexate, Omeprazole, Celebrex, Donepezil Hydrochloride Home cares: Green IDB Perio condition: Looking after implants well Tx: FM scl- hand and US FM prophyl pol OHI - advised patient to buy a soft TB when in the market for one next time. and to floss Display character(s): cn
18-01-21	SC	Entire mouth	Removal of calculus - first visit (from ledger)