Supplementary material

In the supplementary material the positions of the electrodes on the brain, the resection that rendered the patient seizure-free, the intracranial EEG during the seizure and the spectrograms of multiple channels are shown. The color coding of the channels corresponds to the color of the electrodes in the first figure.

Implanted Electrodes



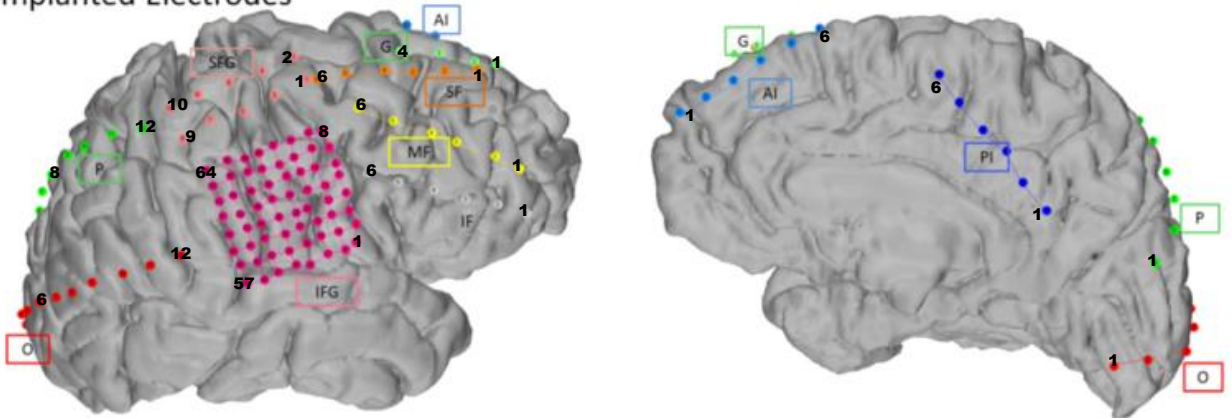

Resection



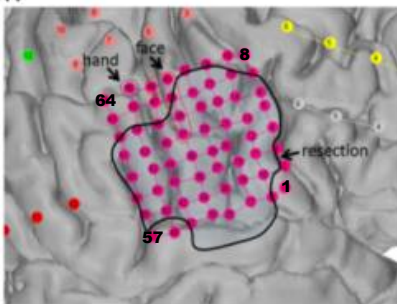

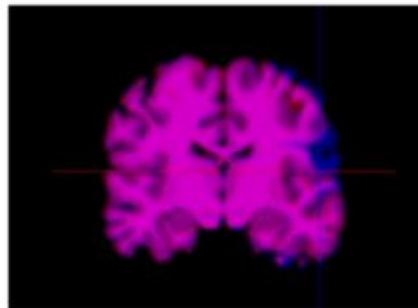

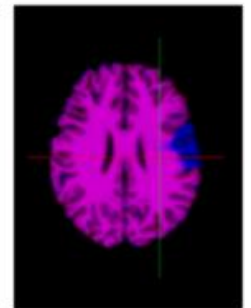

Intracranial EEG of the analyzed seizure



Spectrogram of a selection of channels during the seizure

