changes in presence of subgingival plaque



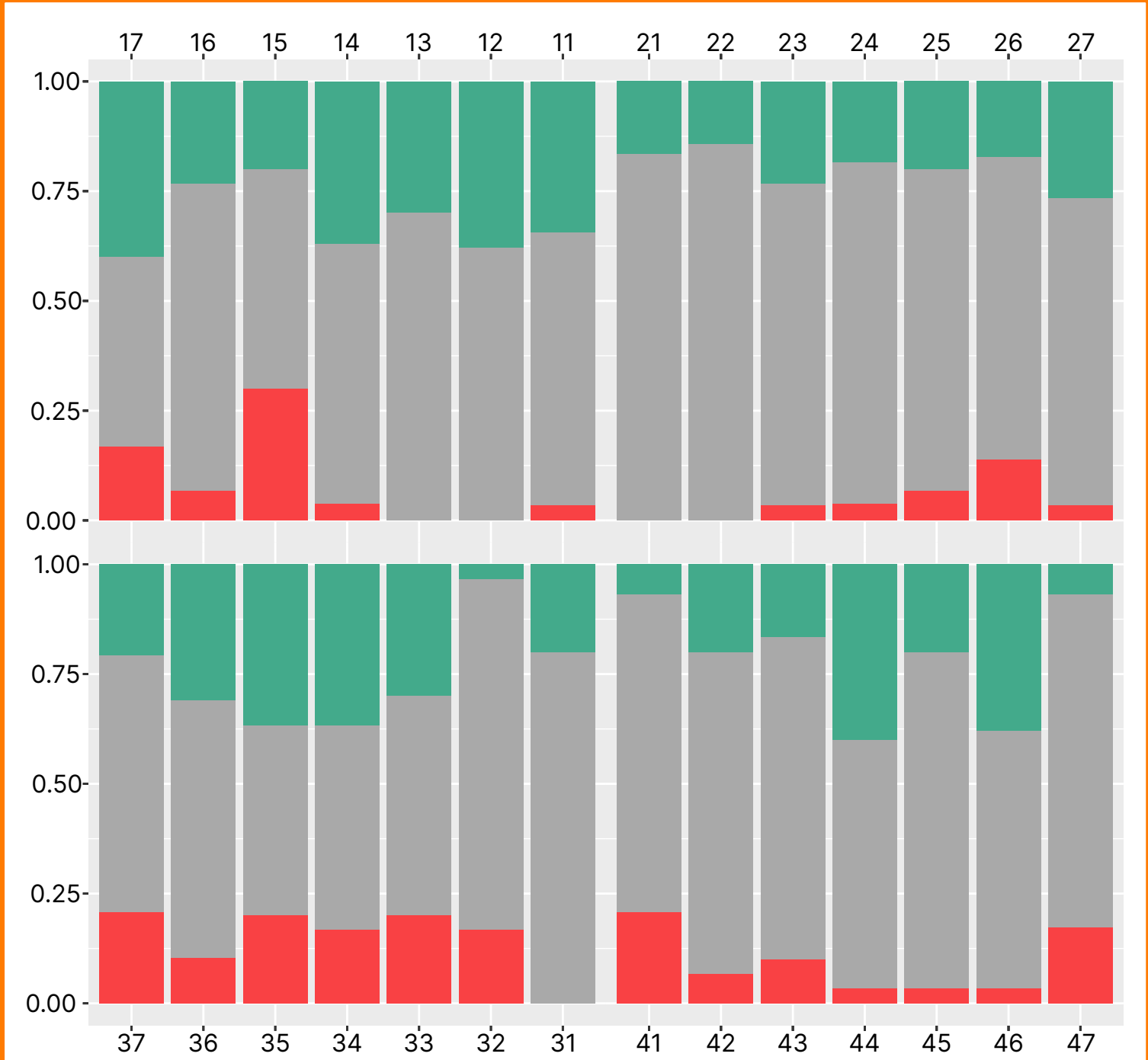

After 14 days of self-flossing (control nanofloss)
significant improvement in both characteristics ($p < 10^{-6}$)



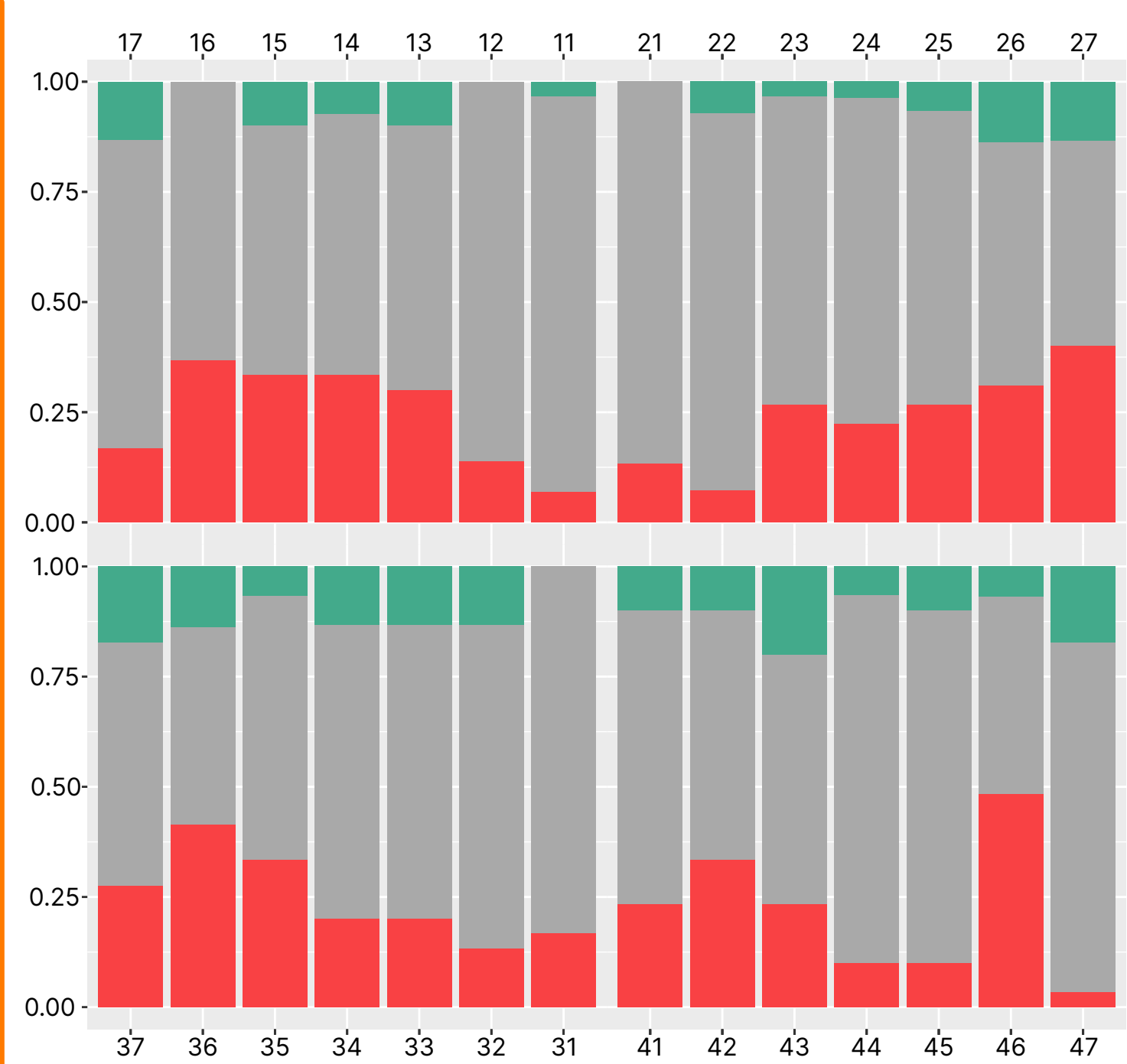

After 14 days wash-out phase
significant decline in both characteristics ($p < 10^{-6}$)



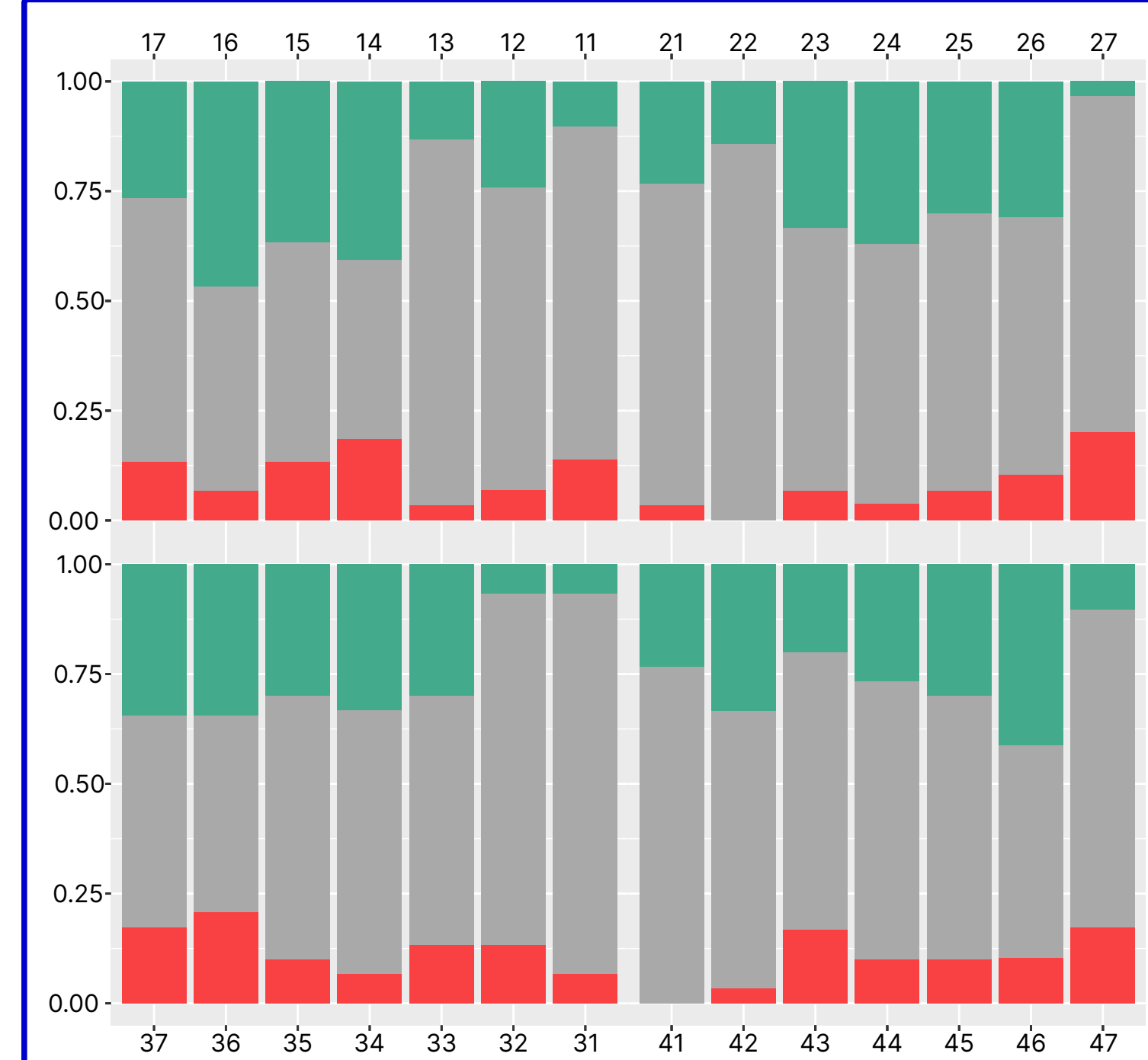

After 14 days of self-flossing (LS-nanofloss)
significant improvement in both characteristics ($p < 10^{-6}$)



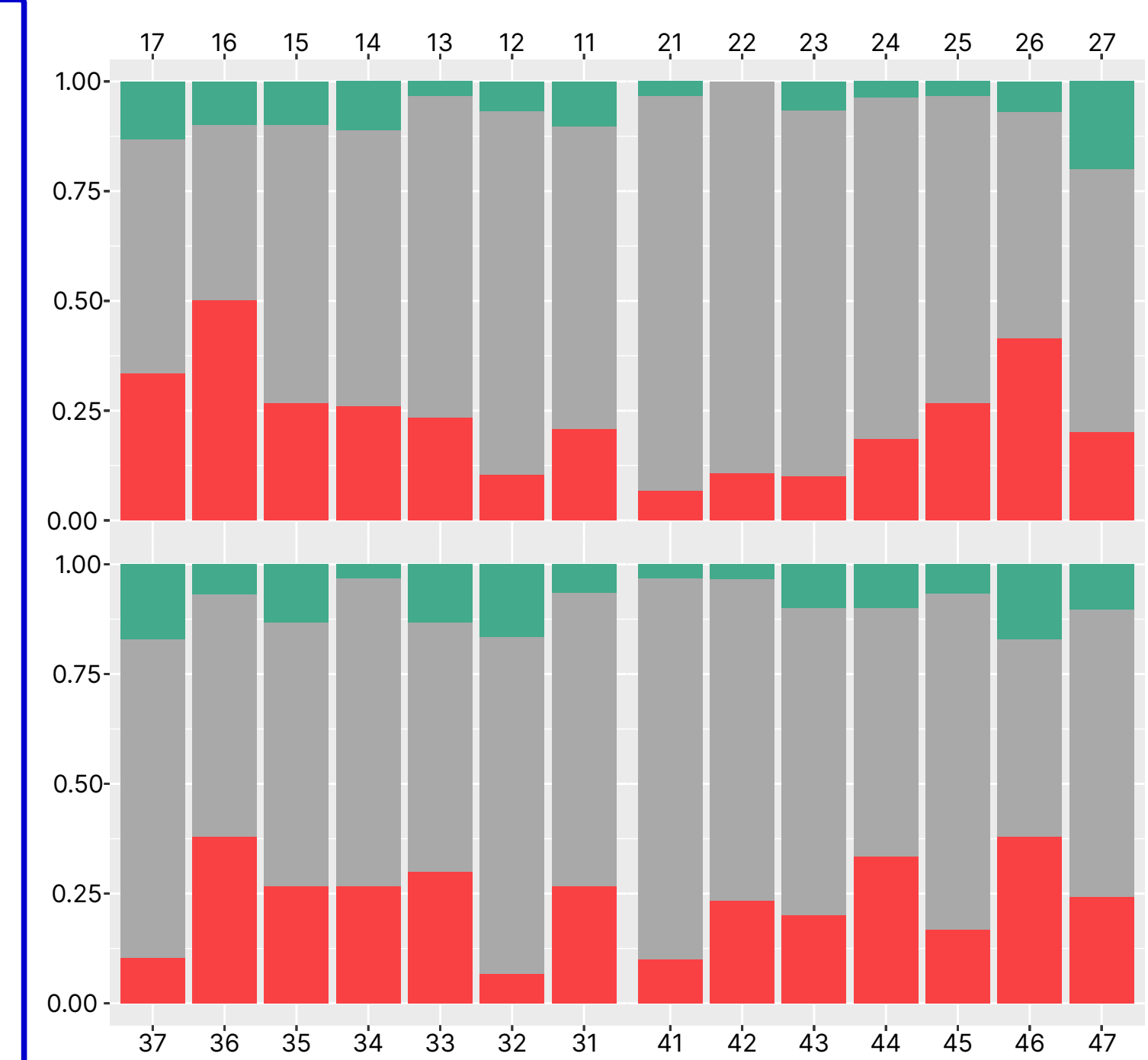

After 14 days wash-out phase
significant decline in both characteristics ($p < 10^{-6}$)



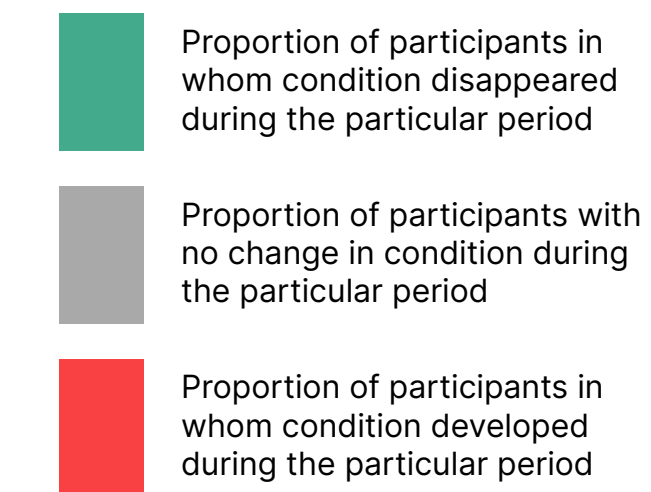

changes in presence of subgingival bleeding

