

The use of a viscous cysteamine eyedrop in a Belgian cohort: early 3-year results.

Emiel Matthys¹, MD; Heleen Delbeke¹ MD, PhD; Karel Van Keer², MD, PhD; Ingele Casteels¹, MD, PhD

¹ University Hospital Leuven, Belgium

² UHasselt, Belgium

Corresponding author:

Emiel Matthys

University Hospital Leuven

emieli.matthys@uzleuven.be

Supplementary Figure 1. Anterior corneal densitometry relative to therapy switch.



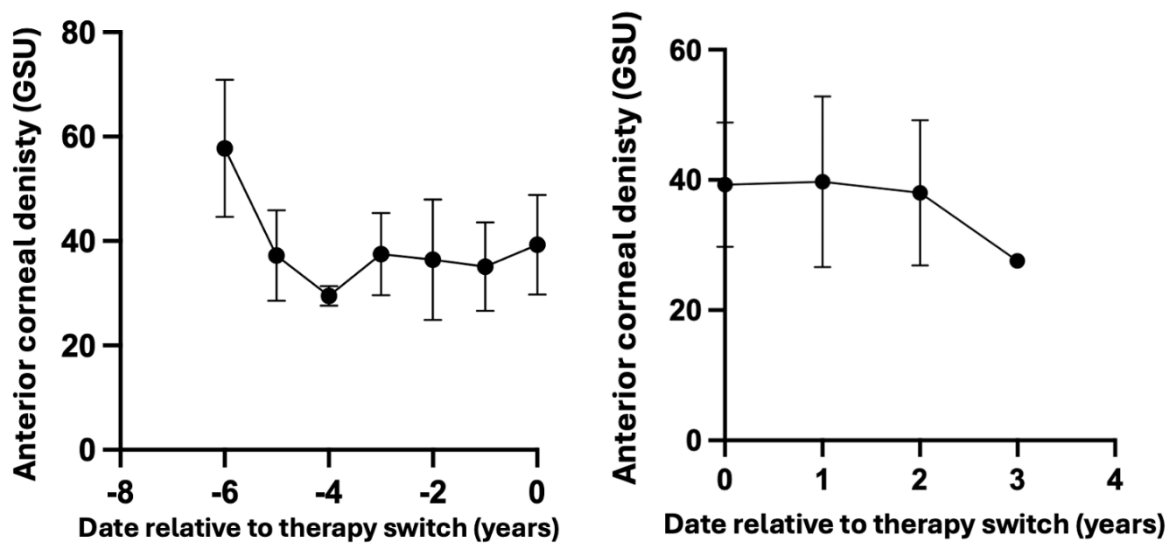

The anterior corneal density has a stable trend over time before and after switch to Cystadrops®. This was expected as we have a relatively older population with high rates of crystal deposition anterior to posterior.