

Three-Month Visual and Refractive Outcomes of Keratorefractive Lenticule Extraction (KLEx) for Myopia and Myopic Astigmatism Using the VISUMAX 800 in 1611 Eyes.

Aadithreya Varman MS¹

N.V.Arulmozhi Varman MS, DO¹

Karuna Adaikalam¹

Institutional affiliation:

1. Uma Eye Clinic, Chennai, India

Corresponding author (name, address, email):

Aadithreya Varman, Uma Eye Clinic - O block, No.995, 2nd Avenue, Annanagar,

Chennai-40. Email: aadithreyavarman@gmail.com



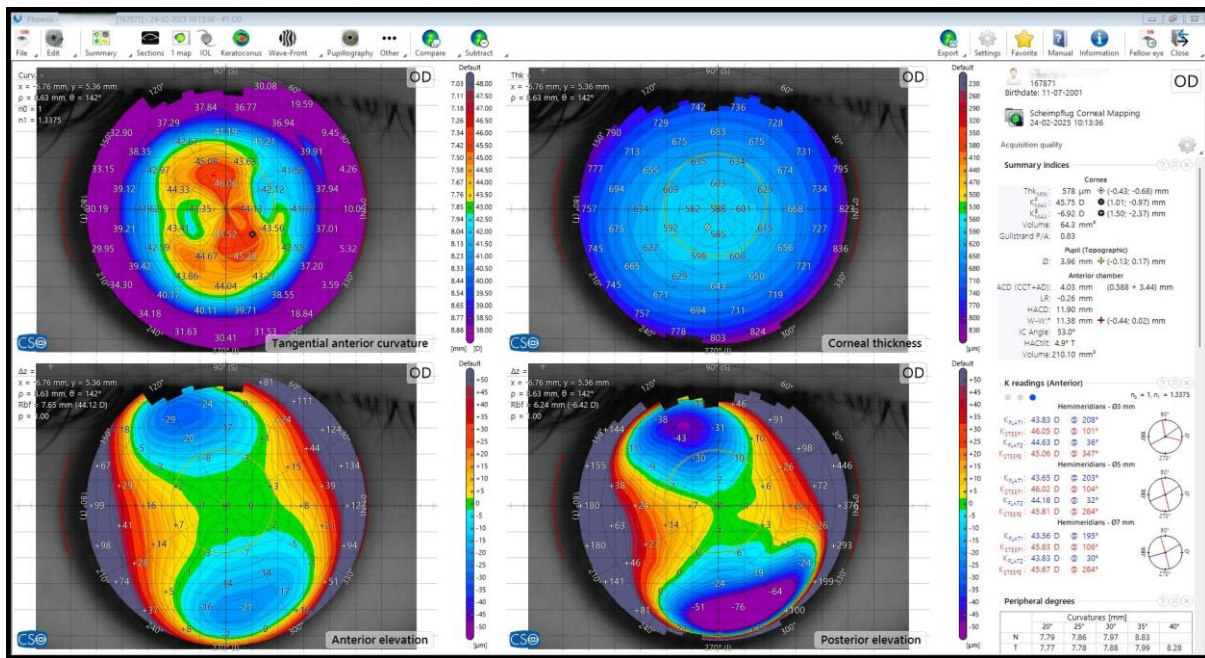

Supplementary Figure 1: Reference Pre-op corneal topography



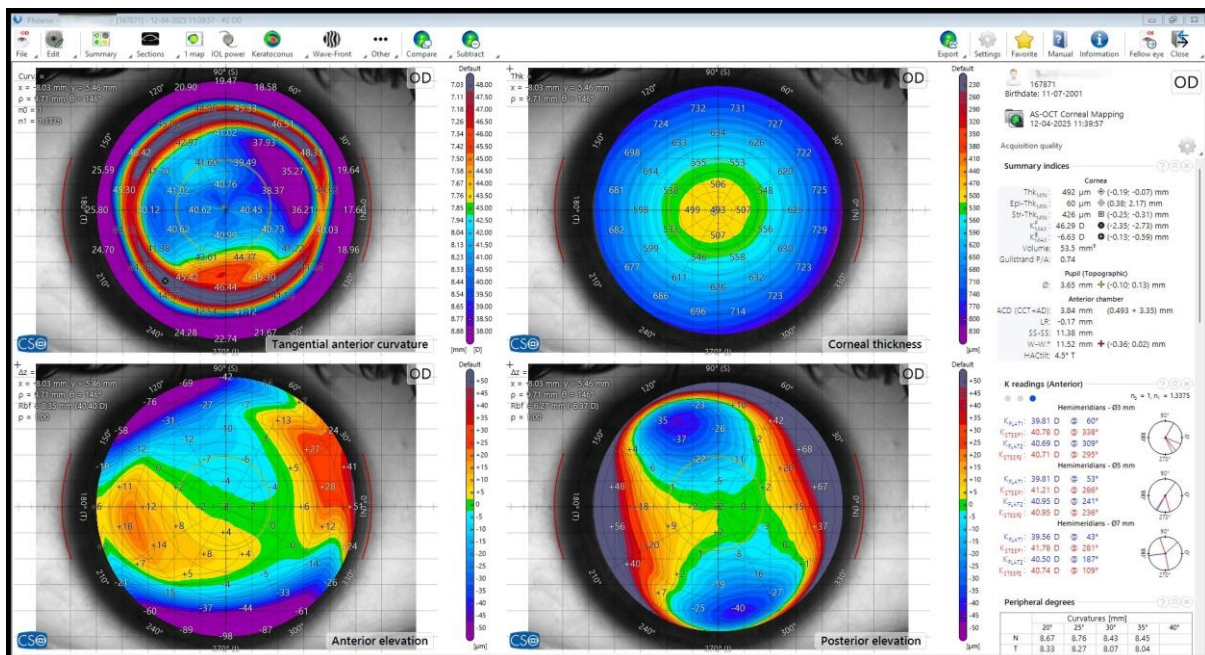

Supplementary Figure 2: Reference Post-op corneal topography



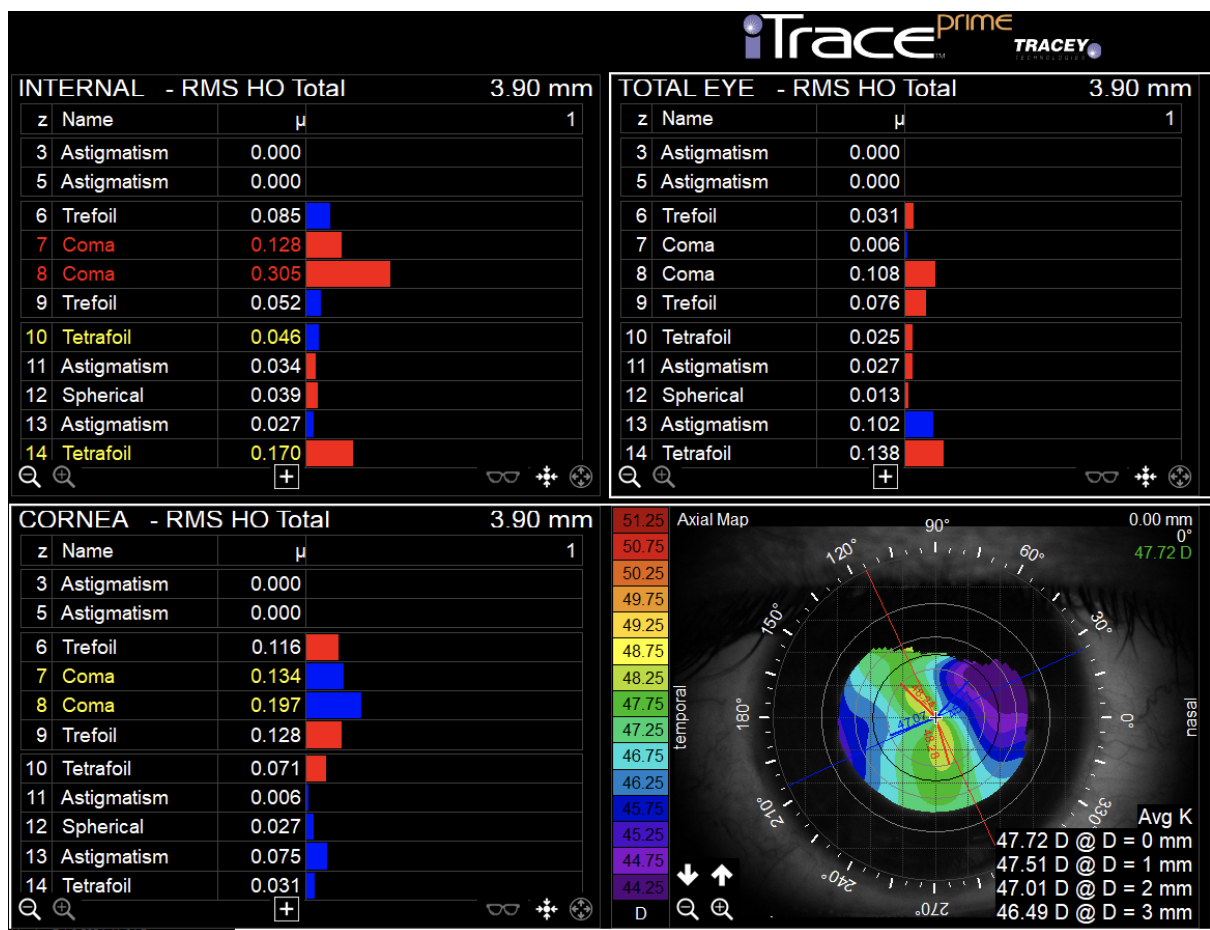

Supplementary Figure 3: Reference Pre-op aberrations



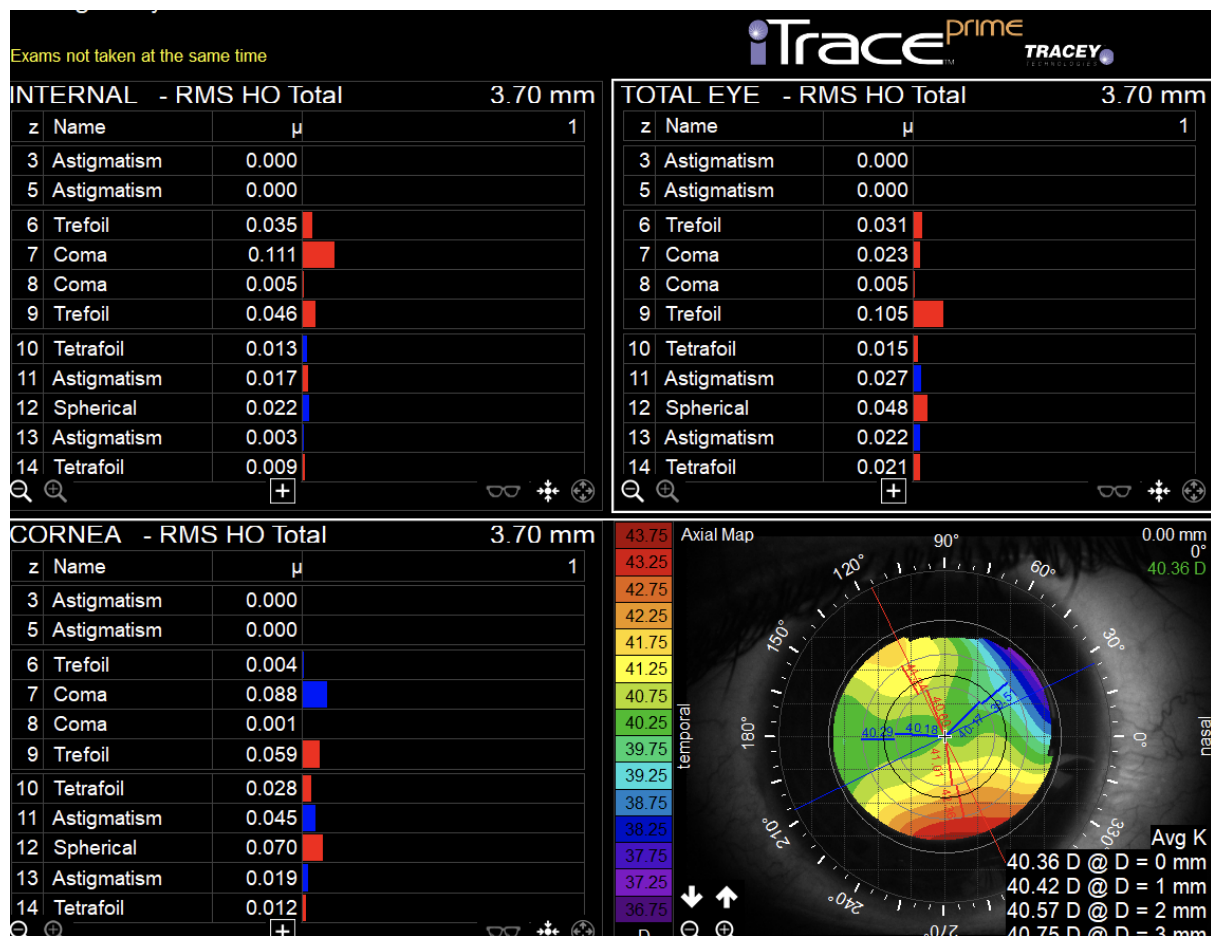

Supplementary Figure 4: Reference Post-op aberrations