

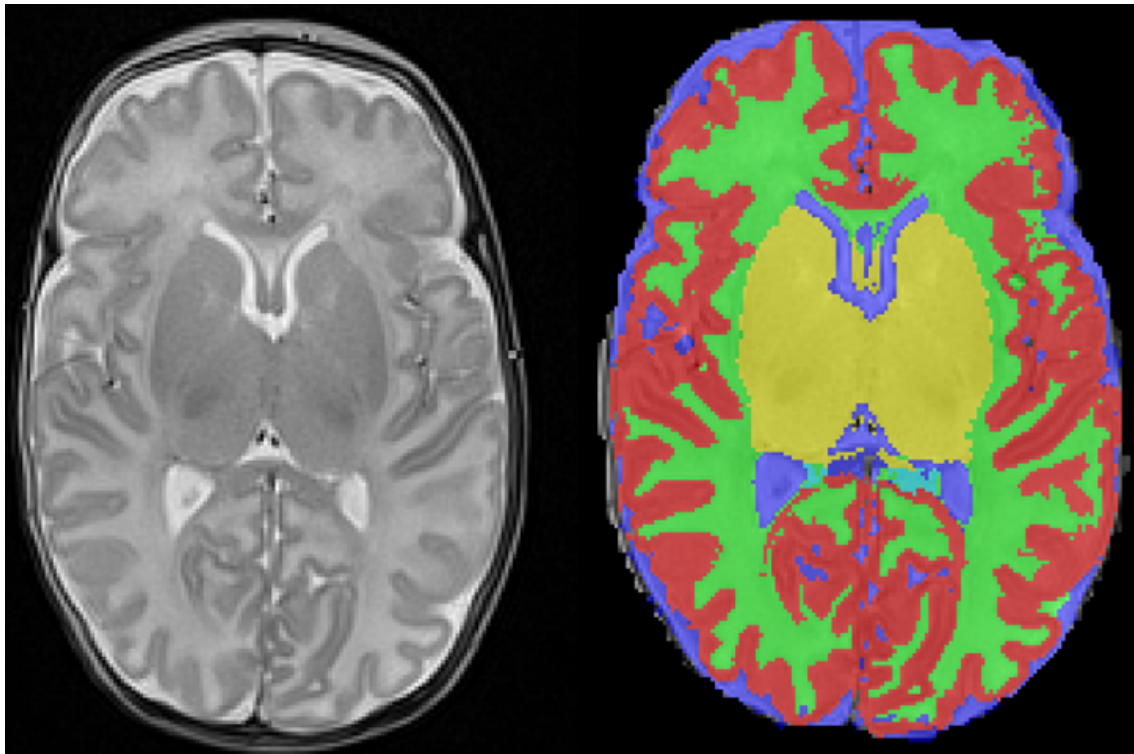


Figure S2. Representative sample of a brain T2W MRI axial slice (left), with tissue/structure segmentation (right) performed by MANTiS (Vaz TF et al. Brain Extraction Methods in Neonatal Brain MRI and Their Effects on Intracranial Volumes. *Applied Sciences*. 2024; 14(4):1339. <https://doi.org/10.3390/app14041339>). The overlay is color coded (cortical grey matter, red; white matter, green; cerebral spinal fluid, purple; deep nuclear grey matter, yellow; hippocampus, light blue).