Supplemental Figure 1

Supplemental Figure 2

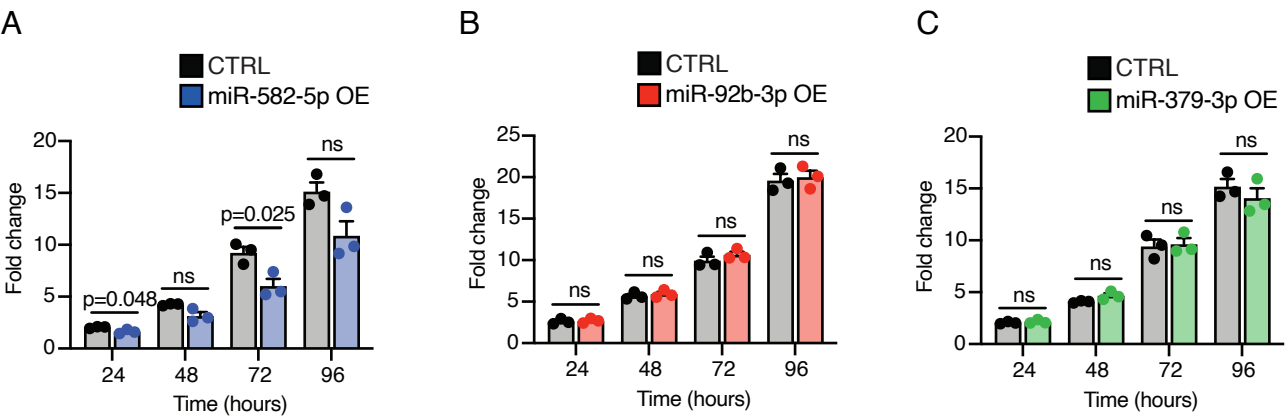

Supplemental Figure 3

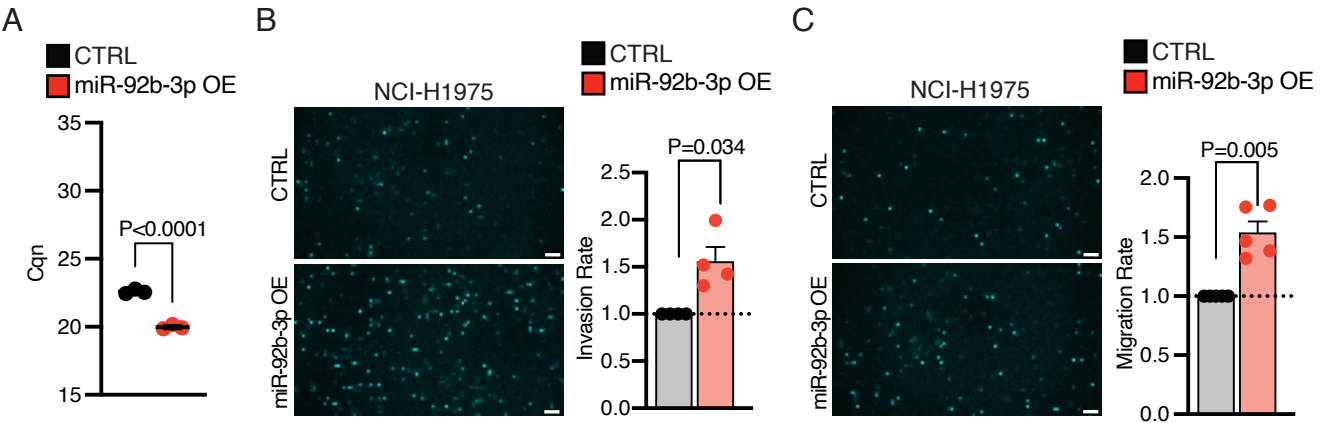

Supplemental Figure 4

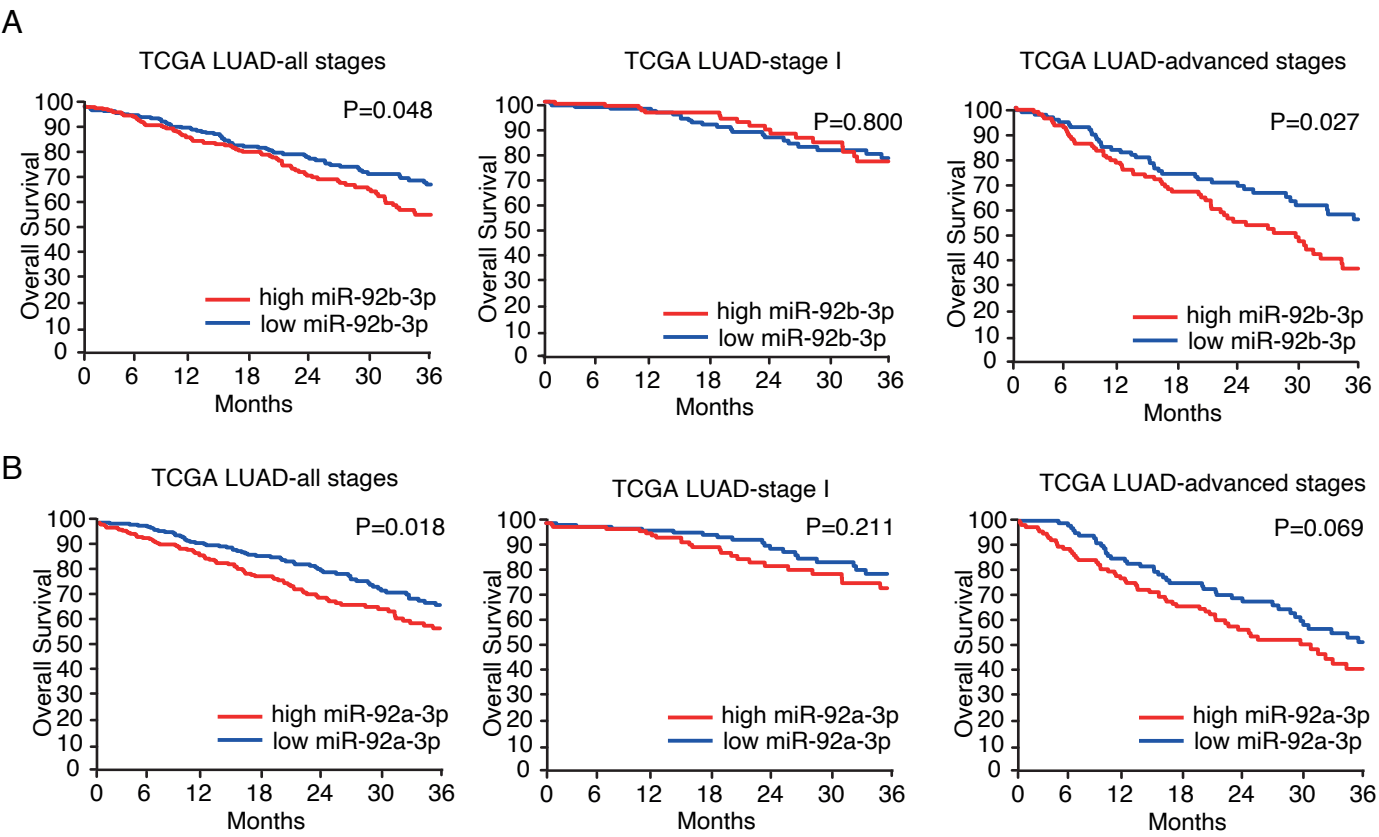

Supplemental Figure 5

A

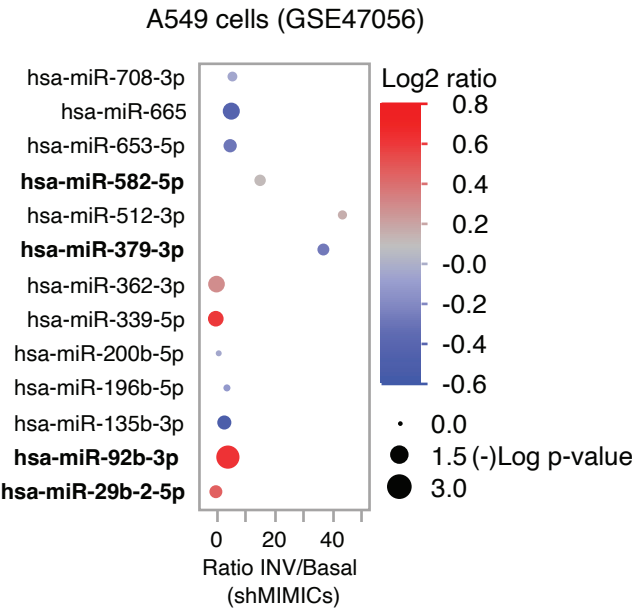

Supplemental Figure 6

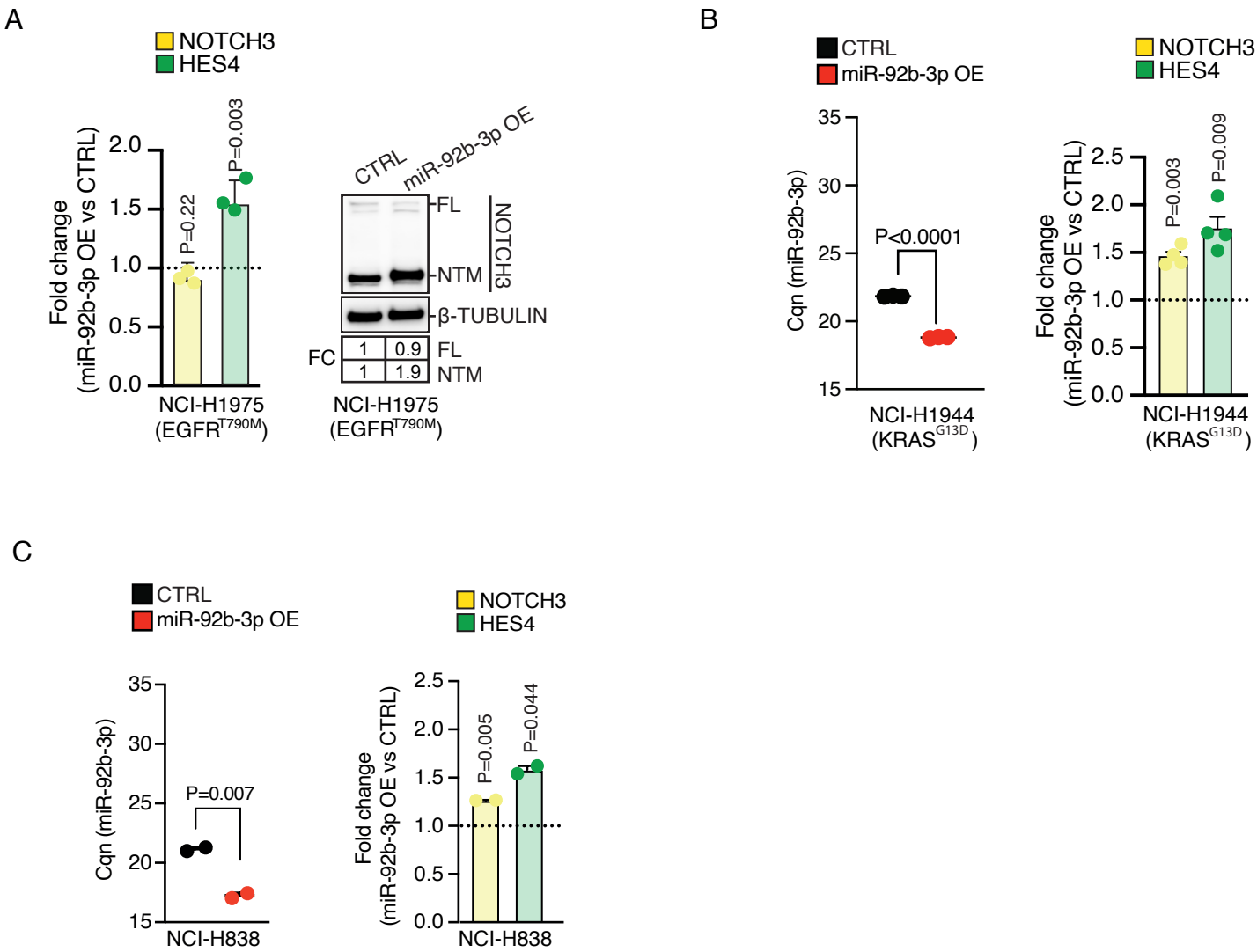

Supplemental Figure 7

A



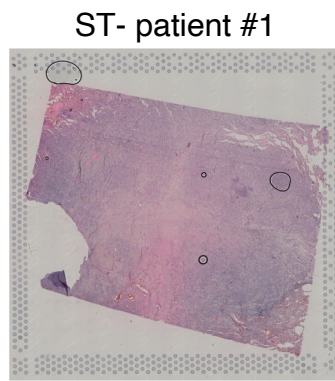

ST- patient #2



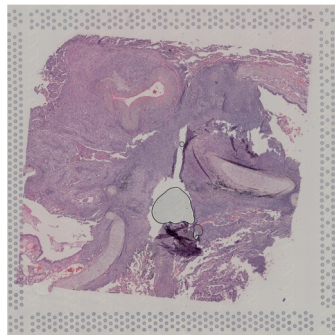

ST- patient #3



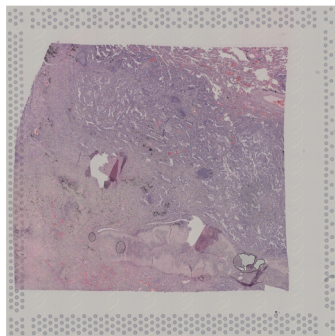

B

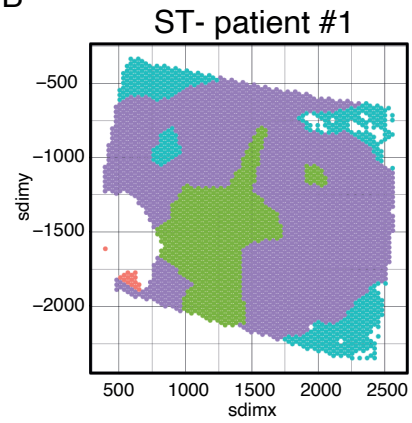

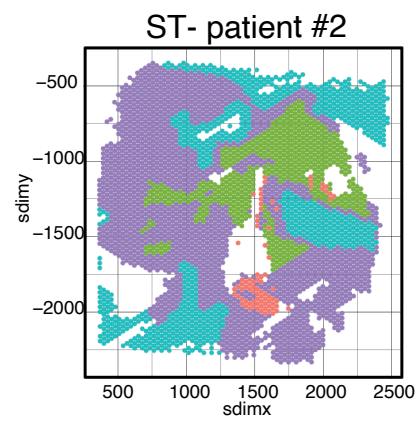

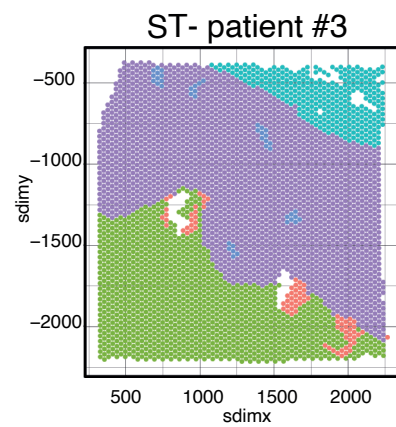

Pathologist Annotation

- Fold/Artifacts
- Necrosis
- Normal Area
- Tumor Infiltrating Lymphocytes
- Tumor Area

Supplemental Figure 8

A



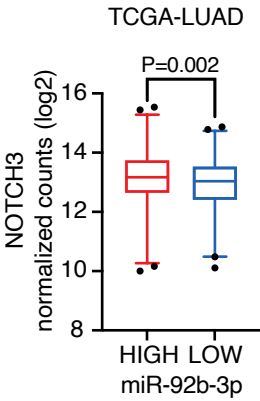

B

