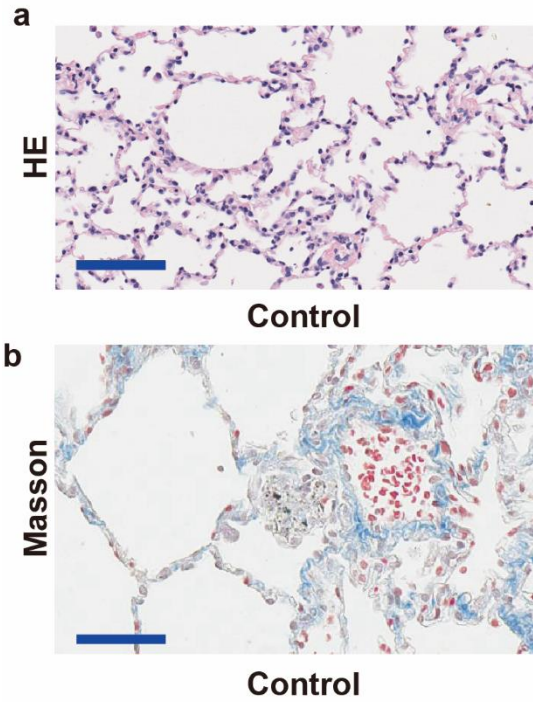




Supplementary information, Fig. S4 Histopathological analysis of lung changes in control rhesus macaques. Two RMs were inoculated with DMEM. Histological analysis was performed on tissues collected at 3 dpi and 6 dpi. (a) HE staining of the lung tissues. (b) Masson staining of lung tissue. Blue scale bar: 100 μ m.