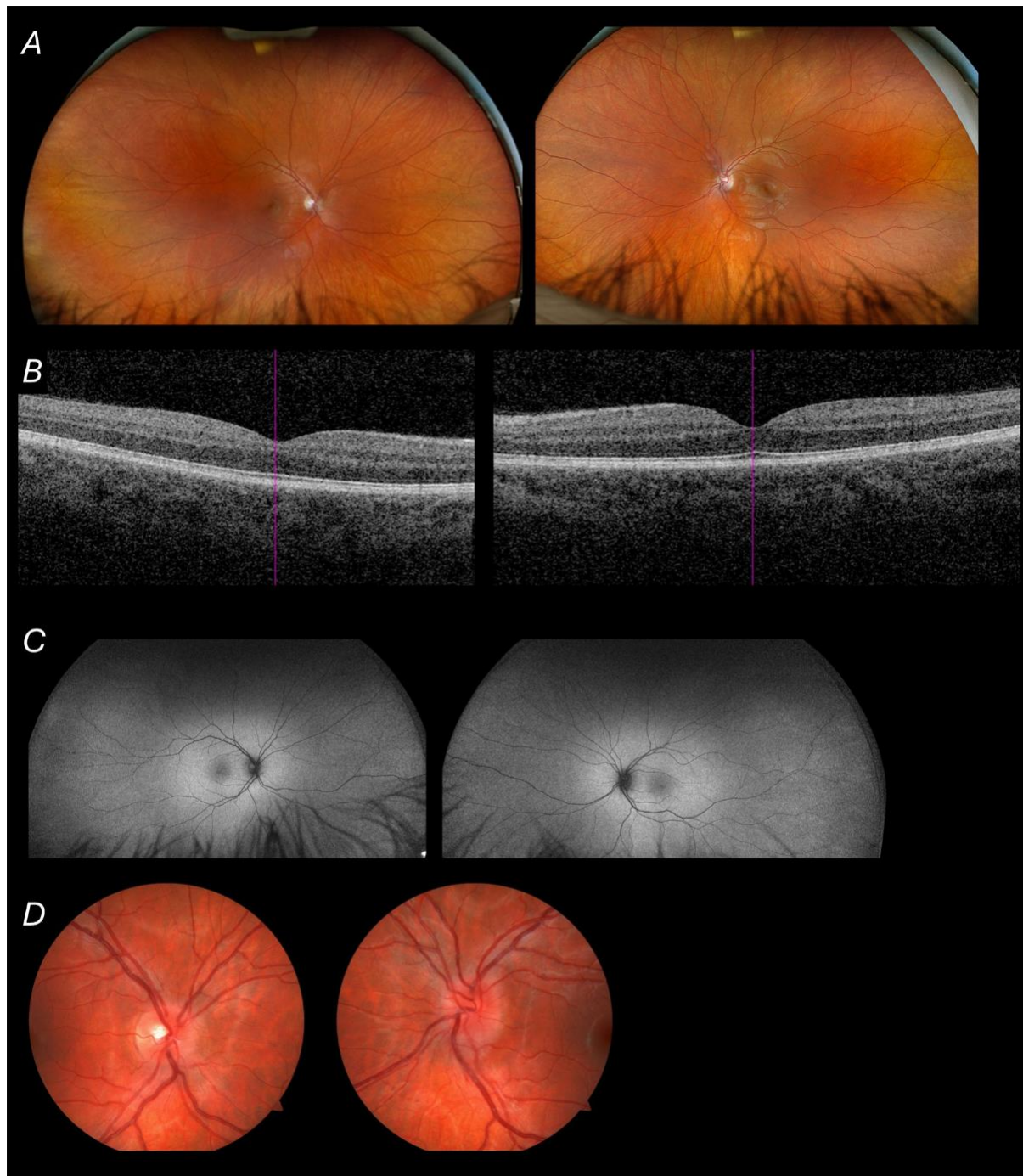




Supplementary Figure 1. Multimodal imaging from Case 1 of both eyes. A, Ultra-widefield pseudocolour fundus images at age 19. B, OCT images. C, Autofluorescence imaging. D, Colour fundus images at age 17.