

Supplementary Information

A novel *PRKAG2* mutation in a Chinese family with cardiac hypertrophy and ventricular pre-excitation

**Kun-Qi Yang^{1¶}, Chao-Xia Lu^{2¶}, Ying Zhang^{1¶}, Yan-Kun Yang¹, Jia-Cheng Li²,
Tian Lan³, Xu Meng¹, Peng Fan¹, Tao Tian¹, Lin-Ping Wang¹, Ya-Xin Liu¹, Xue
Zhang^{2*}, Xian-Liang Zhou^{1*}**

¹Department of Cardiology, Fuwai Hospital, National Center for Cardiovascular Diseases, Chinese Academy of Medical Sciences and Peking Union Medical College, Beijing, China

²McKusick-Zhang Center for Genetic Medicine, State Key Laboratory of Medical Molecular Biology, Institute of Basic Medical Sciences, Chinese Academy of Medical Sciences and Peking Union Medical College, Beijing, China

³Department of Magnetic Resonance Imaging, Cardiovascular Imaging and Intervention Center, Fuwai Hospital, National Center for Cardiovascular Diseases, Chinese Academy of Medical Sciences and Peking Union Medical College, Beijing, China

Supplementary Figure and legend

Supplementary Figure S1



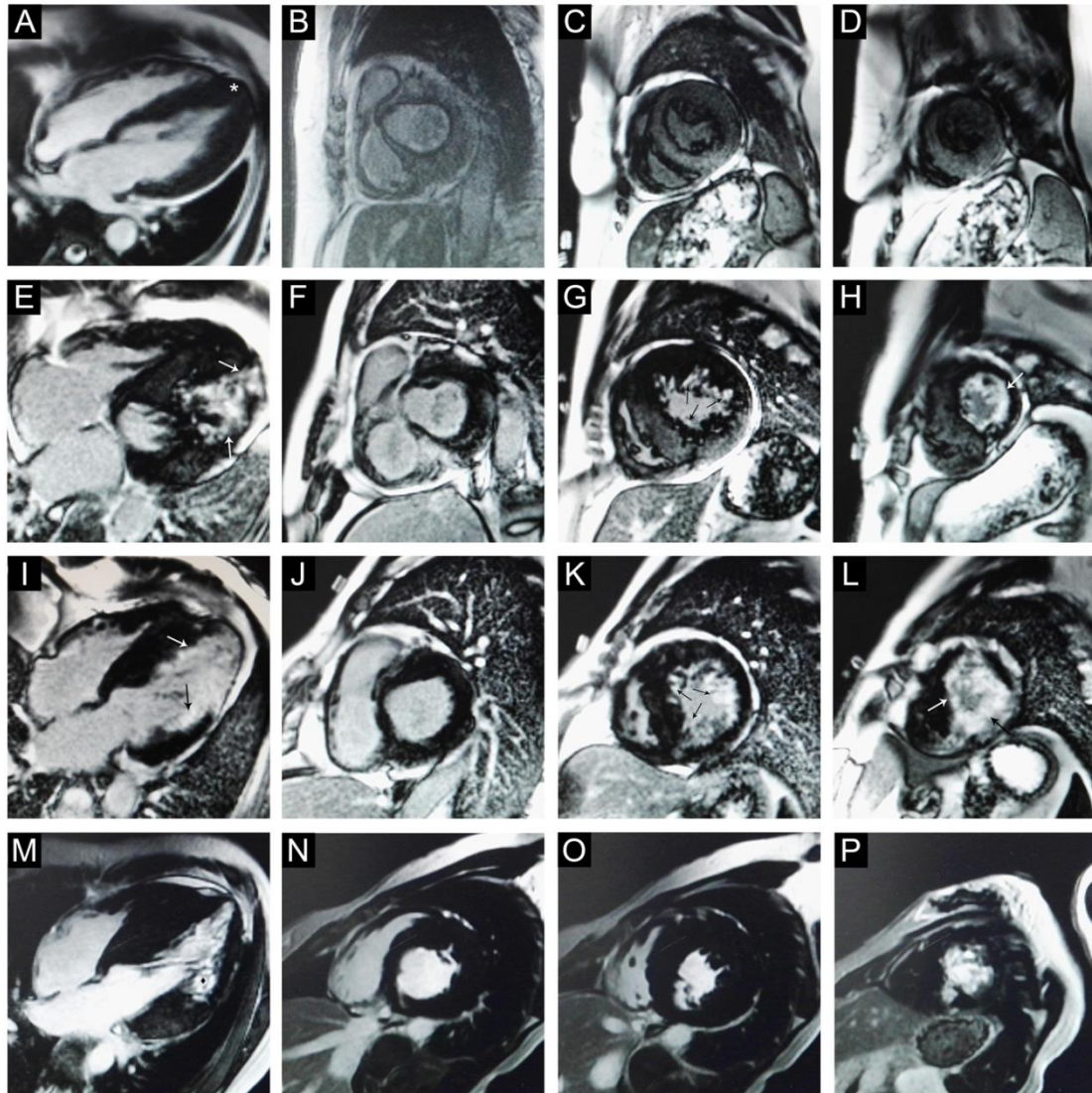

Supplementary Figure S1

Contrast-enhanced CMR images in four affected members with *PRKAG2*

p.V336L mutations in the current family. A, II-3; B, II-5; C, II-9; and D, III-6.

* indicates apical hypertrophy, arrows indicate late gadolinium enhancement, ♦

indicates noncompaction of ventricular myocardium.