Supplementary Information

Corticosteroid eye drop instillation aggravates the development of *Acanthamoeba* keratitis in rabbit corneas inoculated with *Acanthamoeba* and bacteria

Hayate Nakagawa, *MD, PhD*^{1*}, Naohito Koike, *MD, PhD*², Tomoko Ehara, *PhD*²,
Takaaki Hattori, *MD, PhD*¹, Akitomo Narimatsu, *MD*¹, Shigeto Kumakura, *MD, PhD*¹,
Hiroshi Goto, *MD, PhD*¹

Supplemental Figure 1



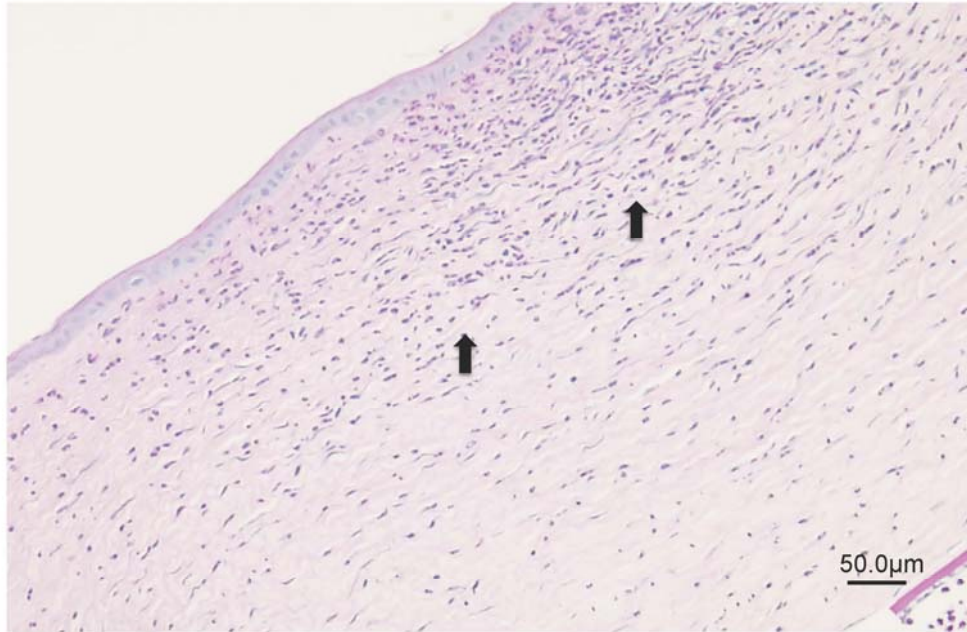

Supplementary Figure 1. Histological finding of corneal tissue inoculated with *Acanthamoeba* plus low-density *P. aeruginosa* and treated with levofloxacin immediately and with BSP 12 hours later. PAS staining. Mild corneal infiltration (↑) is observed.