Regulatory T cell phenotype and anti-osteoclastogenic function in experimental periodontitis

Carla Alvarez^{1,2}, Salwa Suliman^{1,3}, Rawan Almarhoumi¹, Maria Elena Vega², Carolina Rojas², Gustavo Monasterio², Mario Galindo^{4,5}, Rolando Vernal^{2*}, and Alpdogan Kantarci^{1*}

A

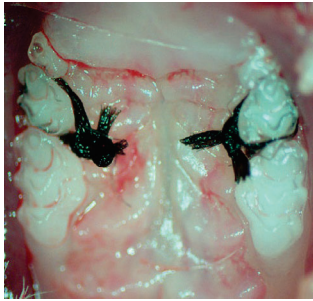

B

Baseline

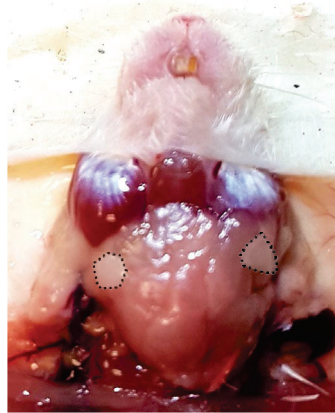

Ligature

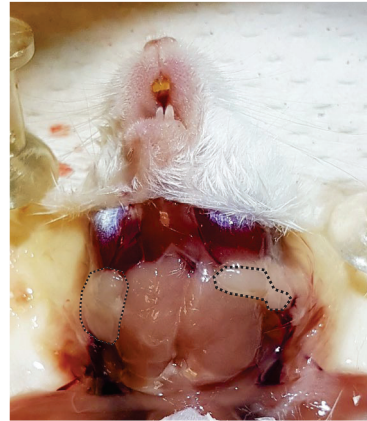

C

Cervical Lymph-Nodes



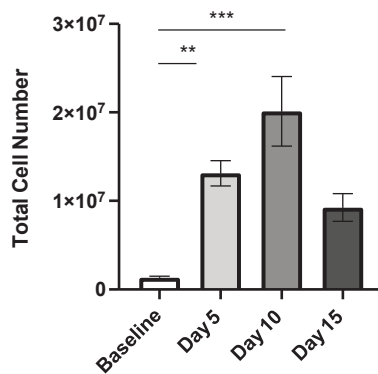

Spleen



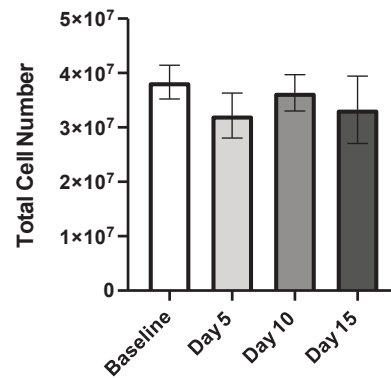

Supplementary Figure 3. Cervical Lymph-nodes size and cellularity after ligature- induced periodontitis. A) Palatal vision of the silk-ligatures tied around bilateral second molars. B) Comparison of the cervical lymph-nodes size (shown as grey area) between a baseline animal and a periodontitis-induce animal (10 days). C) Changes in the total cell number in cell suspension obtained from cervical lymph-nodes and spleens of animals with ligatures for 5, 10, or 15 days and control (Baseline).