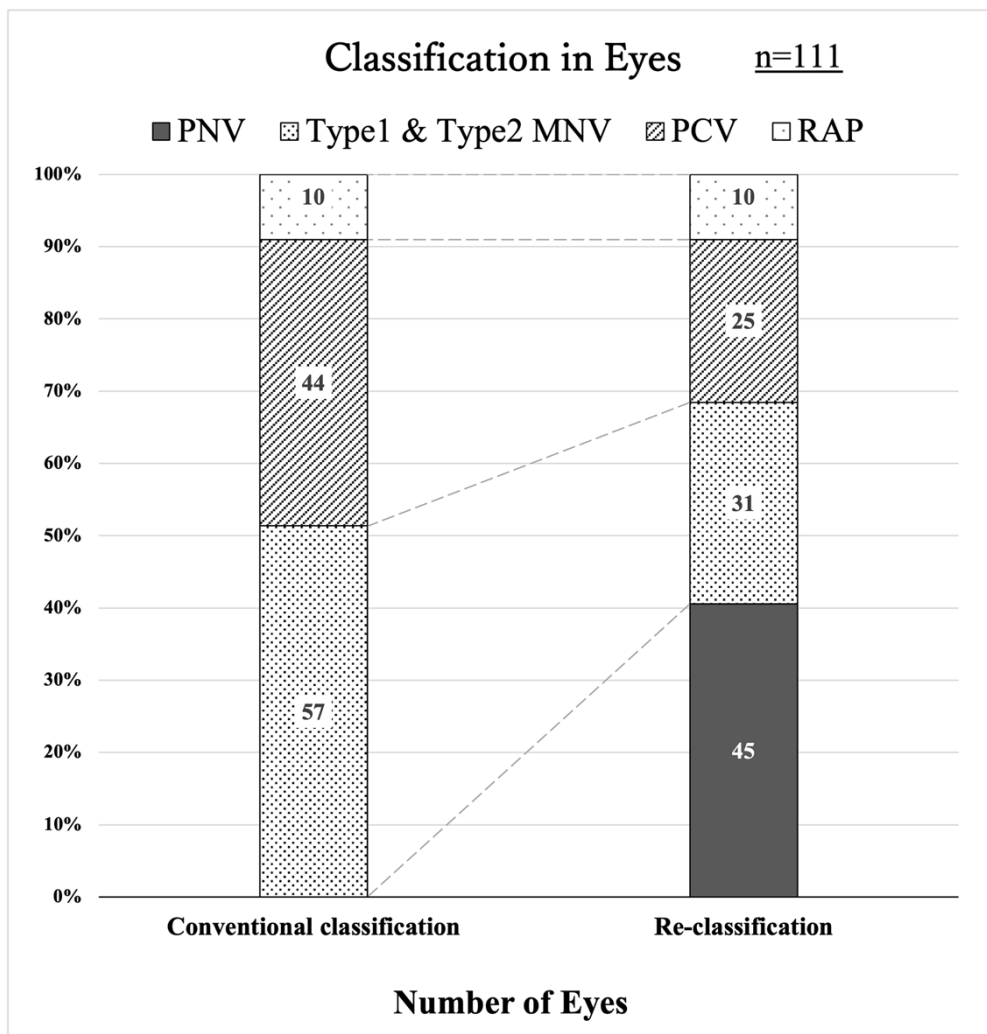




Supplementary Figure S1.

Conventional classification and re-classification in Eyes with MNV secondary to age-related macular degeneration and including PNV.

PNV, pachychoroid neovascuopathy; MNV, macular neovascularization; PCV, polypoidal choroidal vasculopathy; RAP, retinal angiomatous proliferation