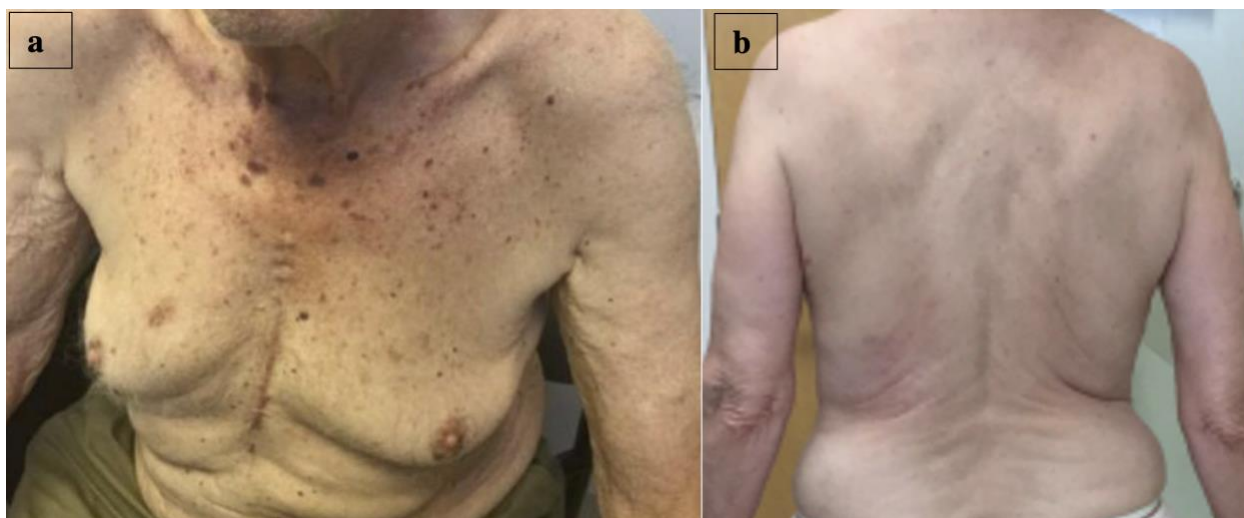




Supplemental Figure 1. Clinical images of Chronic pruritus of unknown origin in (a) A 90-year-old man and (b) A 70-year-old woman.