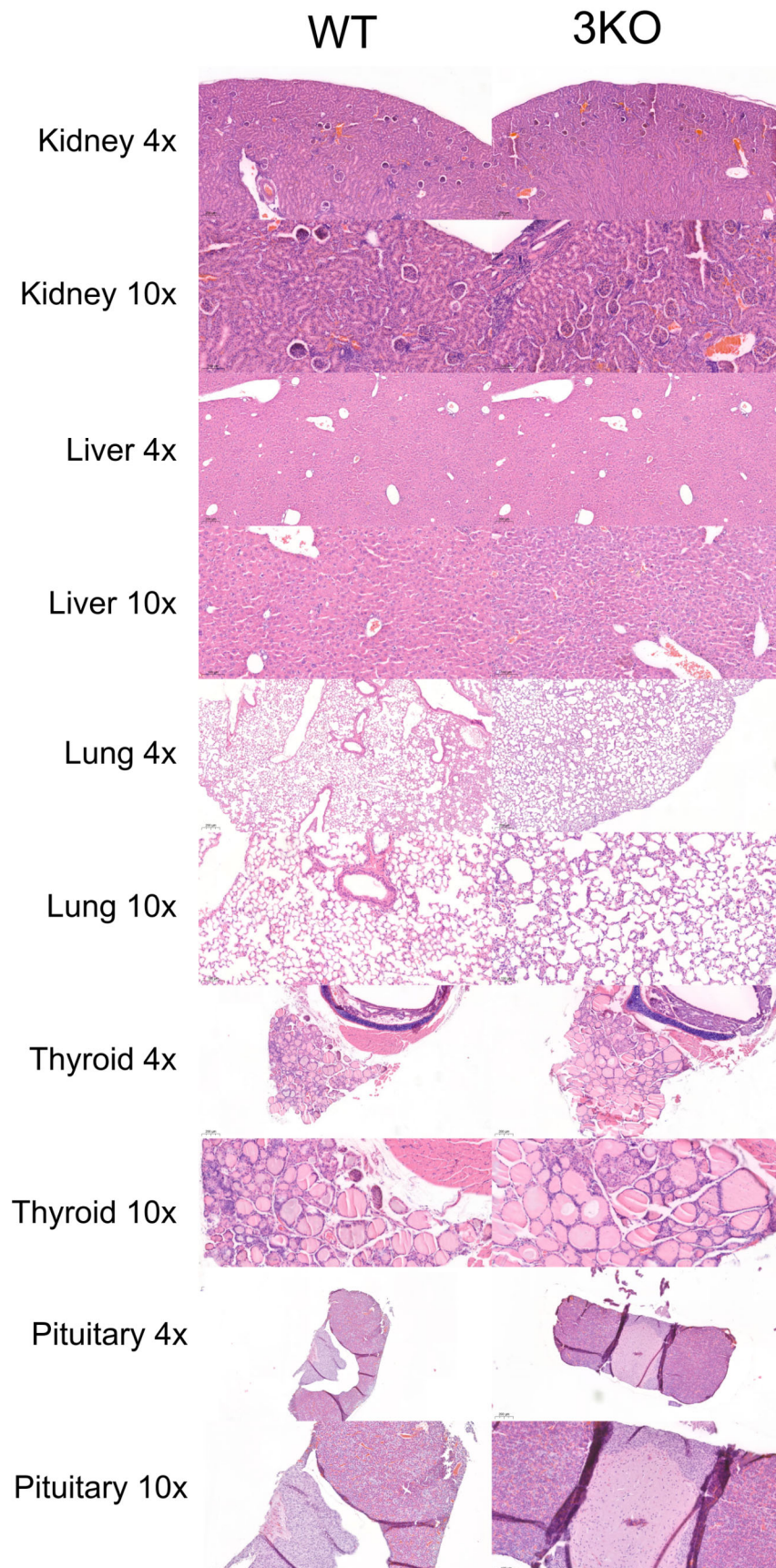




Supplemental Figure 1. Hematoxylin and eosin staining of the indicated tissues from one year old WT and 3KO mice. No neoplastic lesions were observed in tissues from mutant mice.