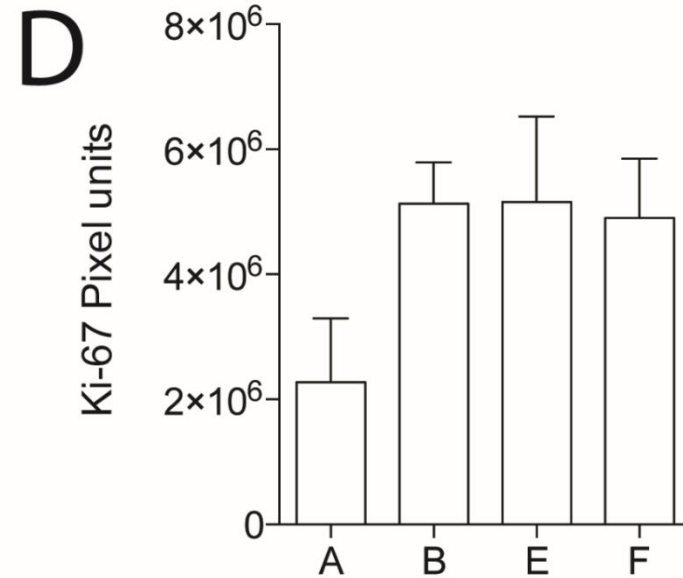
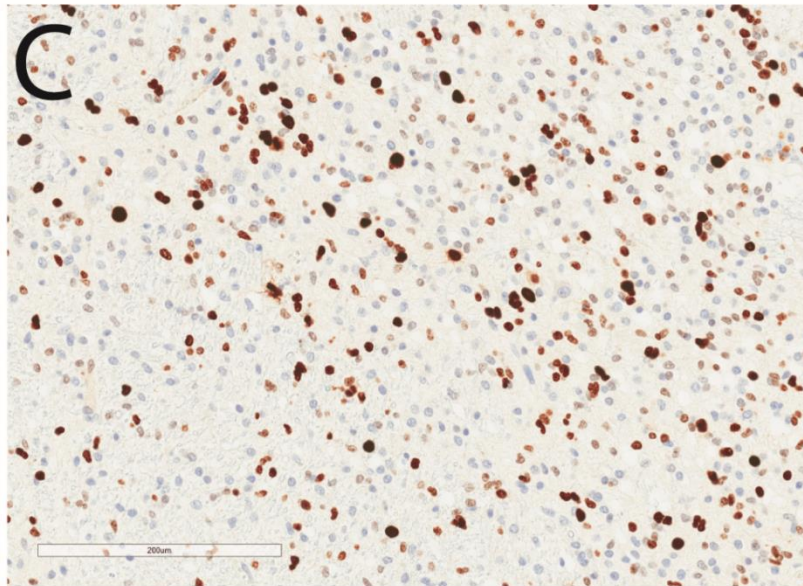
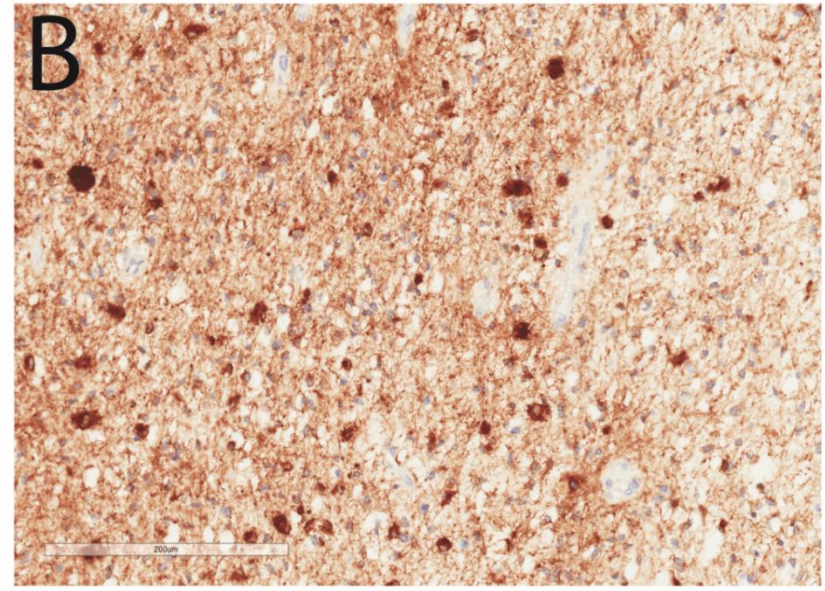
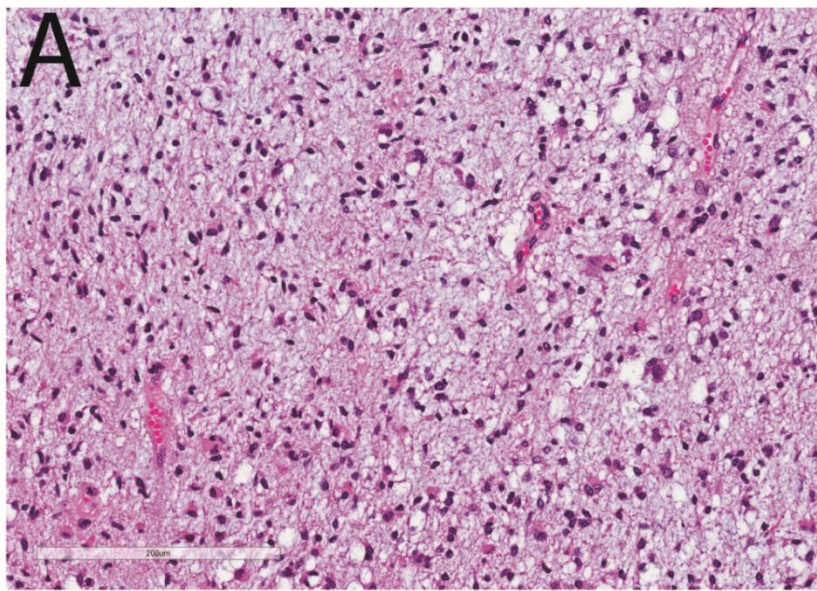




Supplementary Figure 2. Histopathology and IHC results for each tumor sample

(A) Pathology shows a diffuse infiltrative glioma with focal anaplastic changes. (B) Tumor cells show expression of GFAP. (C-D) An immunostain for Ki-67 shows marked heterogeneity from region to region.