Landmarks



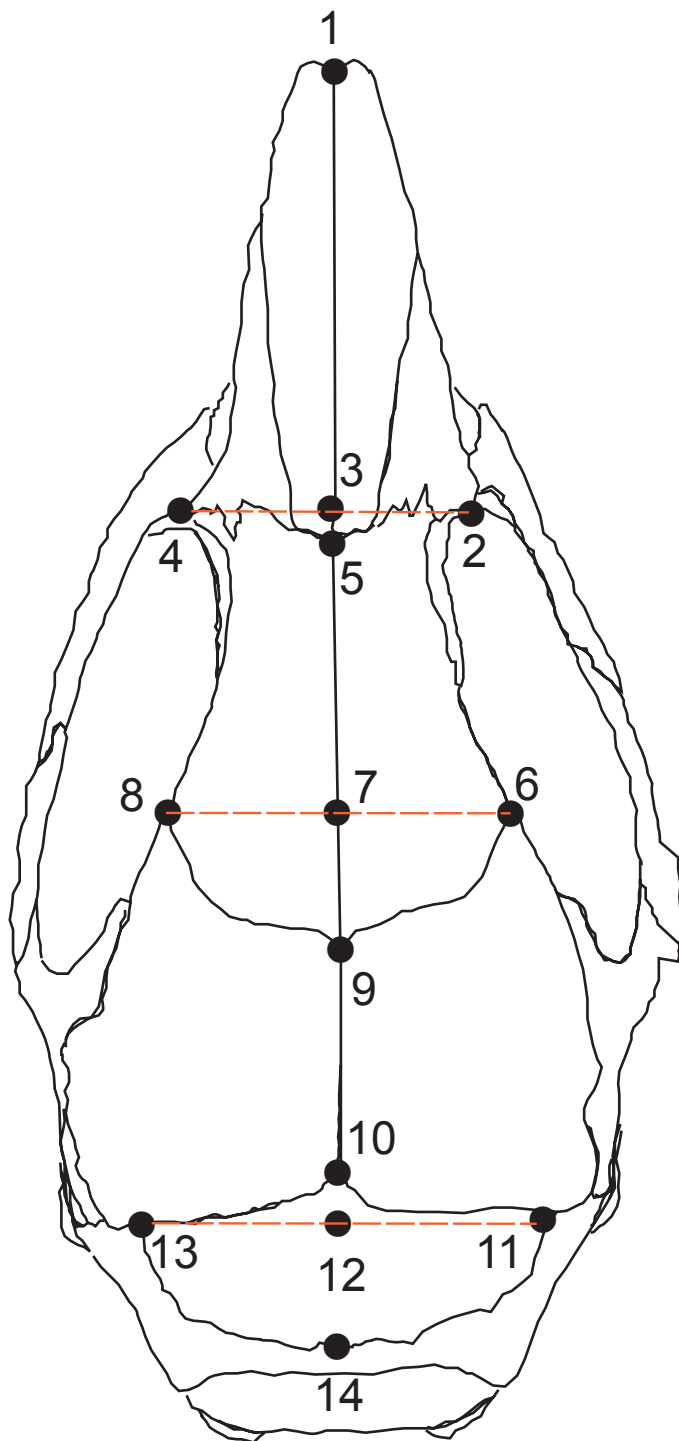

1. Distal tip of the median line
2. Right anterolateral corner of the frontal bone
3. Cross point between the median line and the line which connects left and right anterolateral corner of the frontal bone
4. Left anterolateral corner of the frontal bone
5. Posterior tip of the nasal bone
6. Anterolateral tip of the right parietal bone
7. Cross point between the median line and the line which connects both anterolateral tip of the left and right parietal bone
8. Anterolateral tip of the left parietal bone
9. Posterior tip of the frontal bone
10. Anterior tip of the interparietal bone
11. Right anterolateral tip of the interparietal bone
12. Cross point between the median line and the line which connects left and right anterolateral tip of the interparietal bone
13. Left anterolateral tip of the interparietal bone
14. Posterior tip of the interparietal bone