Tongue wound

Wound, complete re-epithelialization



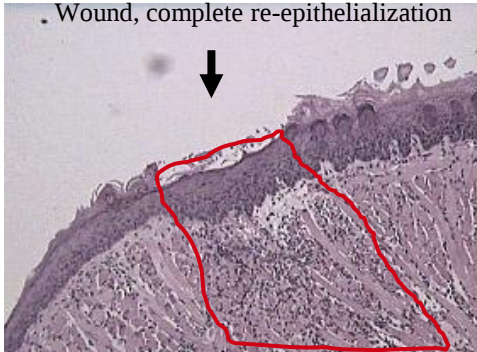

Skin wound

Wound, incomplete re-epithelialization

