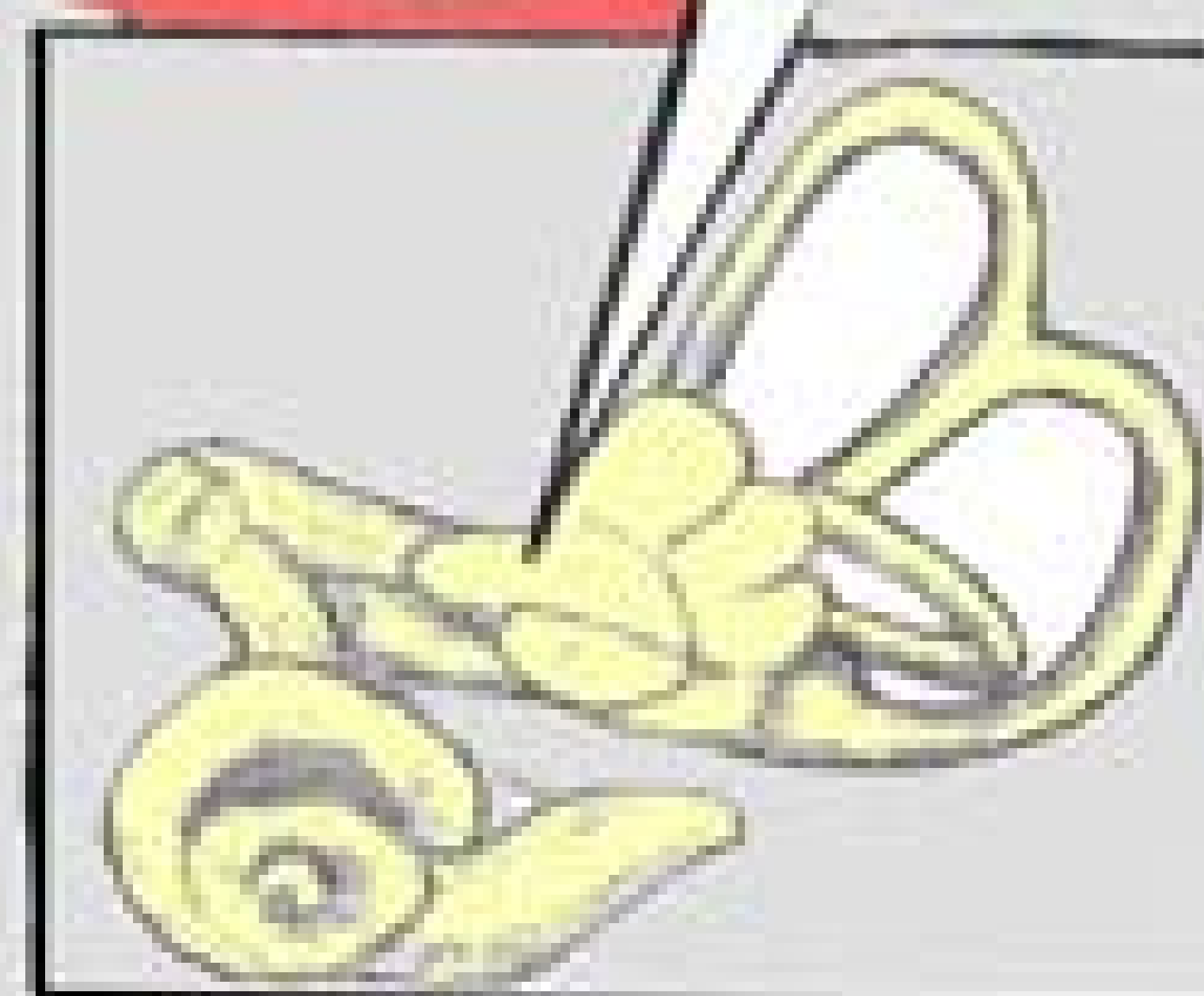
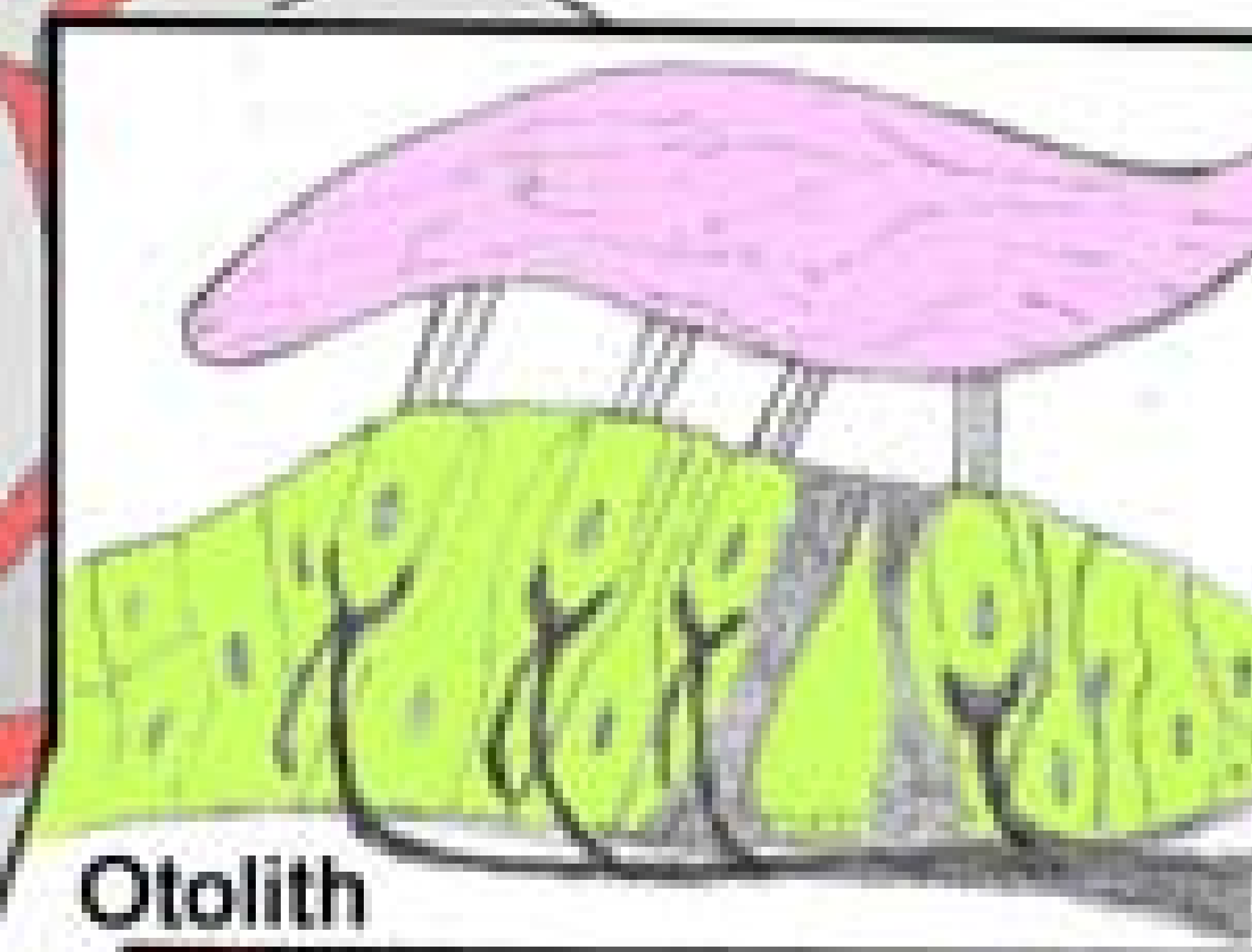
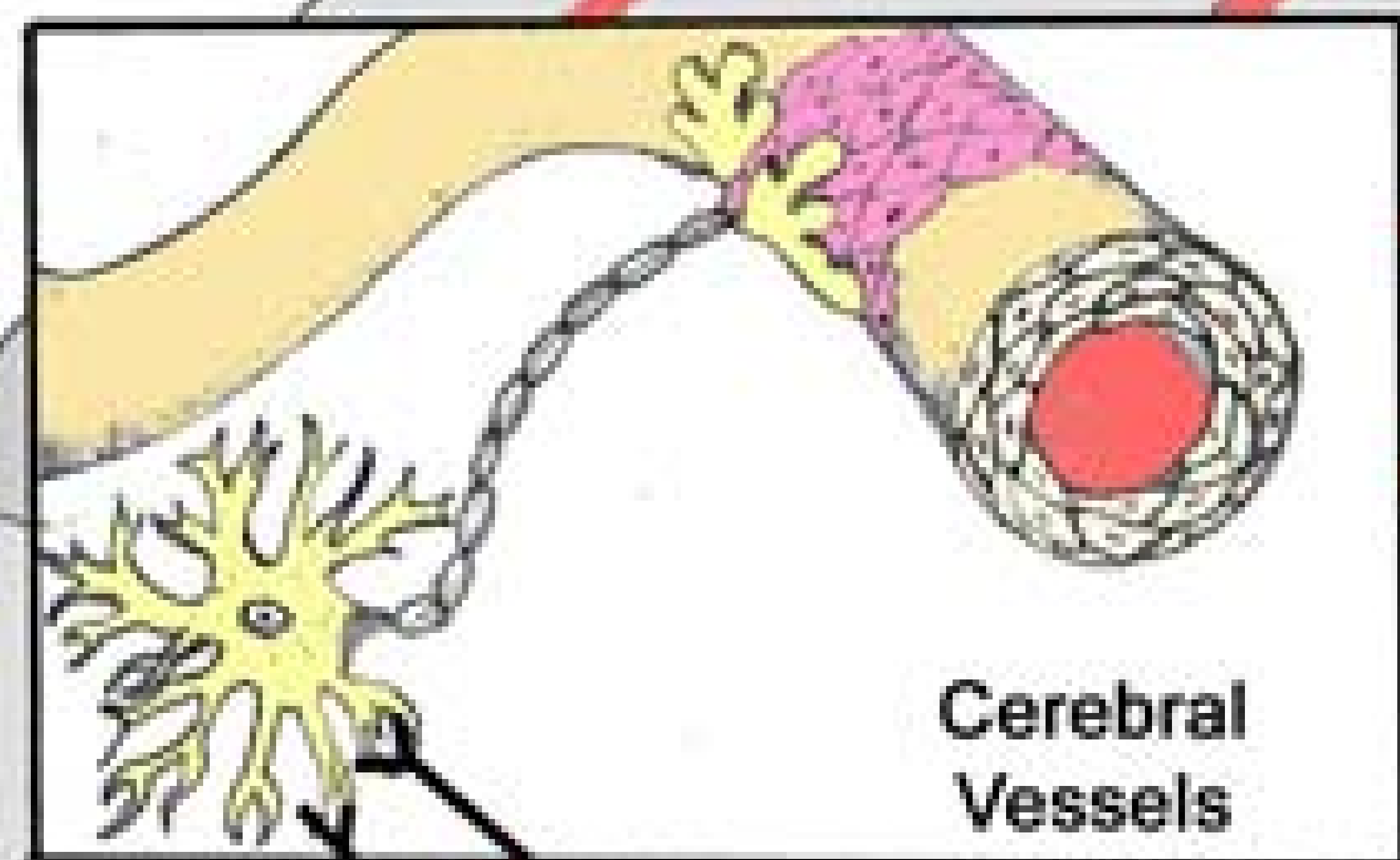
-   Vestibular Nuclei
-   Nucleus Tractus Solitarius
-   Rostral Ventrolateral Medulla
-   Fastigial Nucleus
-   Pterygopalatine Ganglion