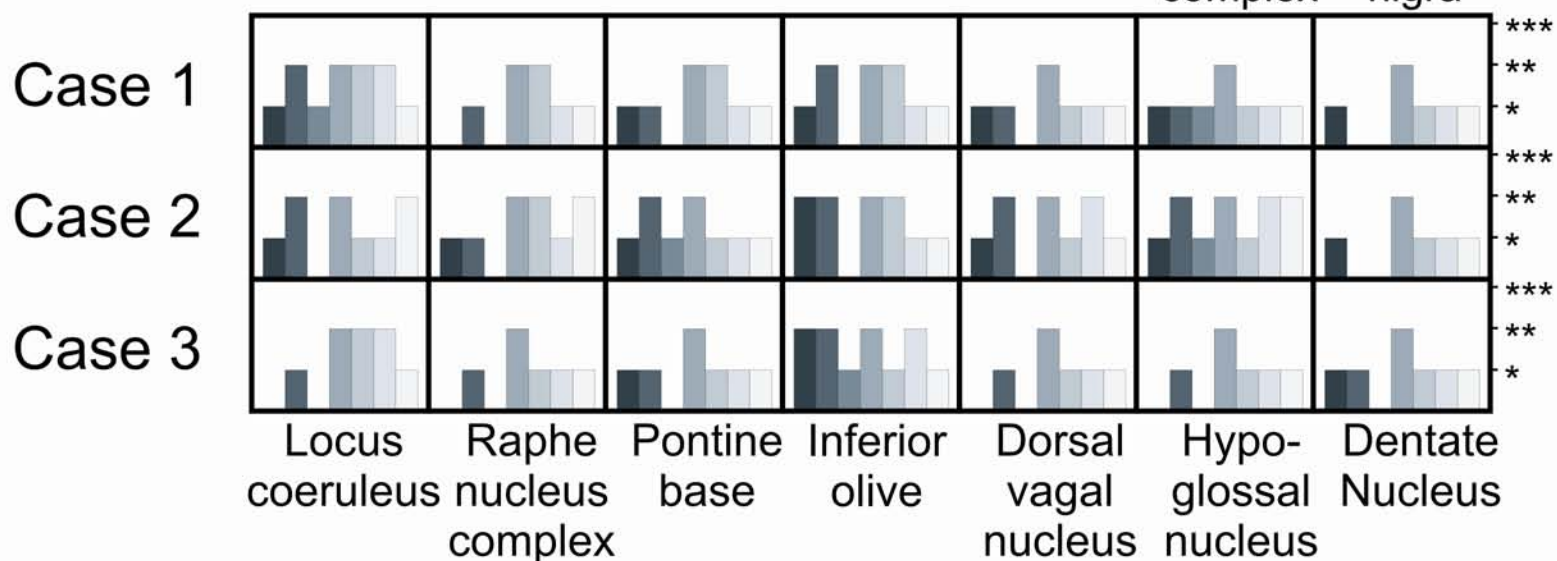
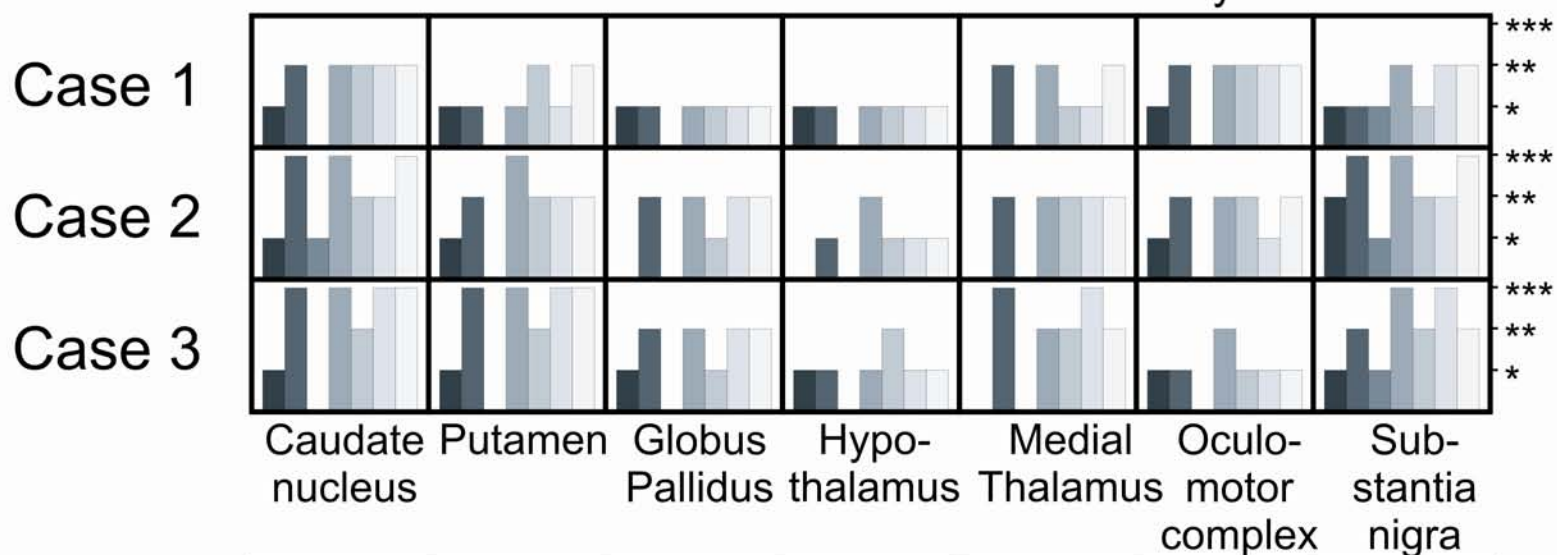
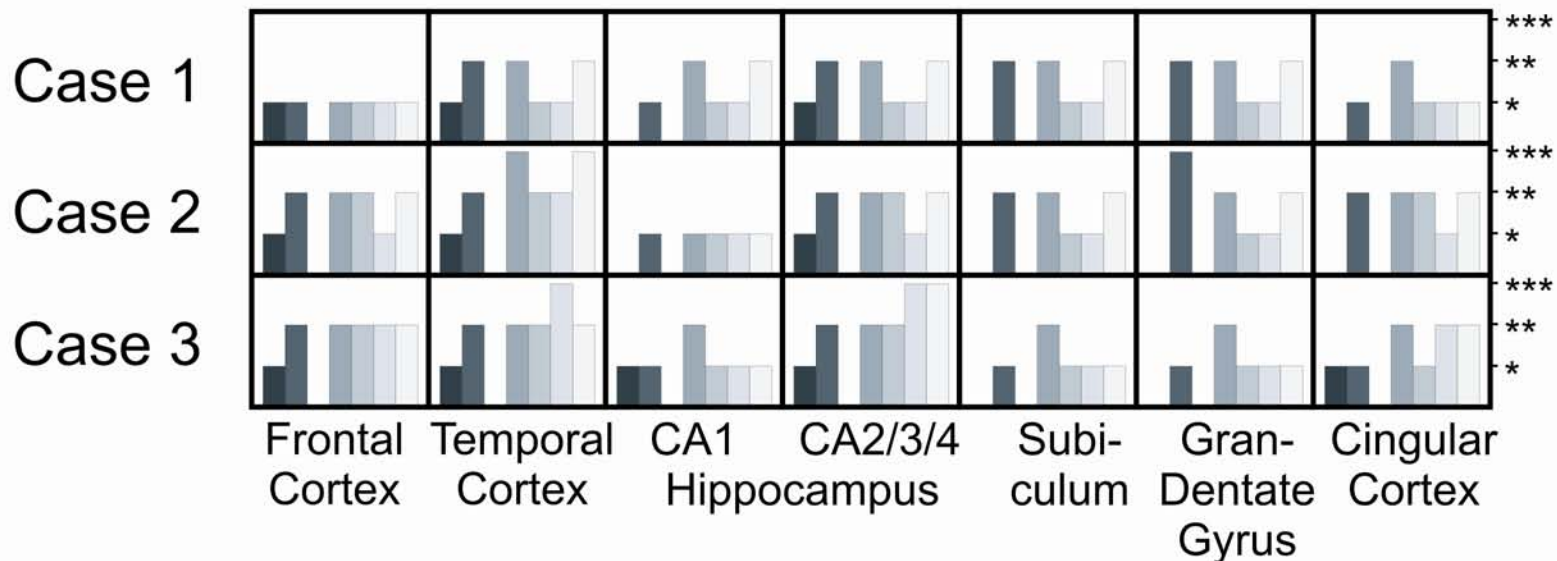




Gliosis/Neuronal loss    NCI Skein-like    Glial inclusions    Synaptic/Minifibrils  
 NCI Compact    NC "diffuse granular"    Neurites