

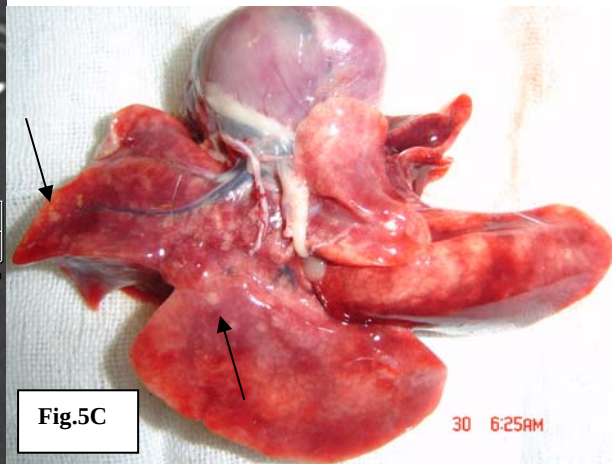
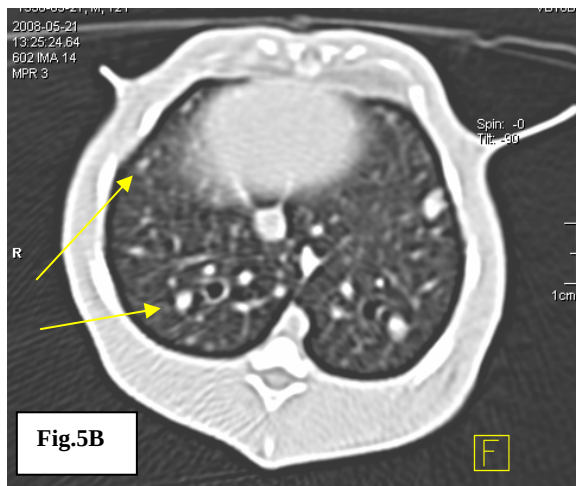


FIG 6. CT film of the rabbit PC model of gastric cancer showed cancerous “omentum cake” in the abdominal scan 3 weeks after injection of VX2 carcinoma cells into the submucosal layer of rabbit stomach (Fig 5A), and pulmonary metastatic nodules 4 weeks after inoculation (5B), which were confirmed by gross pathology showing white metastases scattered throughout the lungs (5C).

