a) Lower Trapezius



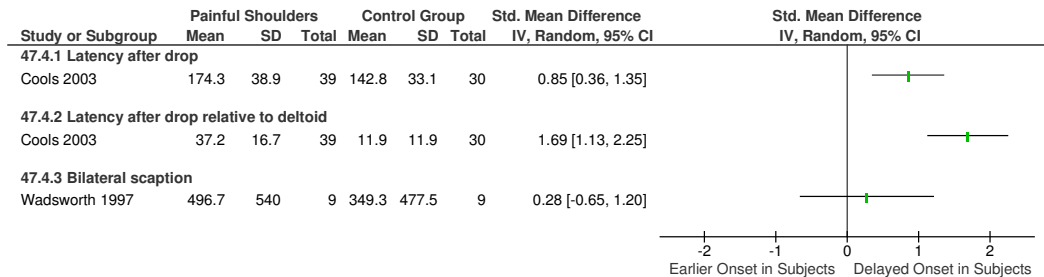

b) Upper Trapezius



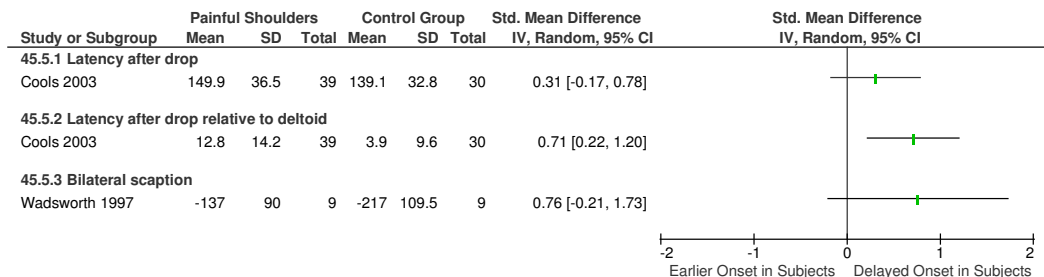

c) Middle Trapezius



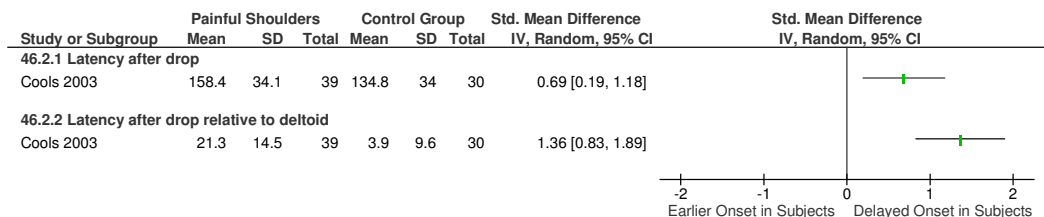

d) Serratus Anterior



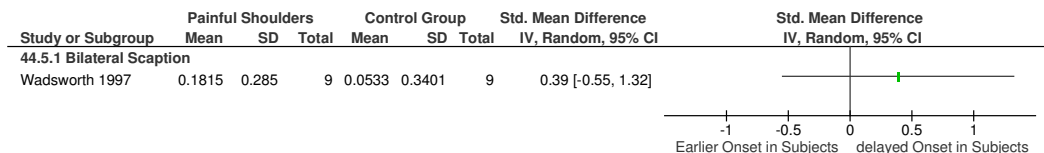

e) Middle Deltoid

