Scapular posterior-anterior tilt



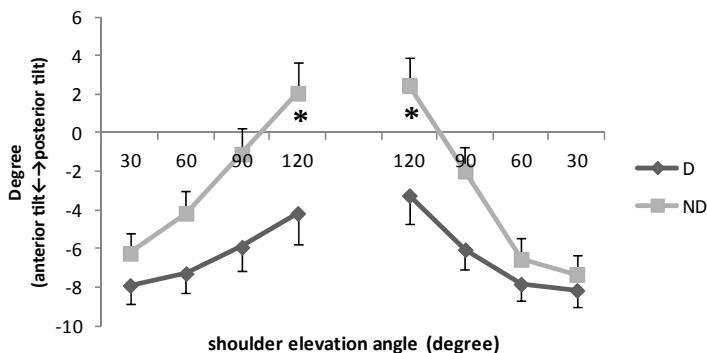

Dominant scapular posterior-anterior tilt



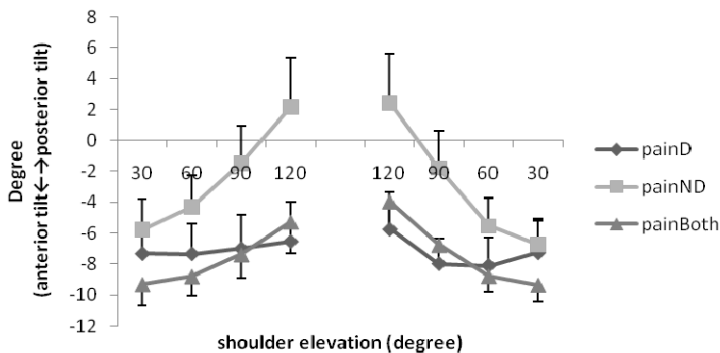

Non-dominant scapular posterior-anterior tilt

