Scapular upward-downward rotation



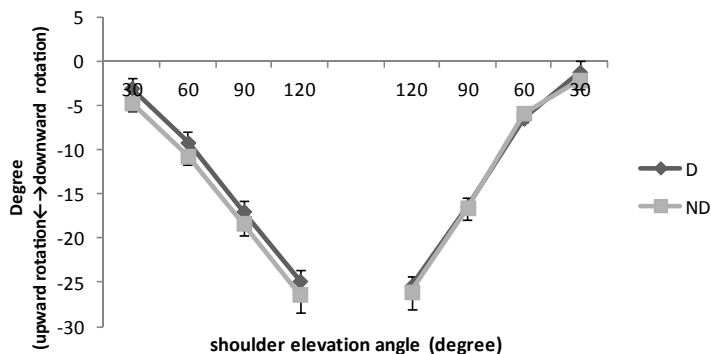

A.

Dominant scapular upward-downward rotation



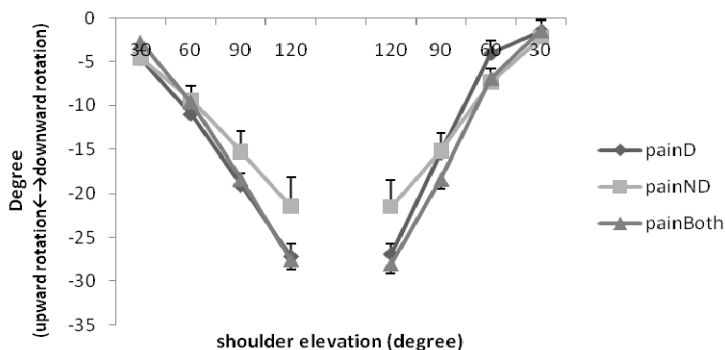

B.

Non-dominant scapular upward-downward rotation



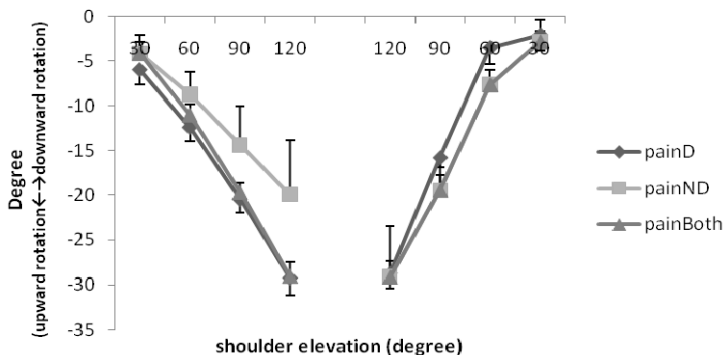

C.