Navigation
icons

Peripheral blood film:



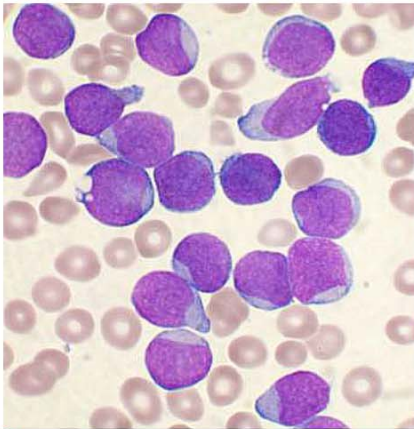

Lymphoblasts

Indistinct
nucleoli

Scant agranular
cytoplasm

“Roll over” box indicated
by blue outline
highlighting selected
part of the peripheral
blood film

Page
number

Breadcrumb
(navigation)