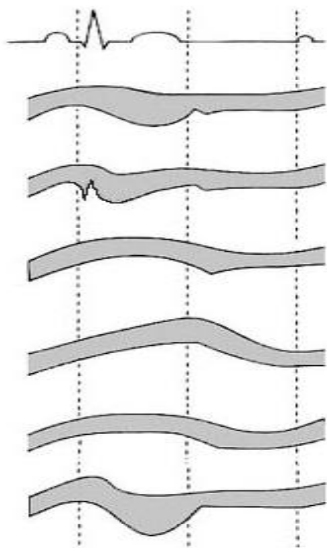




Normal

LBBB, WPW type B, RV Pacemaker

Right ventricular volume overload

Post-surgery

Constrictive pericarditis

Left ventricular volume overload