Peak E/E'

Peak B-lines

normal



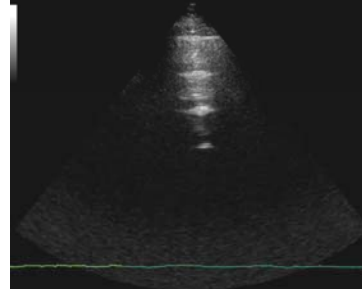

no congestion

elevated



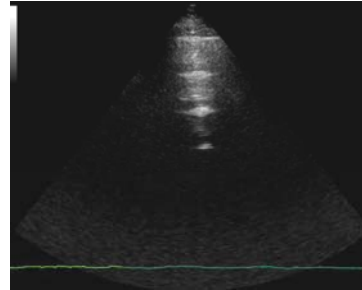

hemodynamic
congestion

elevated



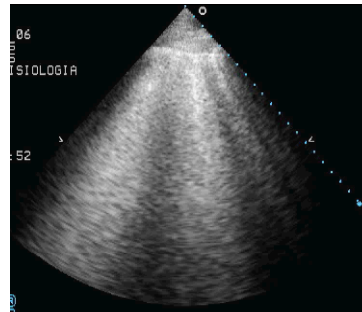

pulmonary
congestion