A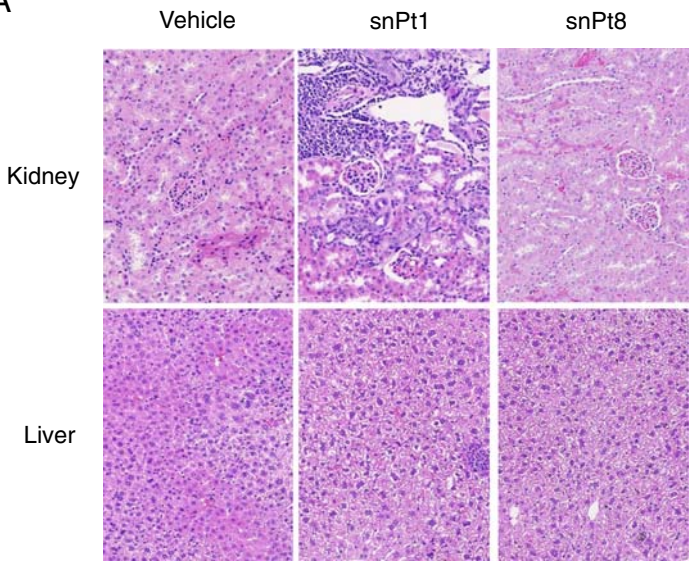 **B**

	Vehicle	snPt1	snPt8
mg/kg	0	10	10
Urinary cast	0	3	0
Necrosis of tubular epithelial cell	1	1	1
Tubular atrophy	0	3	0
Inflammatory cell infiltration	0	3	0

Grade 0:none 1:slight, 2:mild, 3:moderate, 4:severe