A

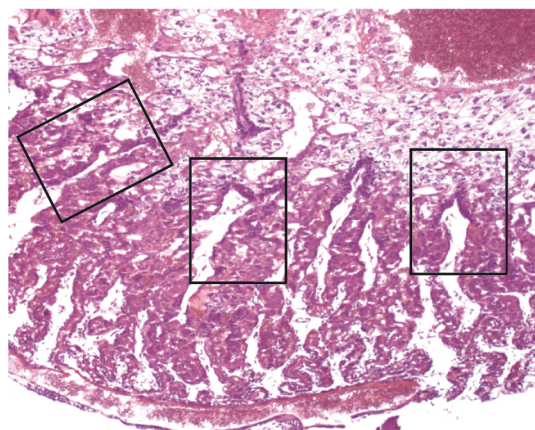

maternal decidua
junctional zone
placental lobe

**B**

HES staining

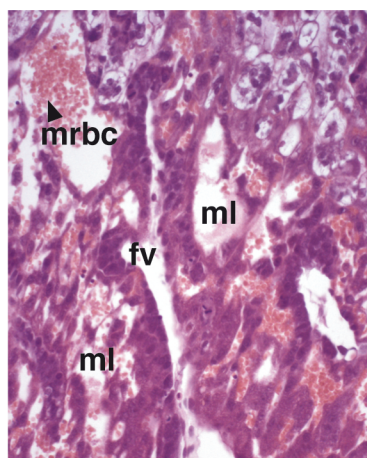

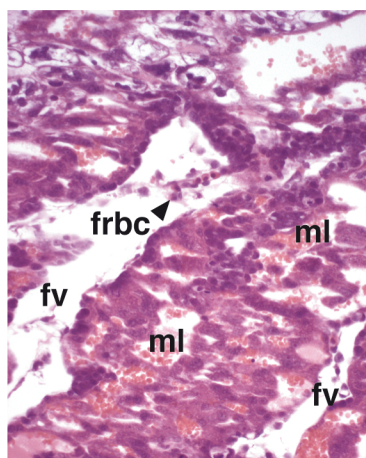

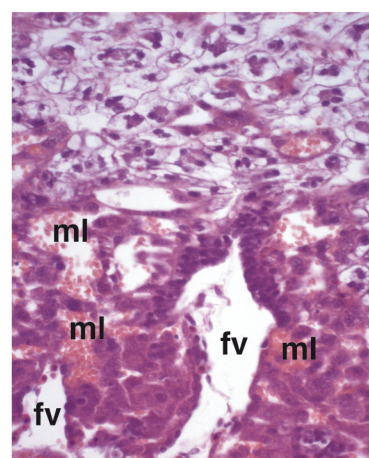

**C**

antisense probe



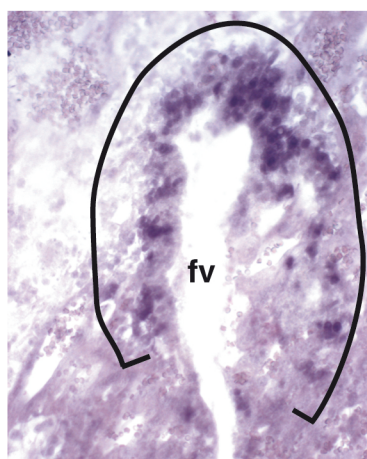

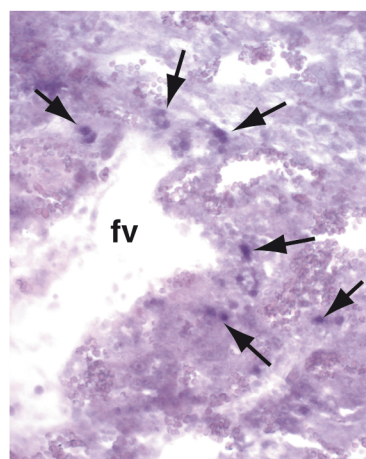

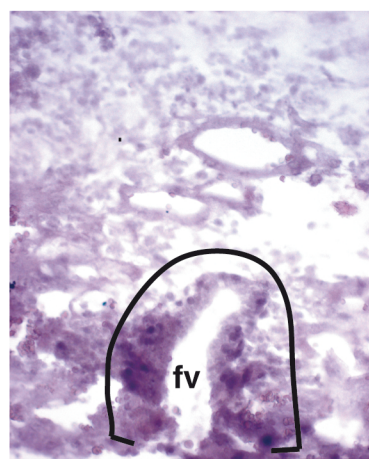

sense probe

