↑ anterior



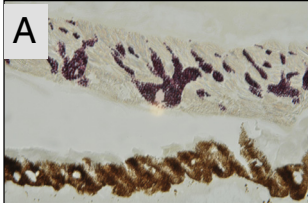

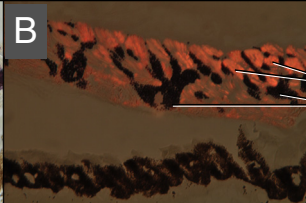

Outer mesothelium +
connective tissue

Stratum argenteum

Iridophores

Interdigitating melanophore

Black pigment layer

Inner epithelium



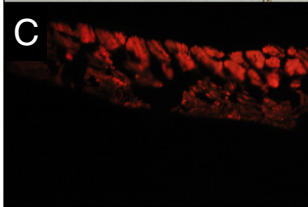

100 μ m