anterior ↑



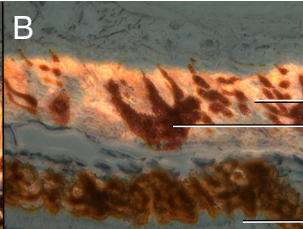

Outer mesothelium + connective tissue

Stratum argenteum

Iridophores

Interdigitating melanophore

Black pigment layer

Inner epithelium

anterior ↑



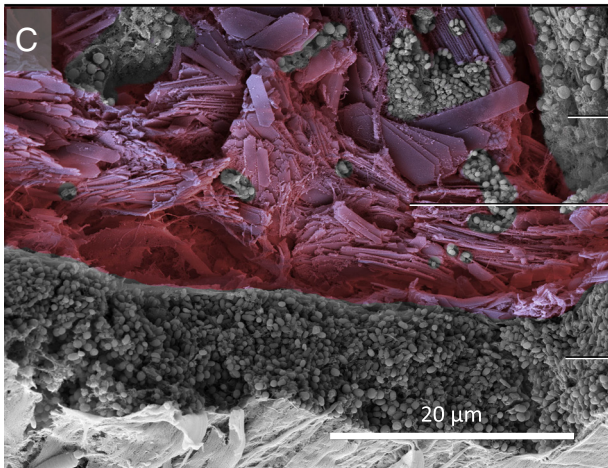

Stratum argenteum

Melanosomes
(from melanophores
in chromatophore units)

Guanine crystals
(from iridophores)

Black pigment layer

Melanosomes
(from melanophores in
black pigment layer)

Inner epithelium