

Histological examination of human lung tissue

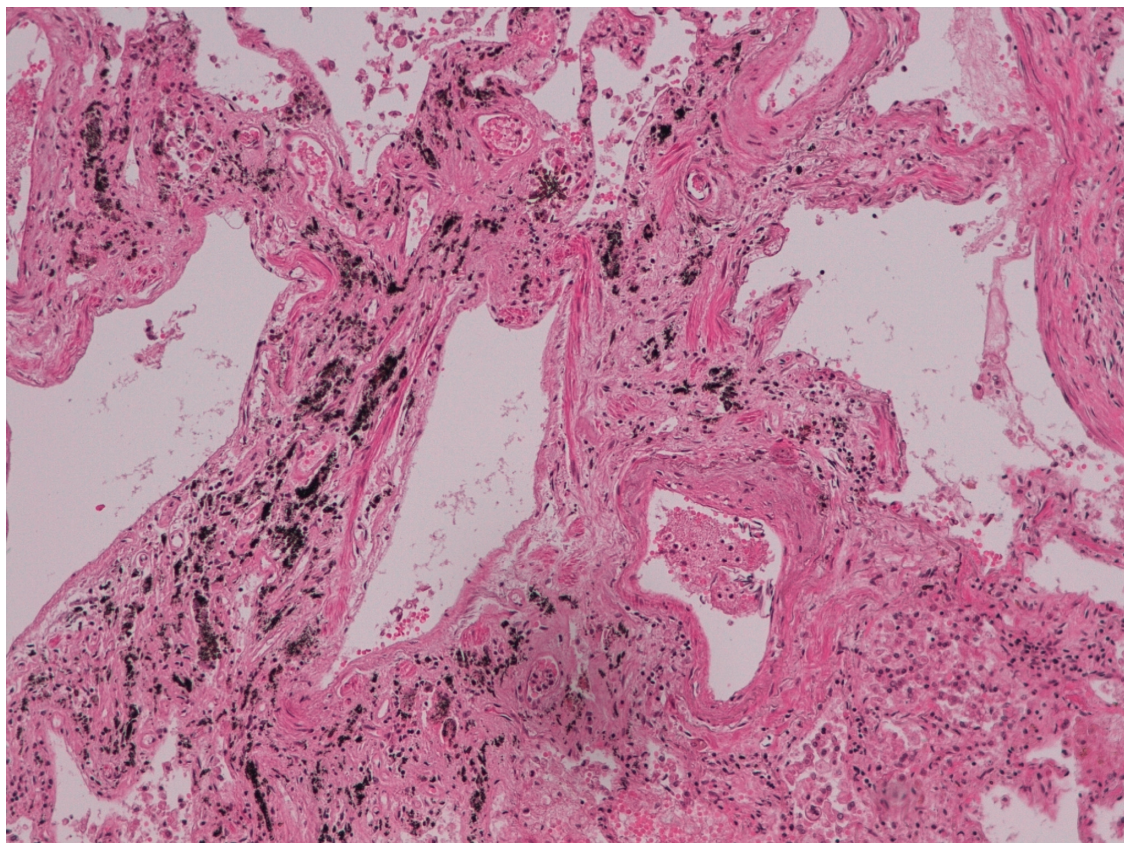

Figure A1: Tissue section.

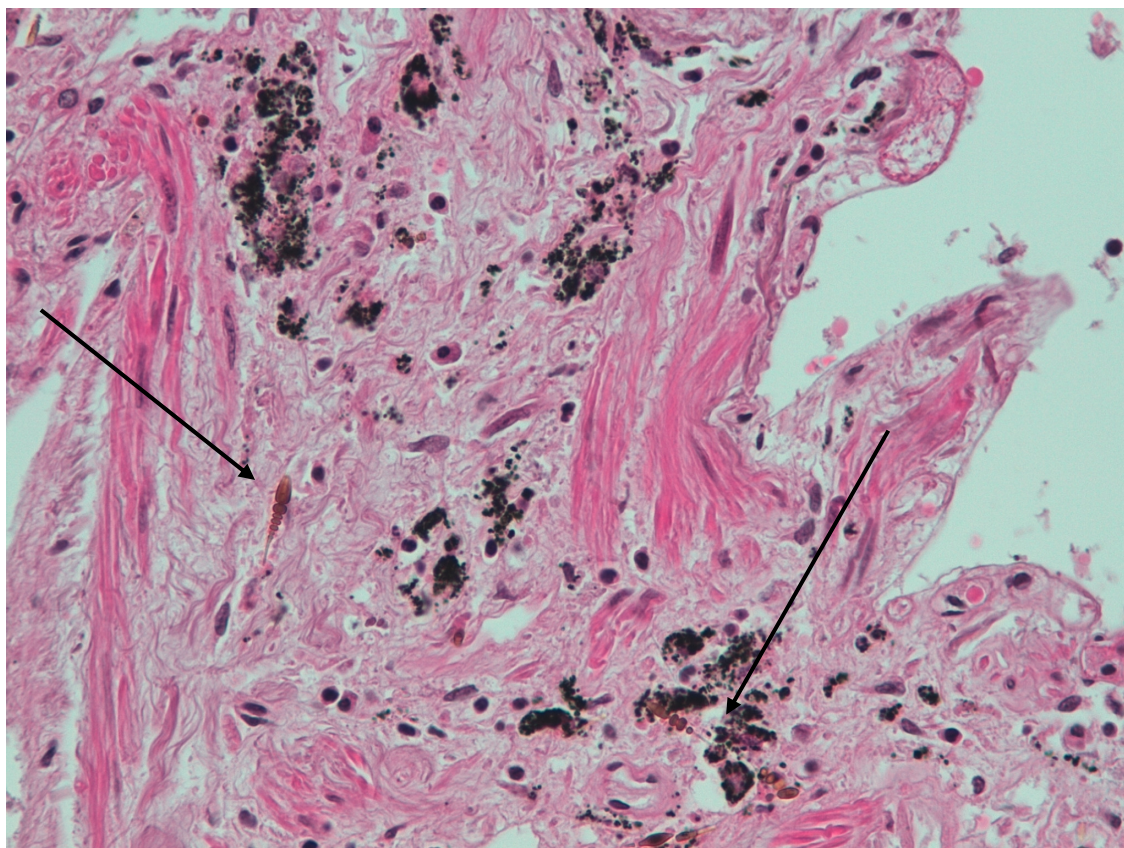

Figure A2. Tissue section at higher magnification; arrows indicate asbestos bodies.