MRI Central zone Growth Plate deficiencies



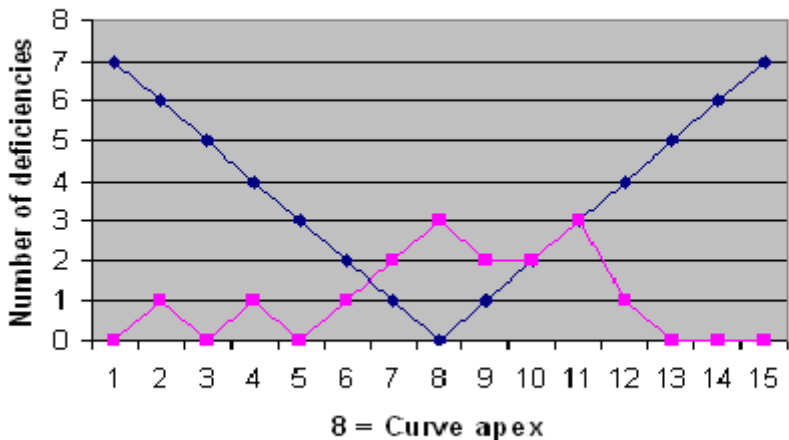

1 = cephalad end of scoliosis curve. 15 = caudal end of scoliosis curve.
Number of vertebral body growth plate deficiencies in pink colour.