Ipsilateral parotid gland



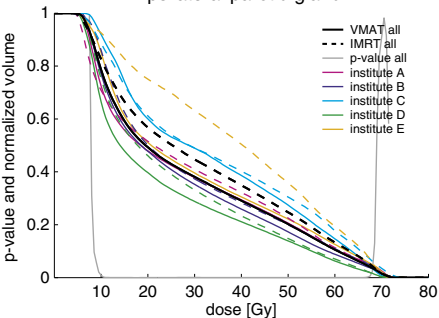

Contralateral parotid gland



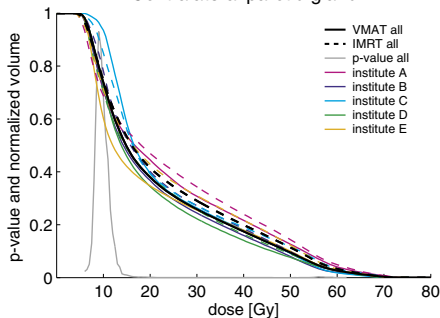

Contralateral submandibular gland



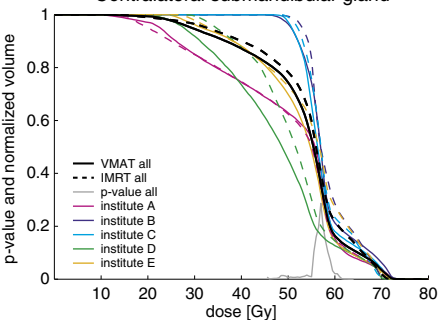

Spinal cord



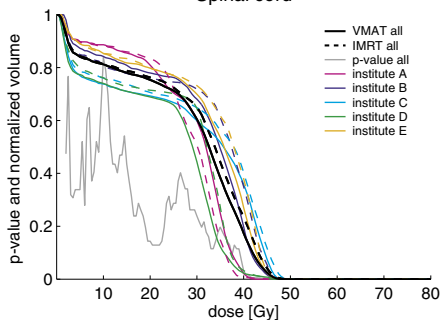

Larynx



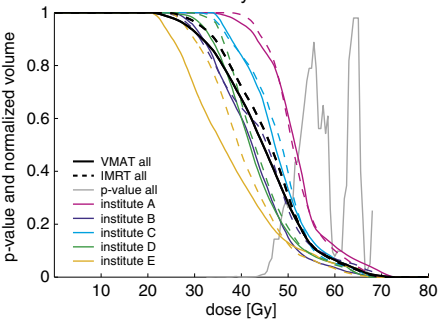

Oral cavity

