Control



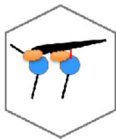

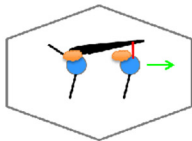

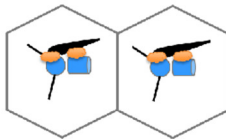

Basal body with post ciliary and transverse microtubules



Striated rootlet



Transition zone associated MKS3



Striated rootlet associated MKS3



Cortical ridge



Daughter basal body

MKS3
depleted

