A) Large densely distributed focal adhesions (αv) at the interface between uterine LE & placental trophoblast



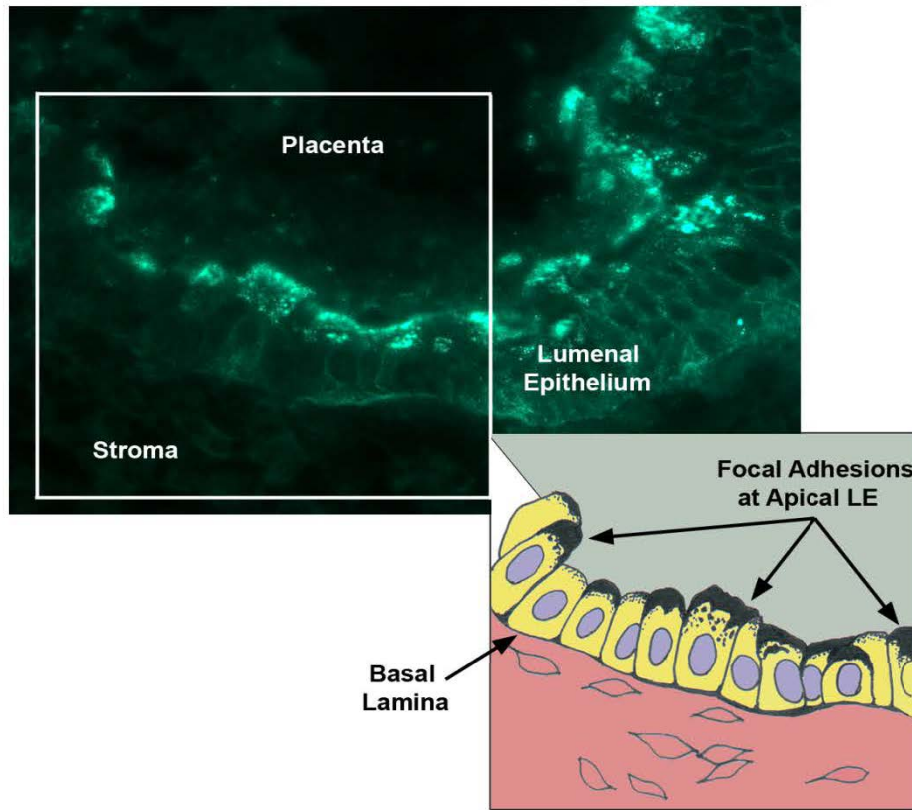

B) Numerous punctate focal adhesions between myofibroblasts in the uterine stroma



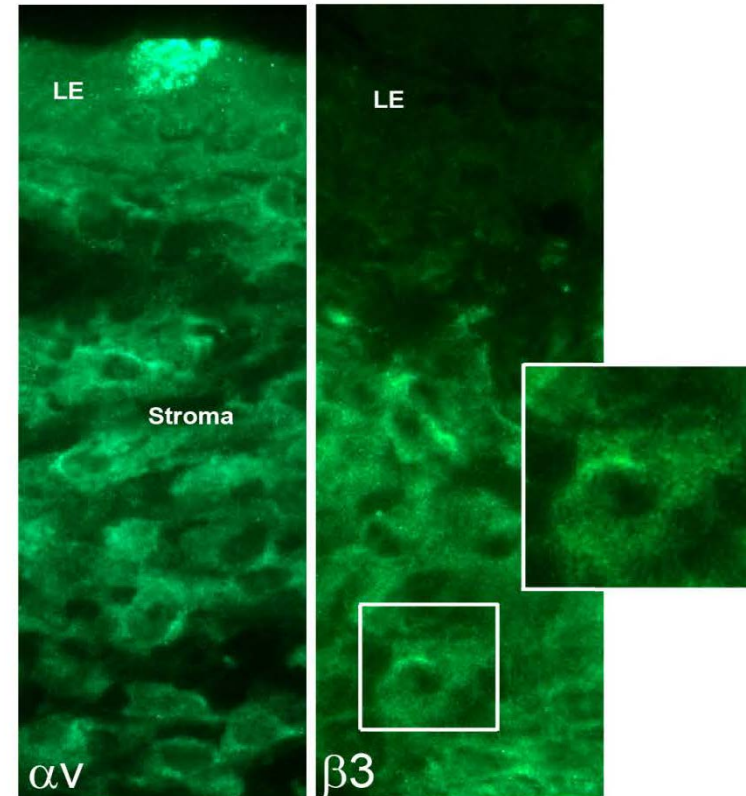

C) Highly ordered focal adhesions organized into linear strands in the myometrium

