

A

Dorsal subiculum

CAI

RSG

Lesioned

Intact

Lesioned

Intact

Lesioned

Intact

TG+
PBS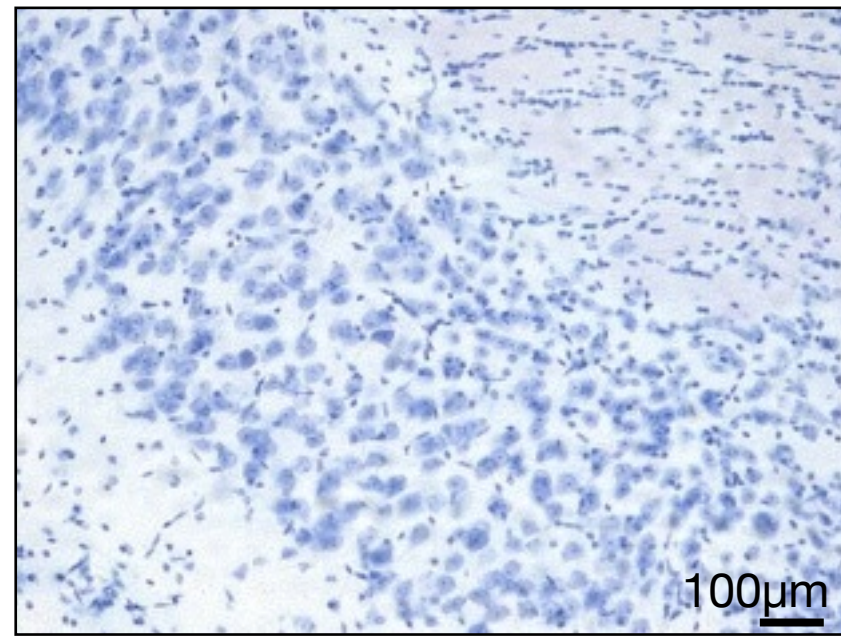 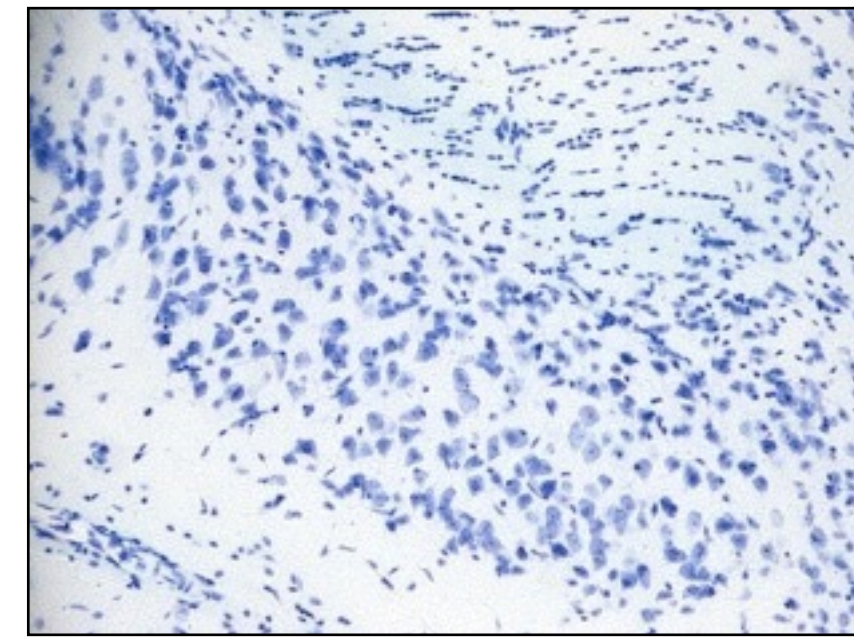 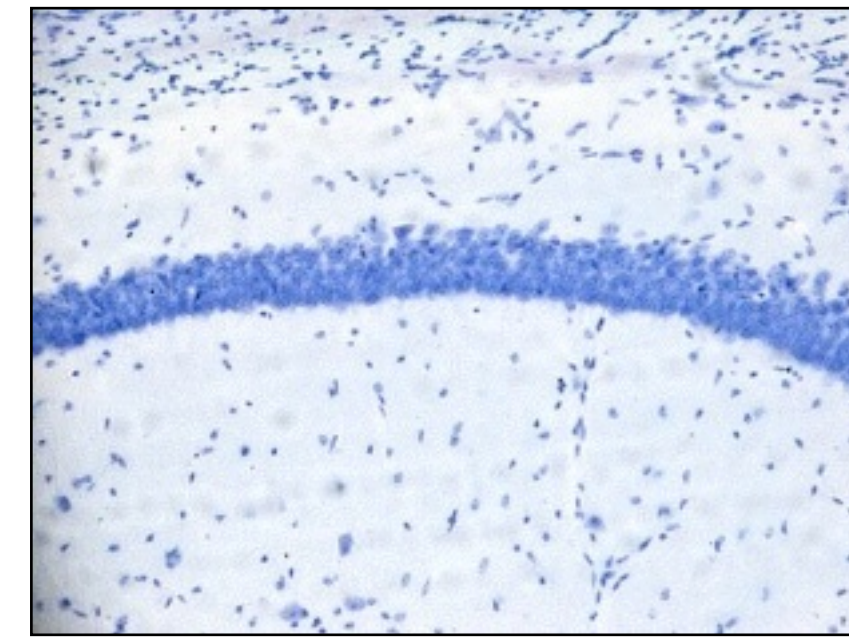 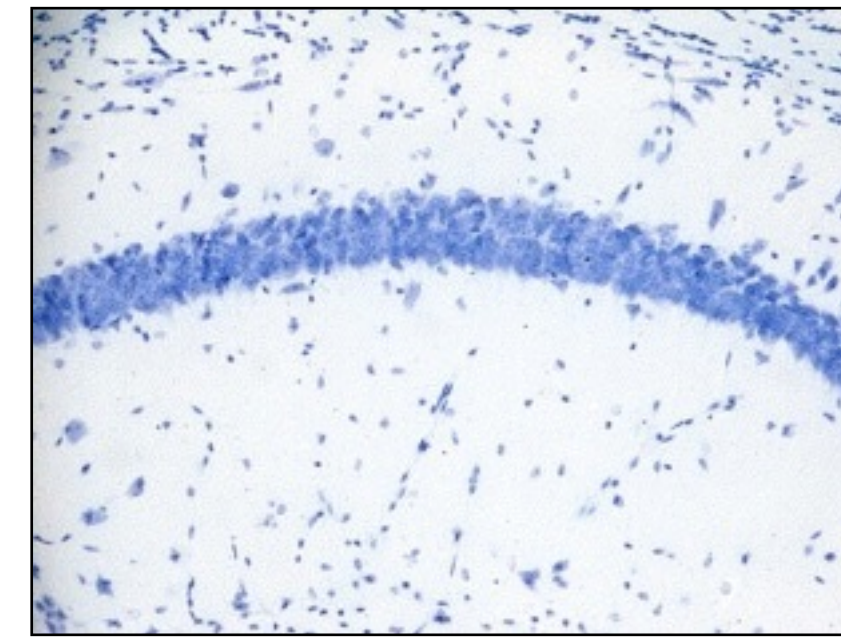 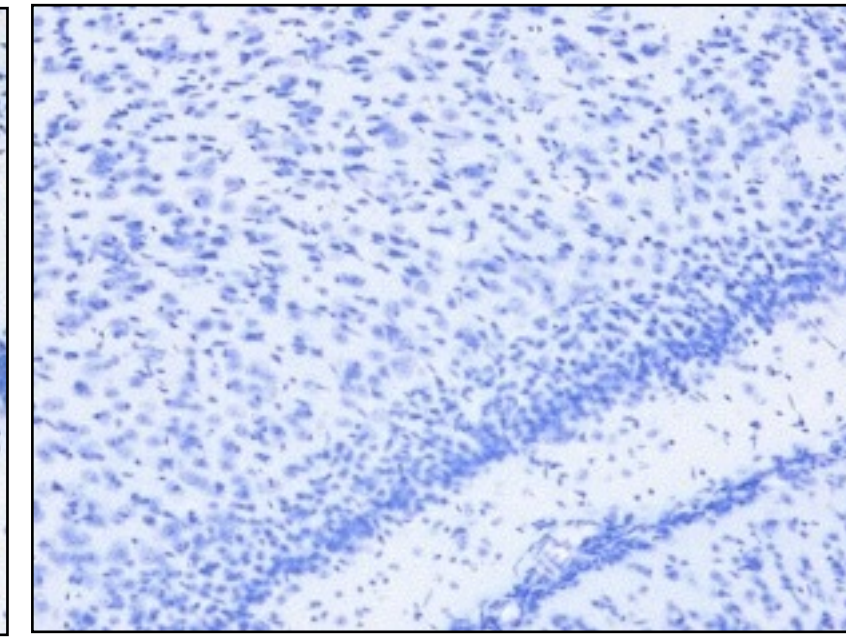 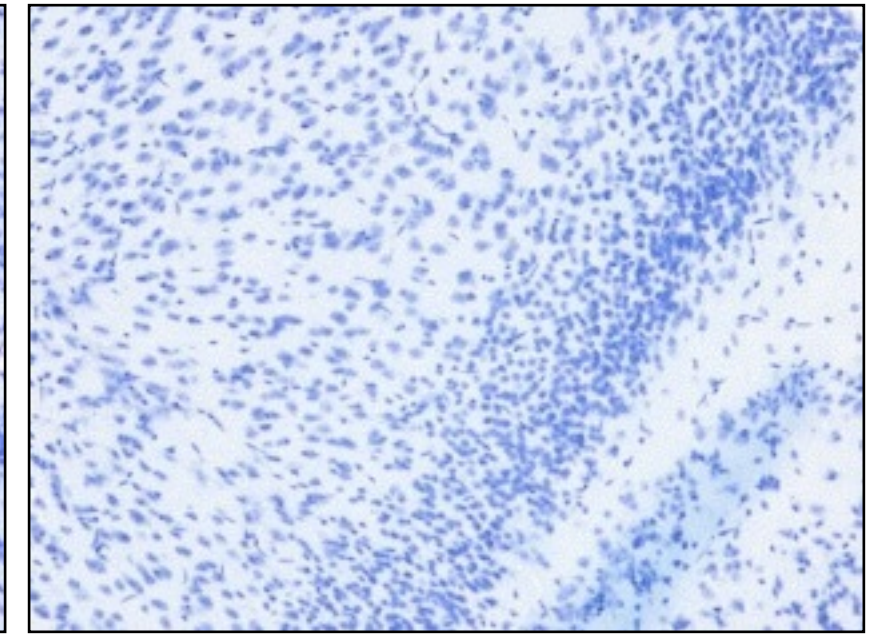 TG+
Ibo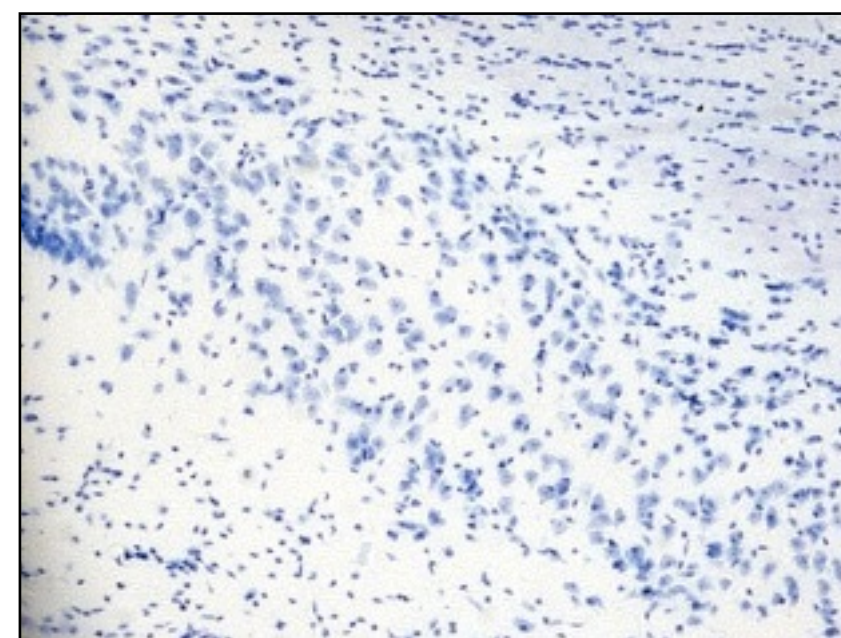 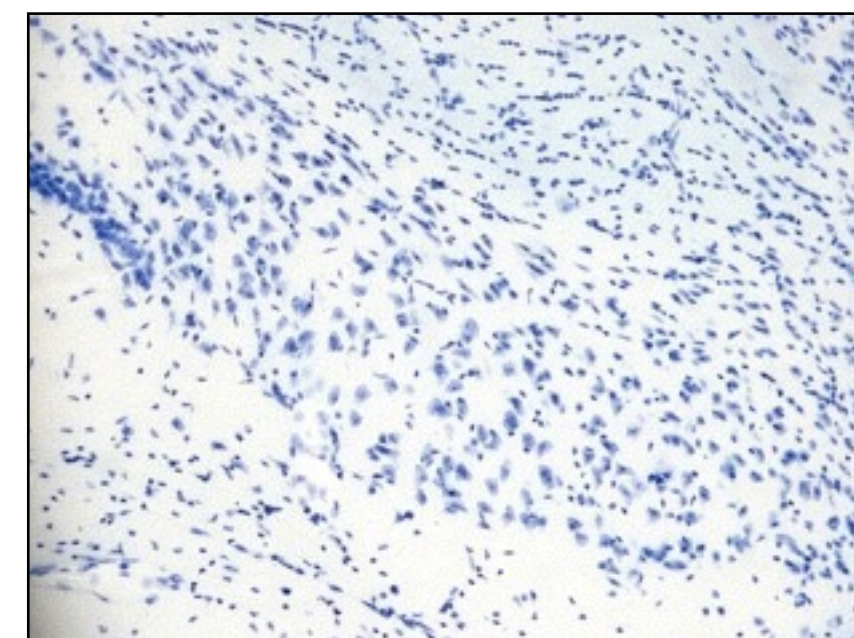 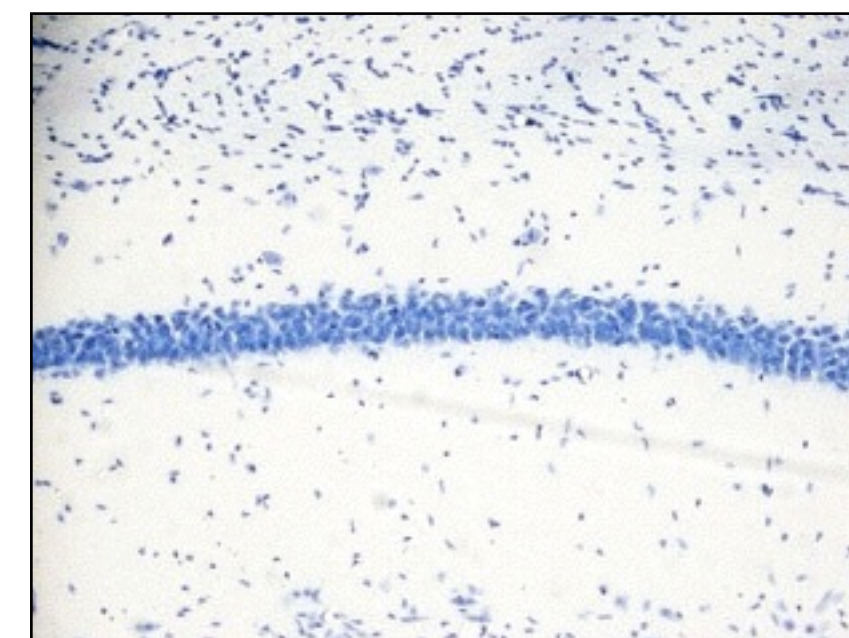 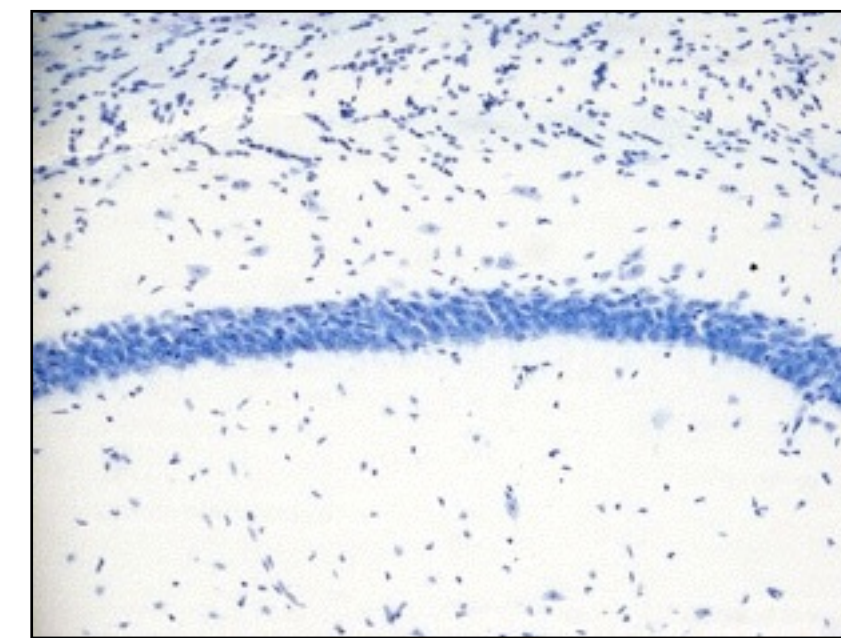 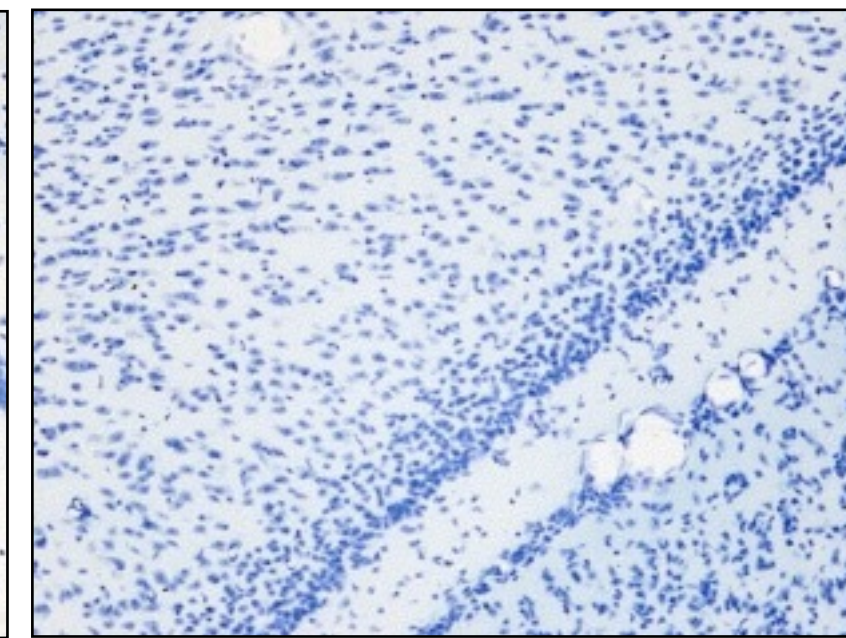 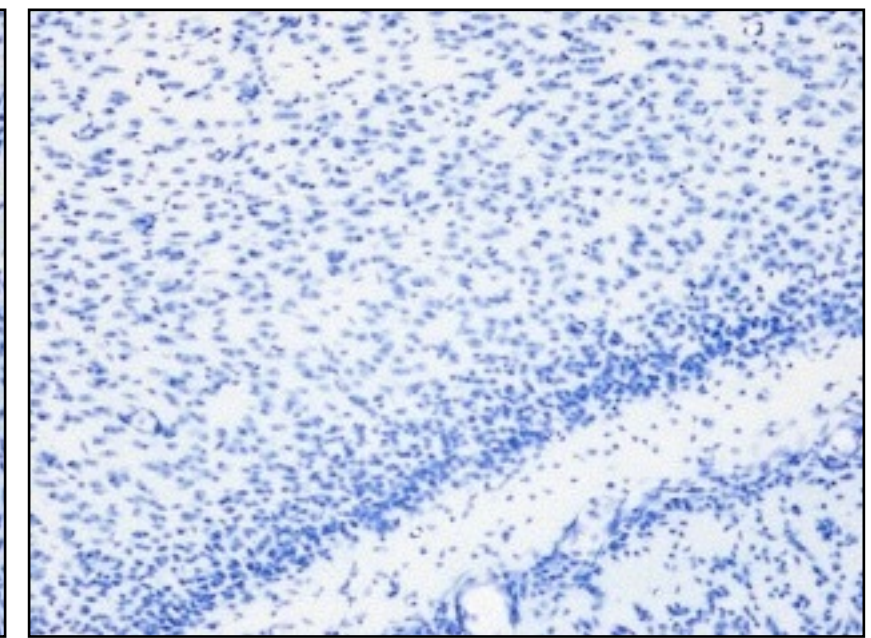 WT+
Ibo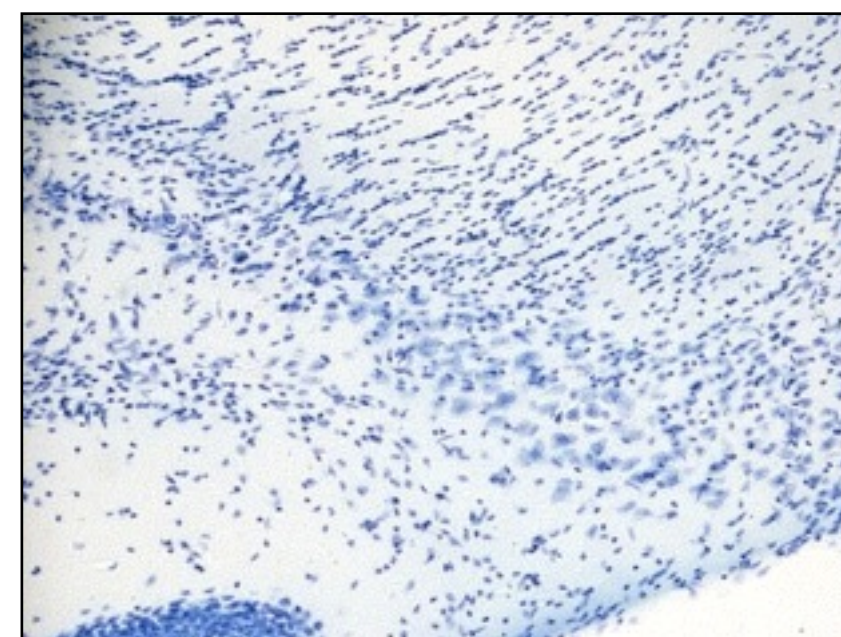 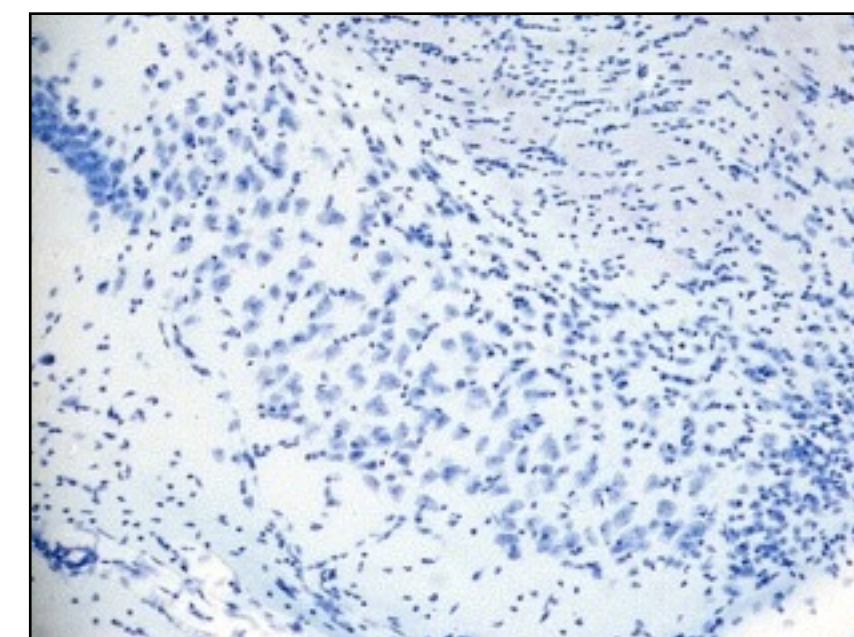 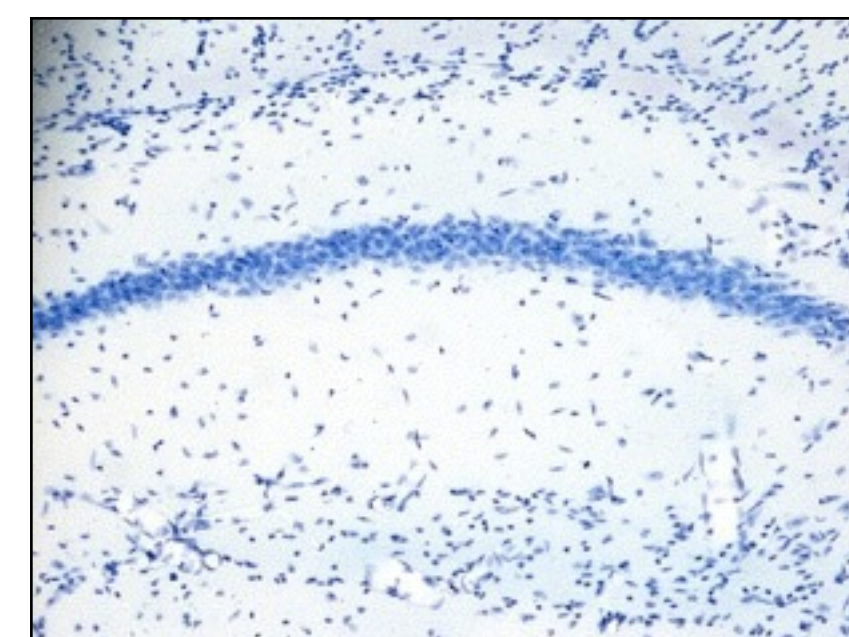 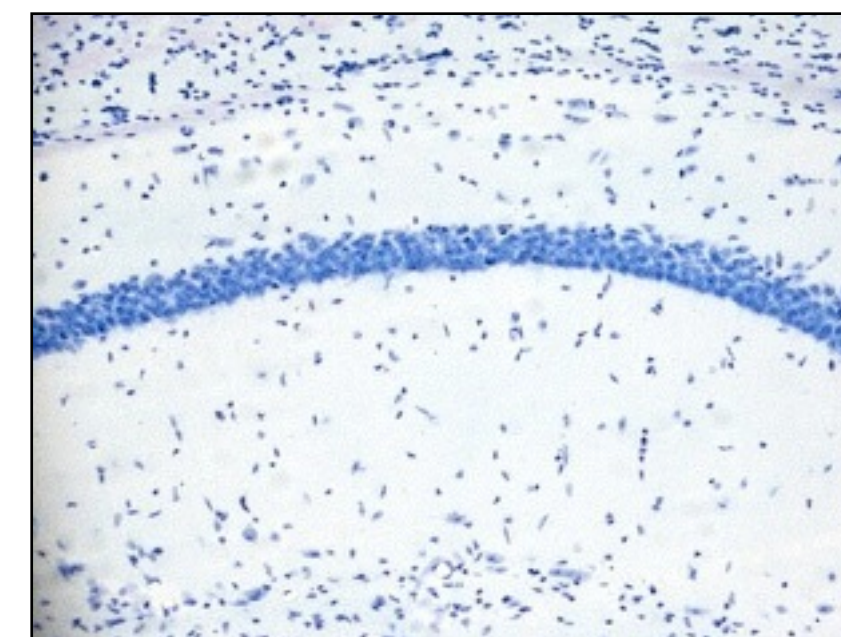 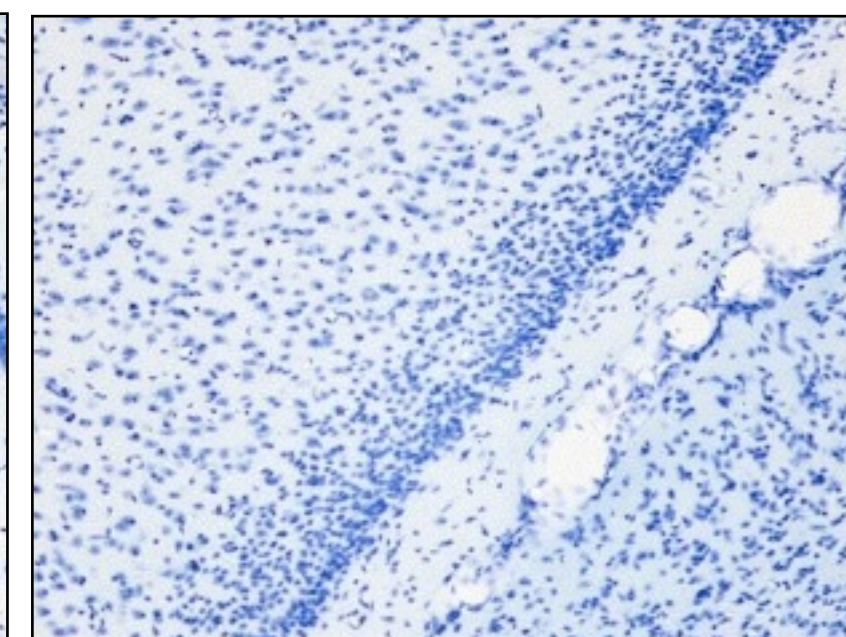 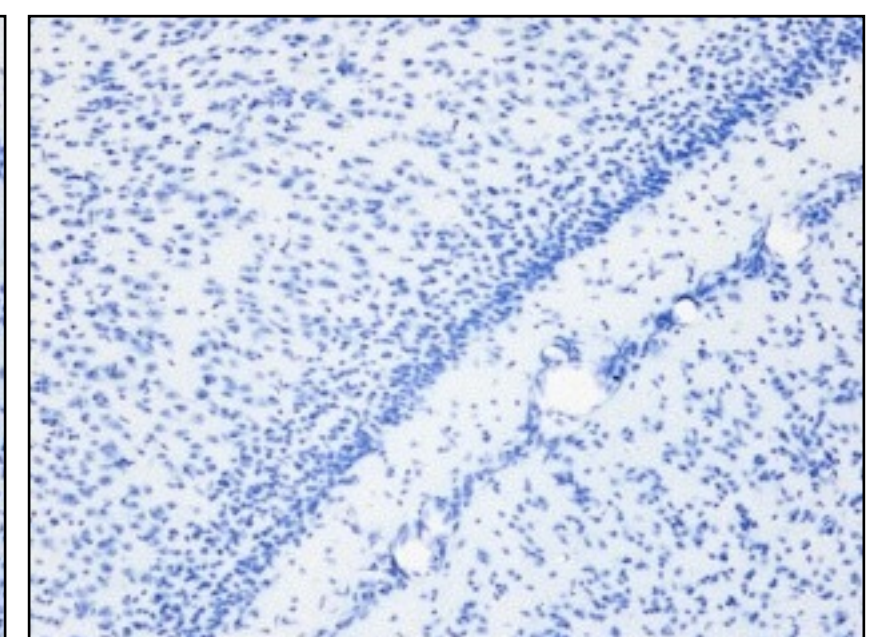 **B**

3 months dorsal subiculum



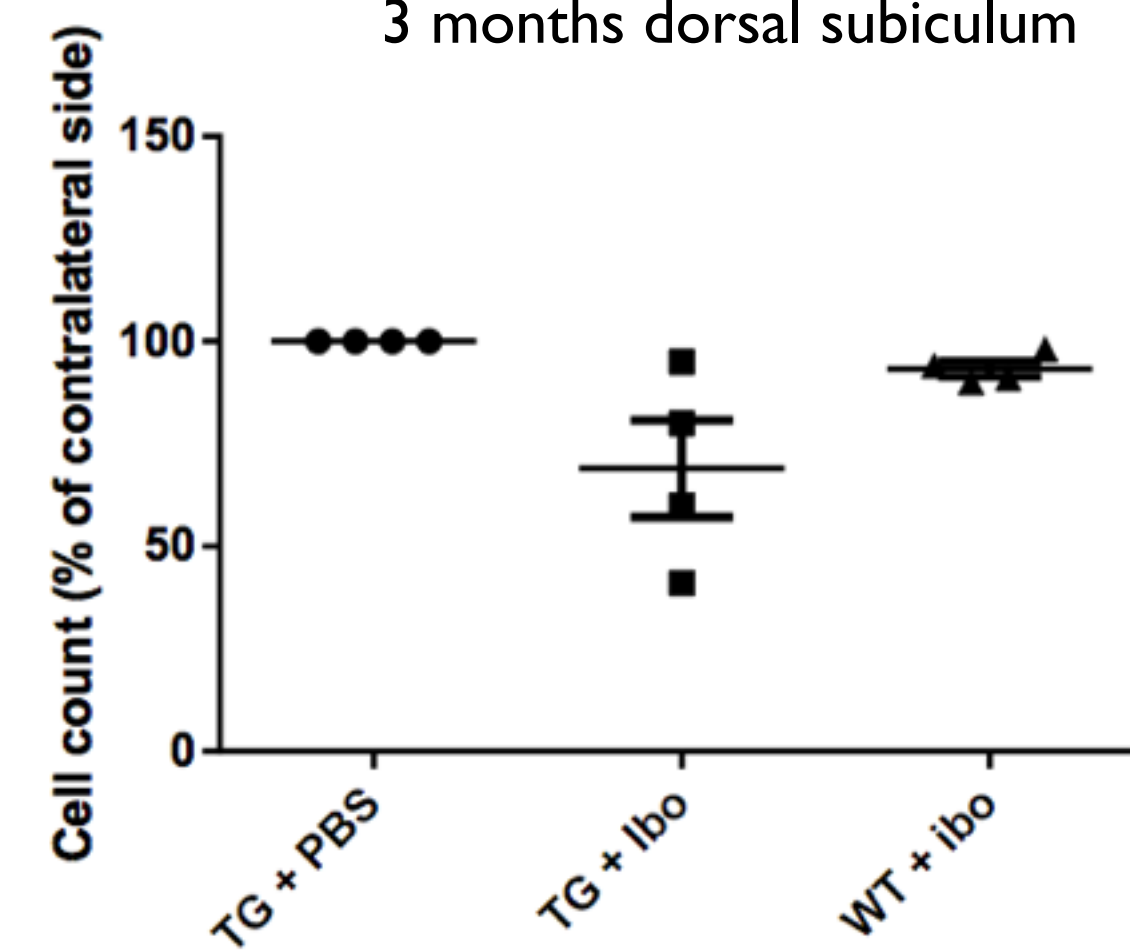

6 months dorsal subiculum



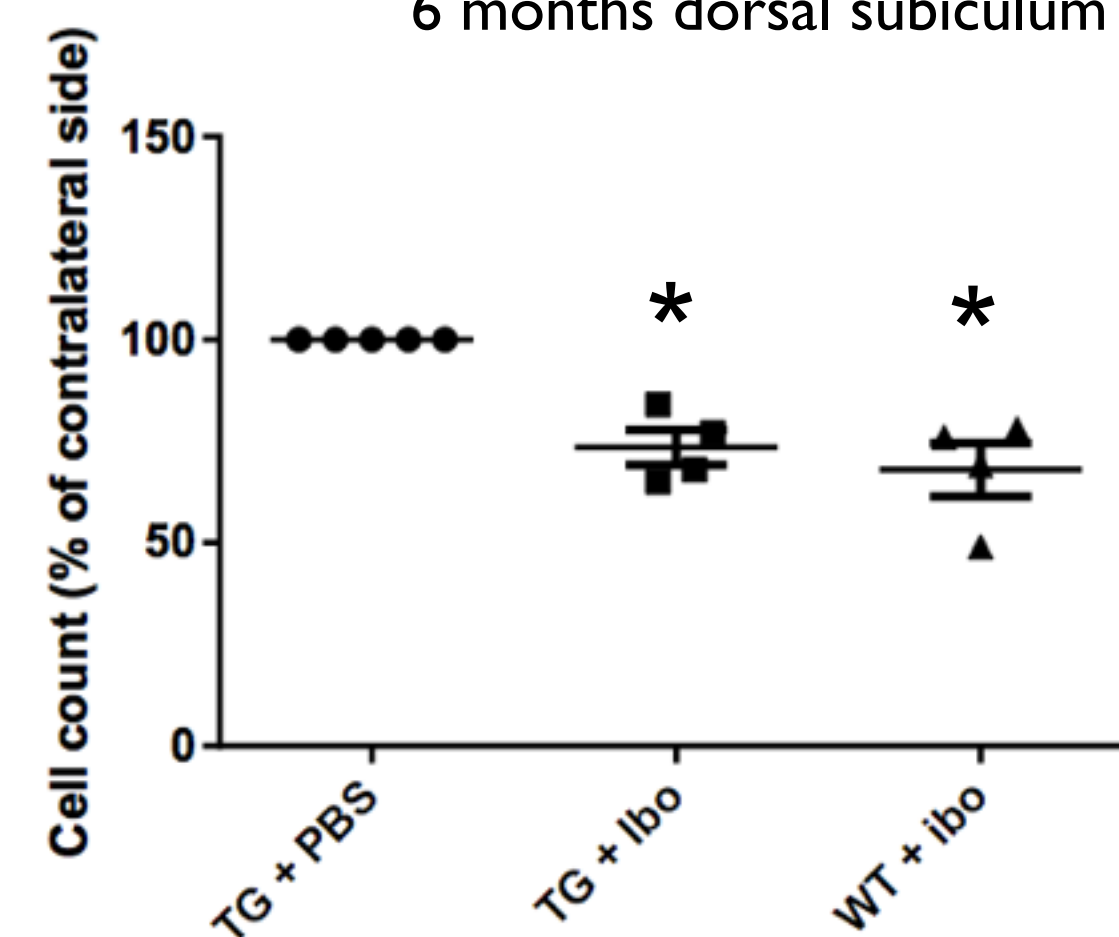

3 months CAI



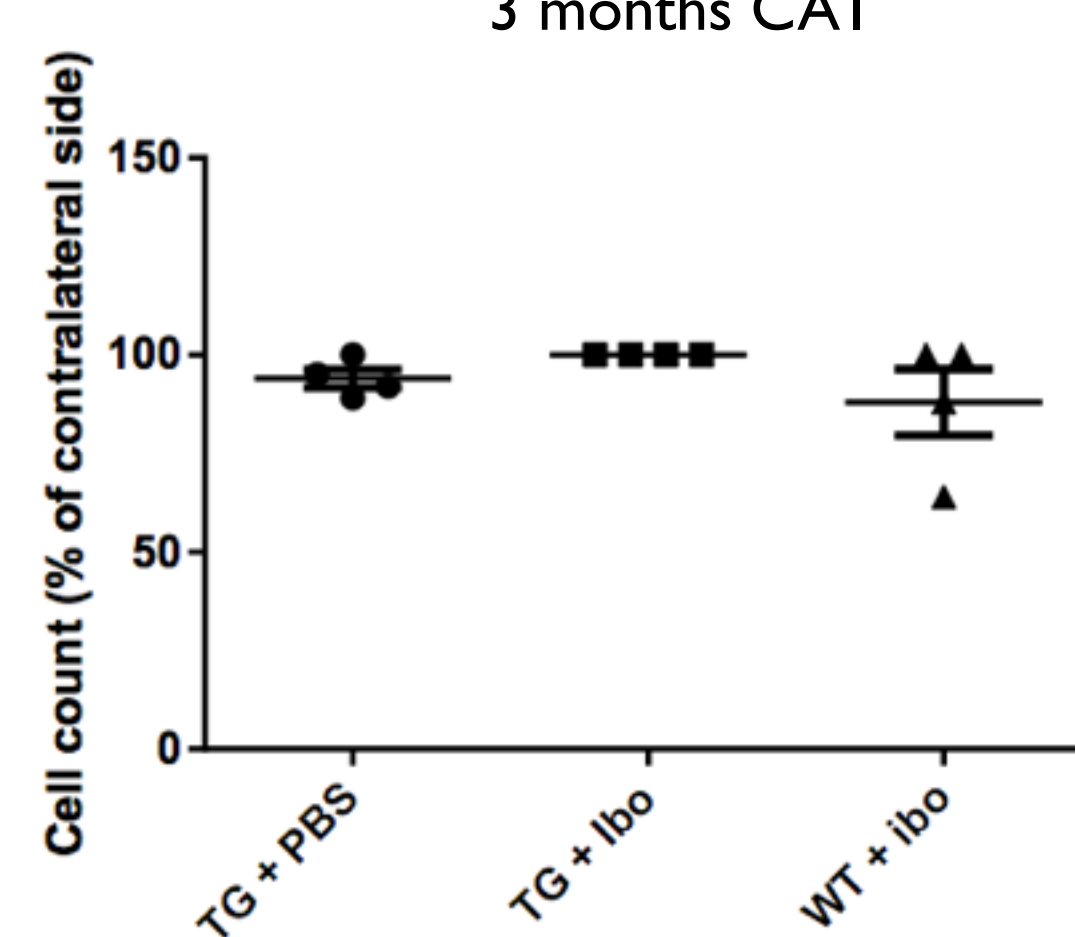

6 months CAI



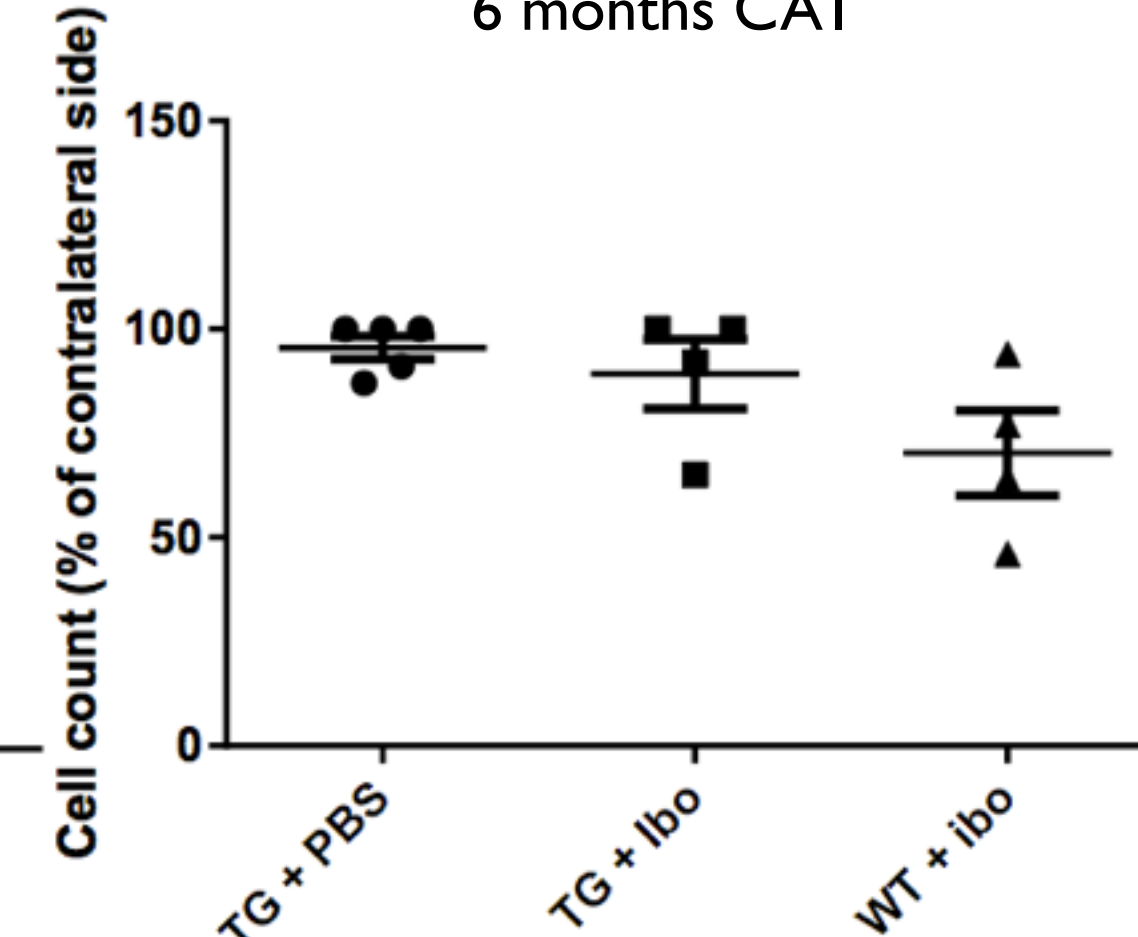

6 months RSG

