Case #122: LCIS and paired invasive lobular carcinoma of pleomorphic morphology.



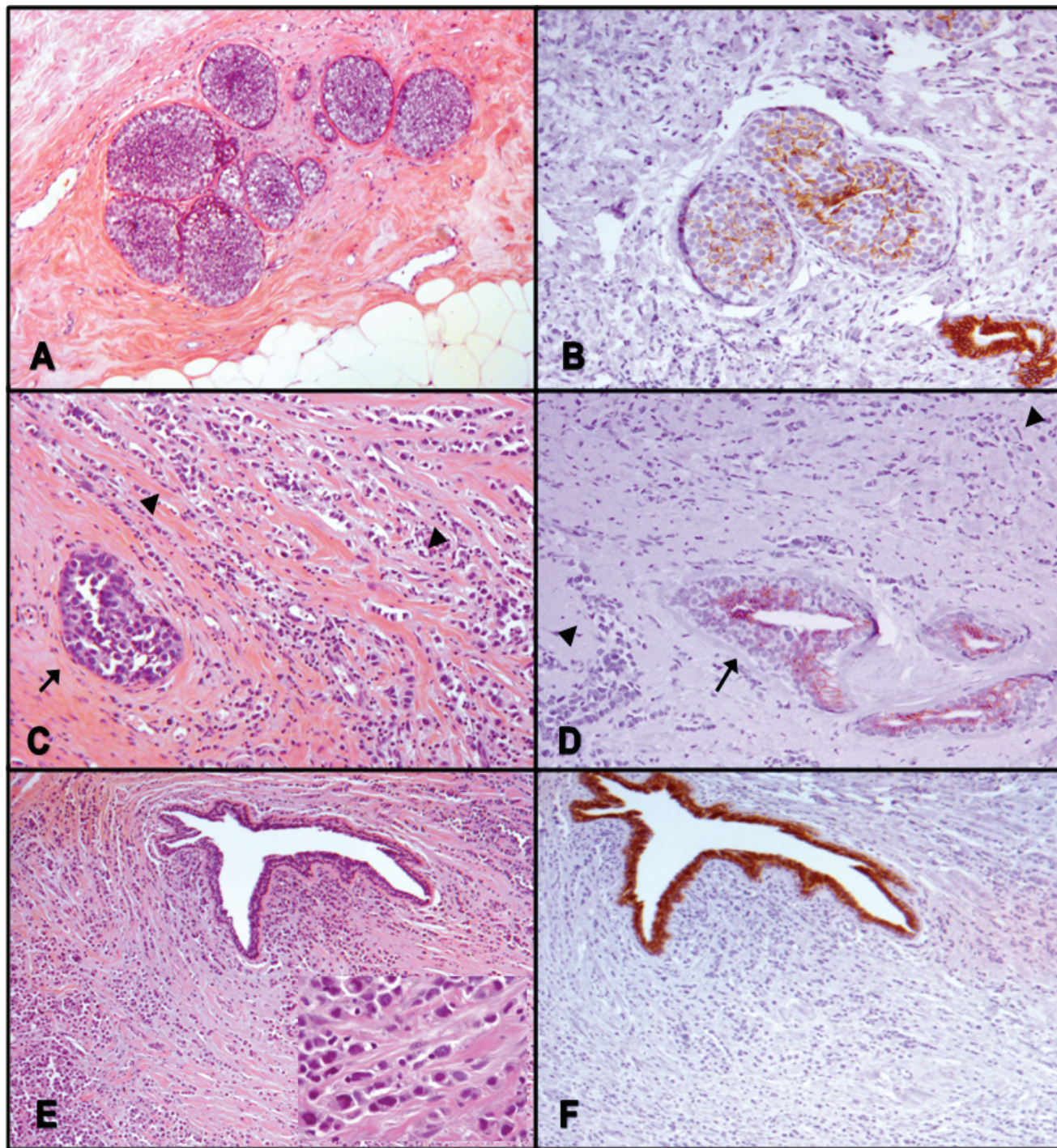

Case #93: LCIS and associated invasive lobular carcinoma with no immunoreactivity for E-Cadherin.

