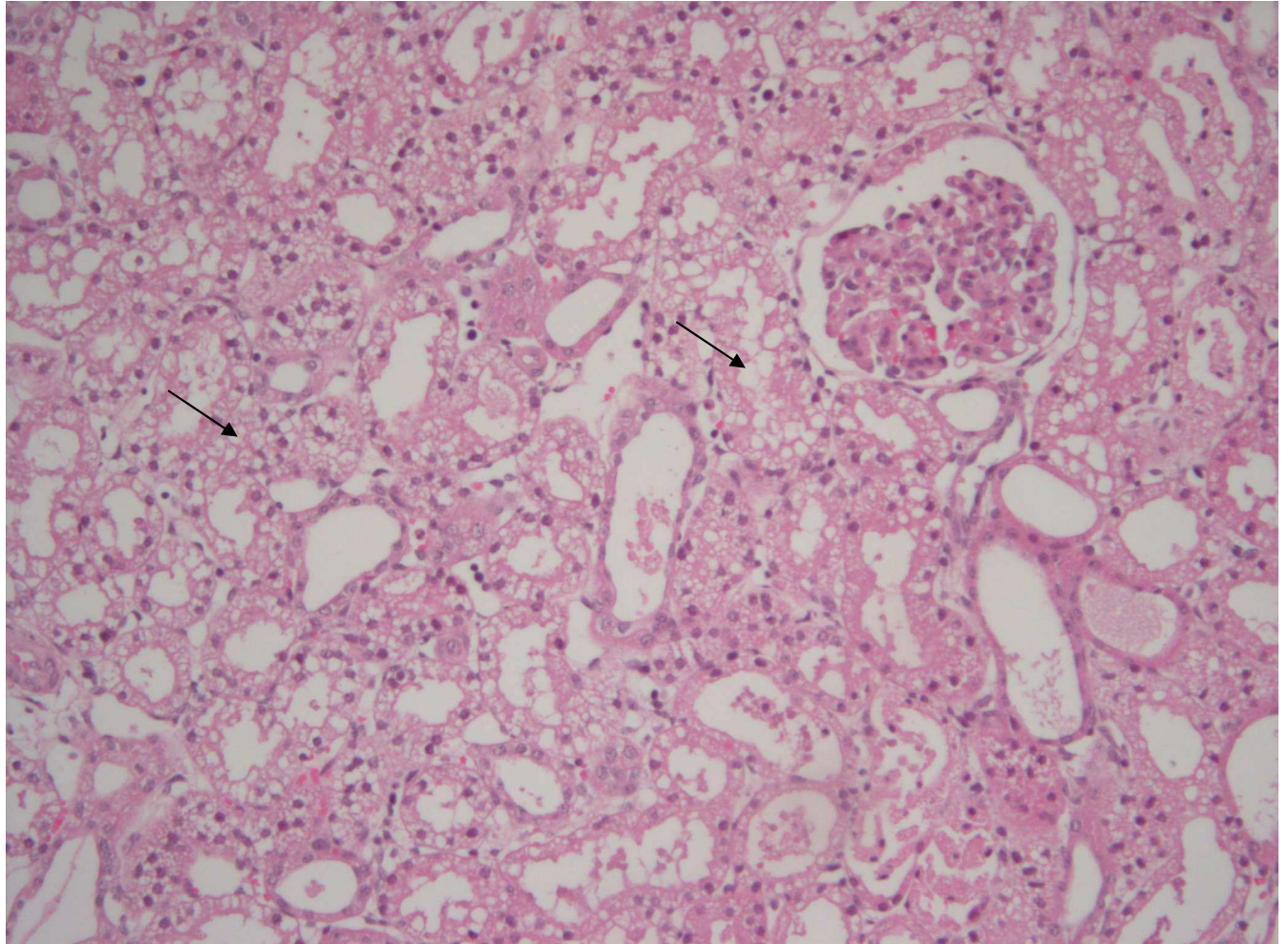




Picture 1: Histological analysis of an animal kidney treated with 10%HES200. The Sections (4 μ m) were cut and stained with hematoxylin and eosin. Osmotic-nephrosis like lesions are widespread and marked with an arrow. Original magnification: $\times 200$.