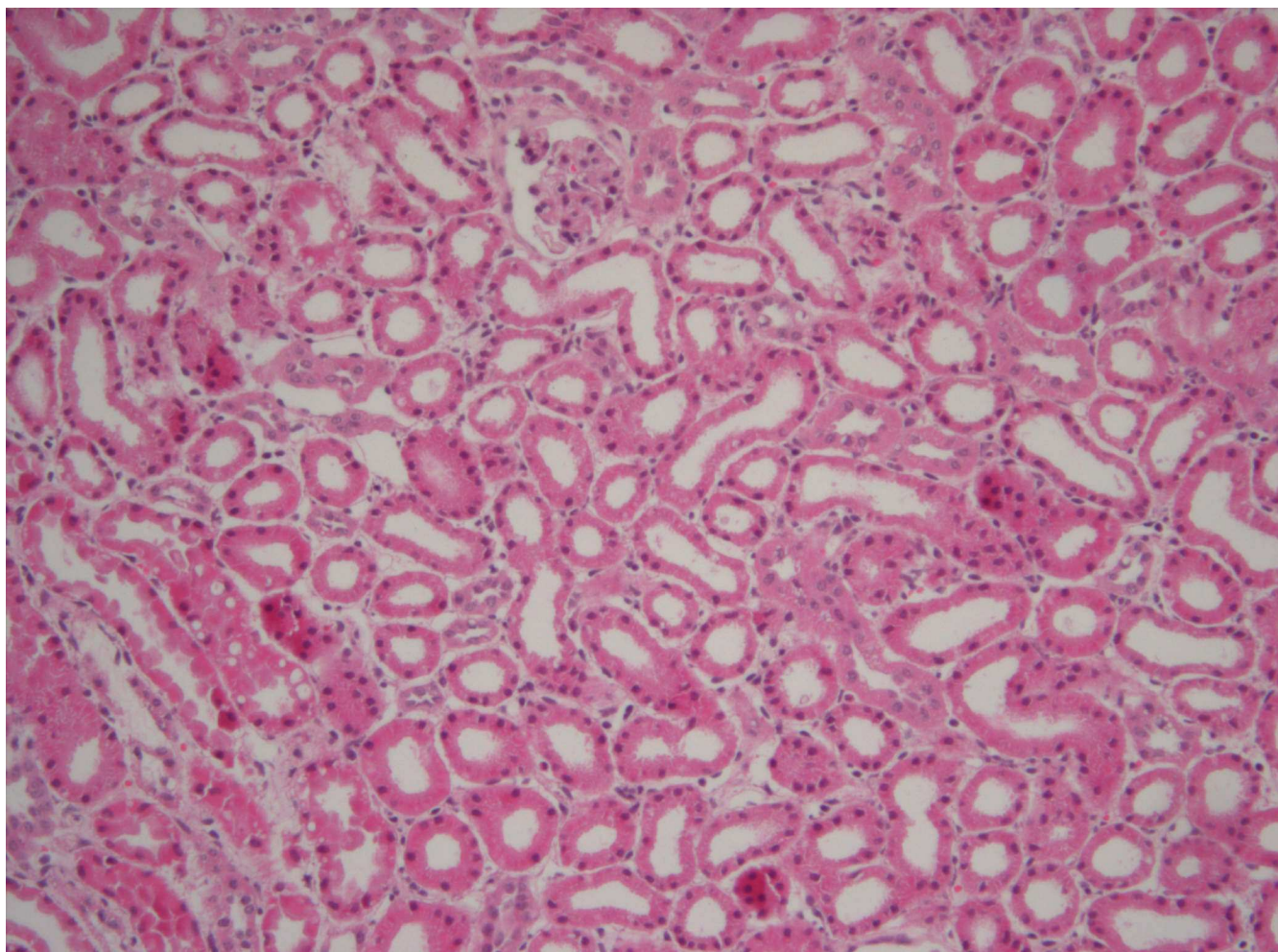




Picture 1: Histological analysis of an animal kidney SHAM treated. The Sections (4 μm) were cut and stained with hematoxylin and eosin. Osmotic-nephrosis like lesions are very rare in this picture. Original magnification: $\times 200$.