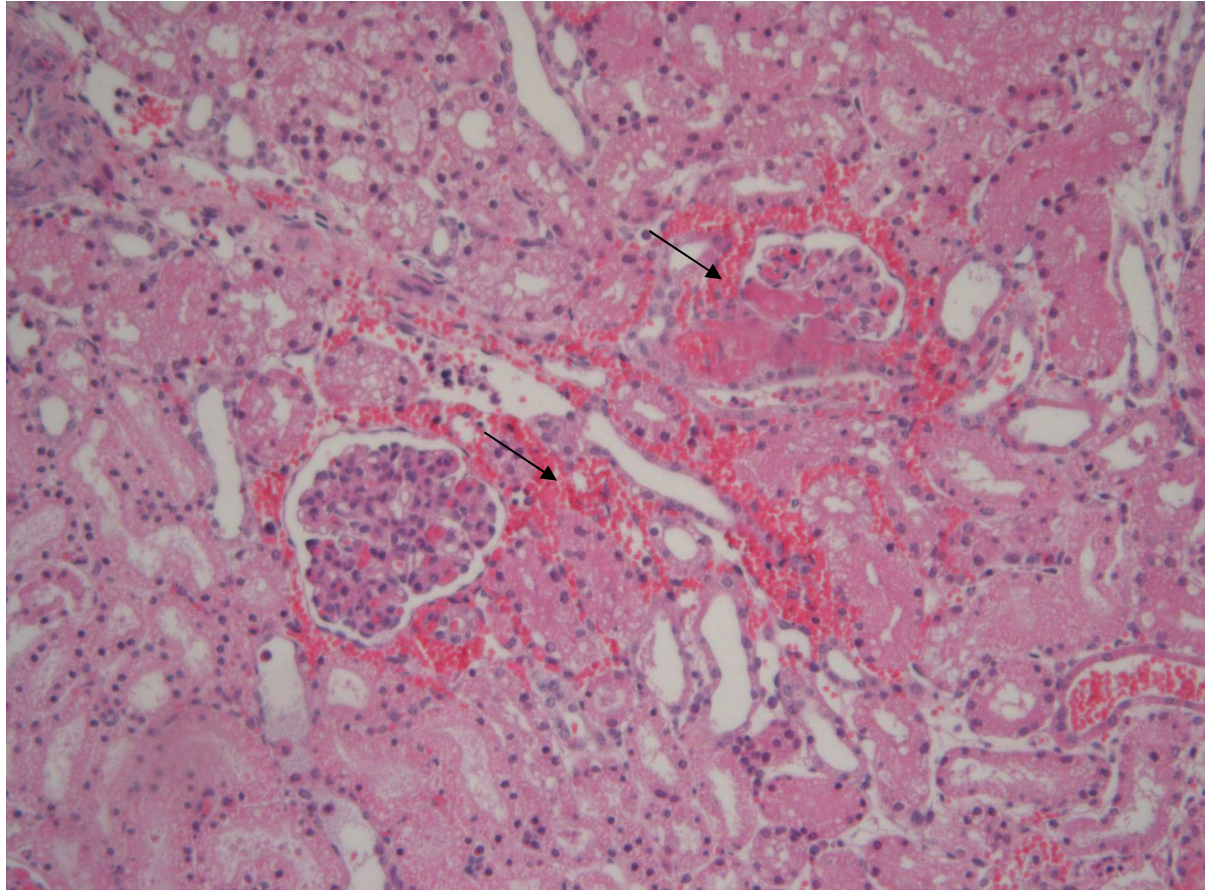




Picture 1: Histological analysis of an animal kidney treated with 10% HES200. The Sections (4 μ m) were cut and stained with hematoxylin and eosin. Interstitial bleeding are marked with an arrow. Original magnification: $\times 200$.