Acute phase exams:



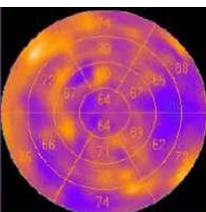

initial abnormal ^{18}F -FDG PET

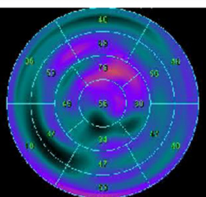

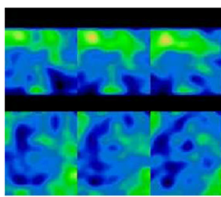

initial abnormal ^{123}I -mIBG SPECT

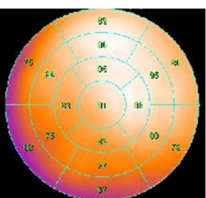

initial normal perfusion scintigraphy

Follow-up:



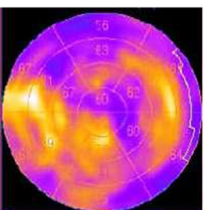

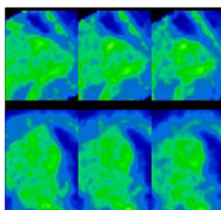

1-month abnormal ^{18}F -FDG PET



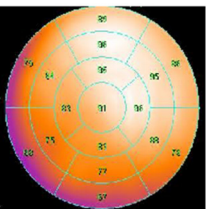

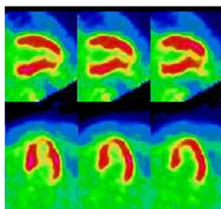

2-months normal ^{18}F -FDG PET



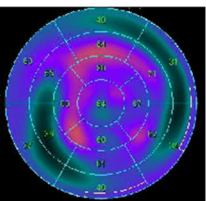

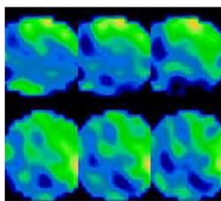

6-months abnormal ^{123}I -mIBG SPECT