Supplementary Fig. 2



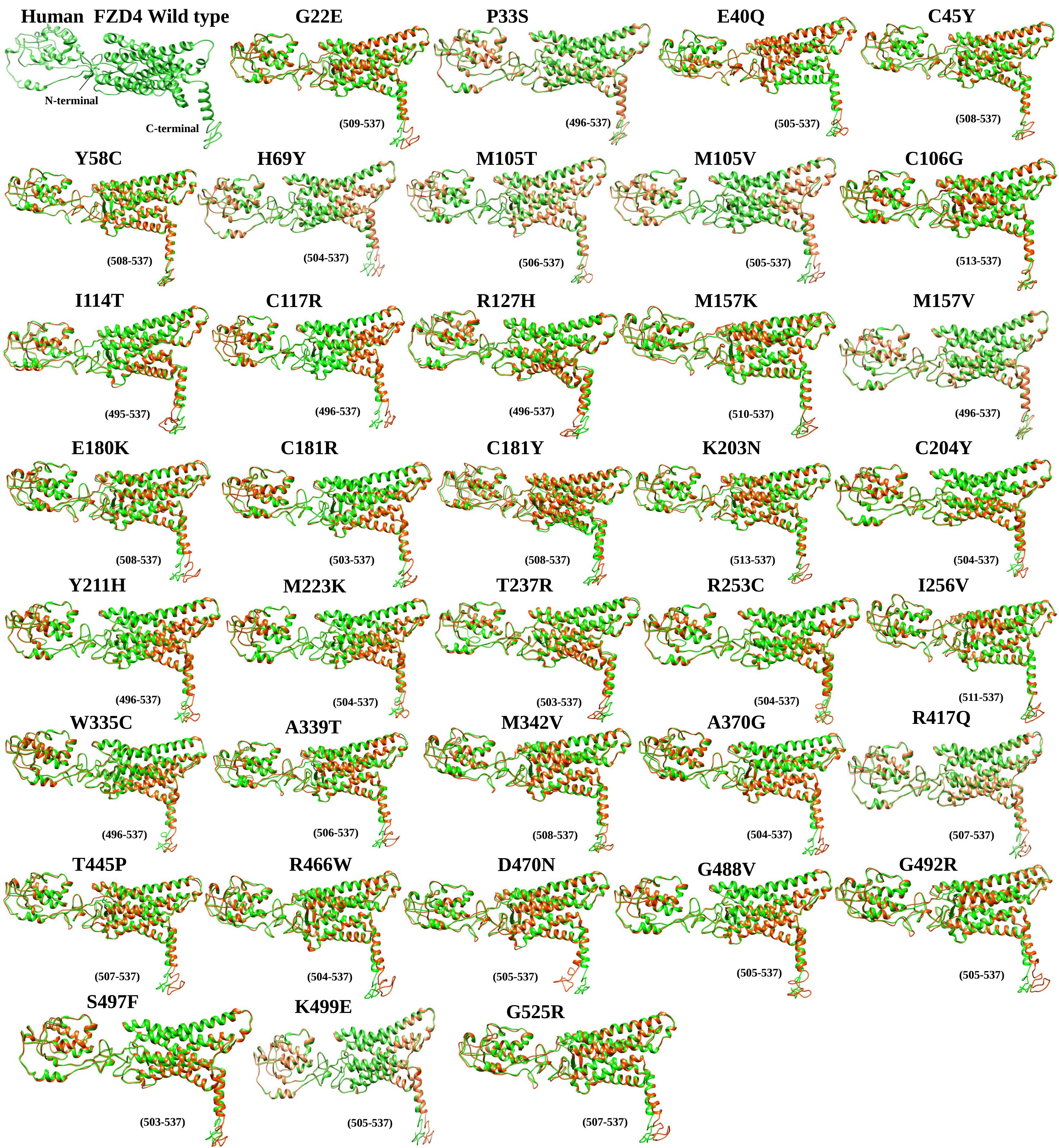

Supplementary Fig. 2 Structural comparison of wild type and Familial Exudative Vitreoretinopathy mutated FZD4. This figure shows the superposition of each mutant structure (coral peach) over wild type human FZD4 (green). The numbers in the parenthesis depict the major deviated structural region in the mutated structures.