Figure S2 B-ultrasonic rectal examination of camels



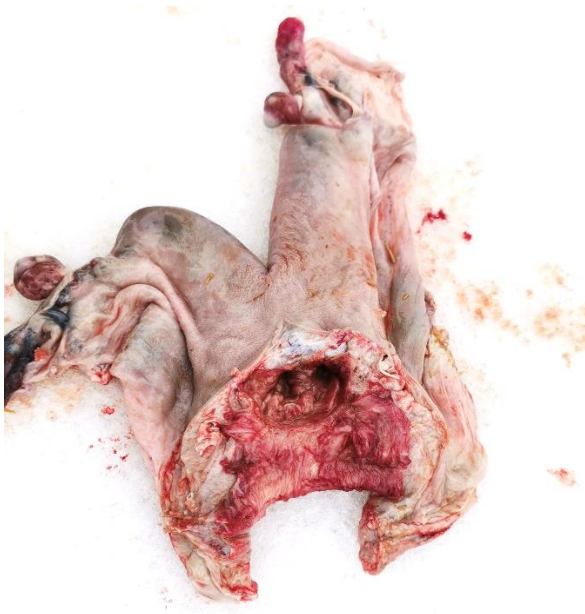

Dorsal view of the male reproductive tract



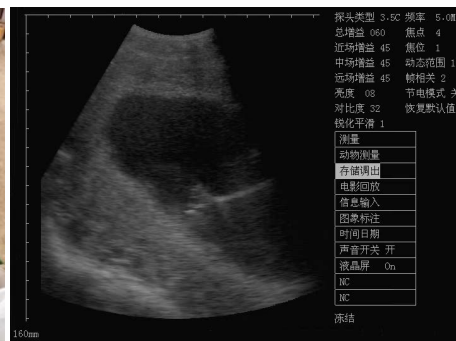

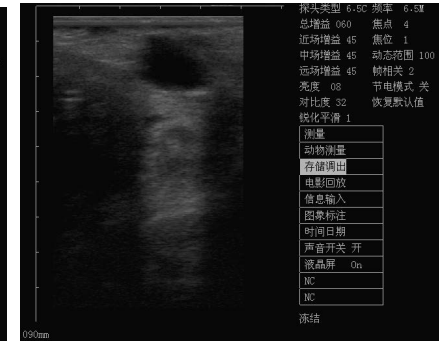

Examiner moved the ultrasound transducer to the tip of the uterine horn and ovary

<https://baijiahao.baidu.com/s?id=1682562489186103966&wfr=spider&for=pc>

<https://new.qq.com/rain/a/20201106A0GORZ00>

