

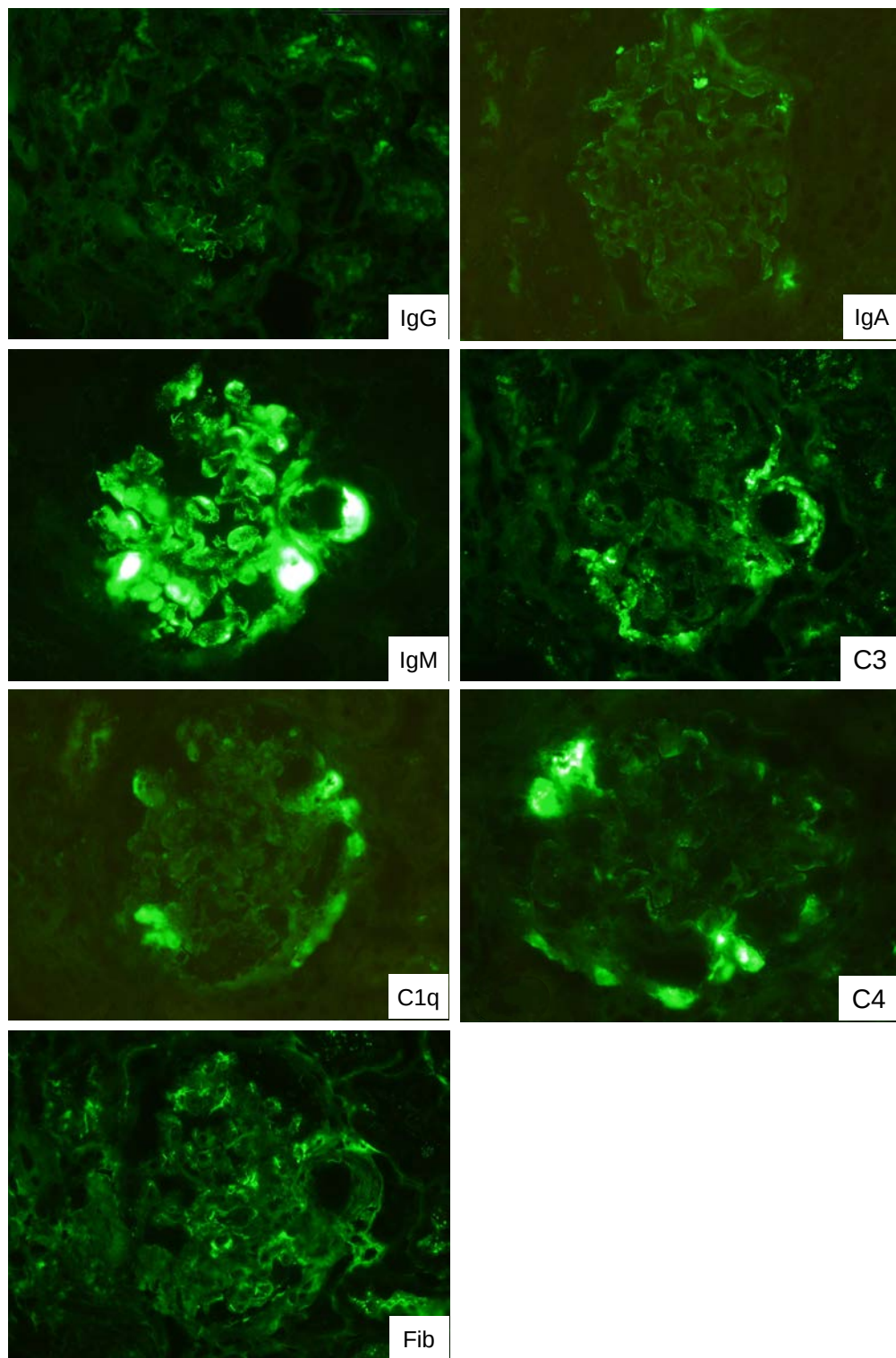


Figure S7. Immunofluorescence images of the third renal biopsy at age 8

Dense and diffuse IgM deposition observed predominantly along the glomerular capillary. Complement proteins (C3, C1q, and C4) co-deposited with IgM in the tufts, suggesting non-specific entrapping of macromolecules due to a gradual loss of glomerular structural integrity.